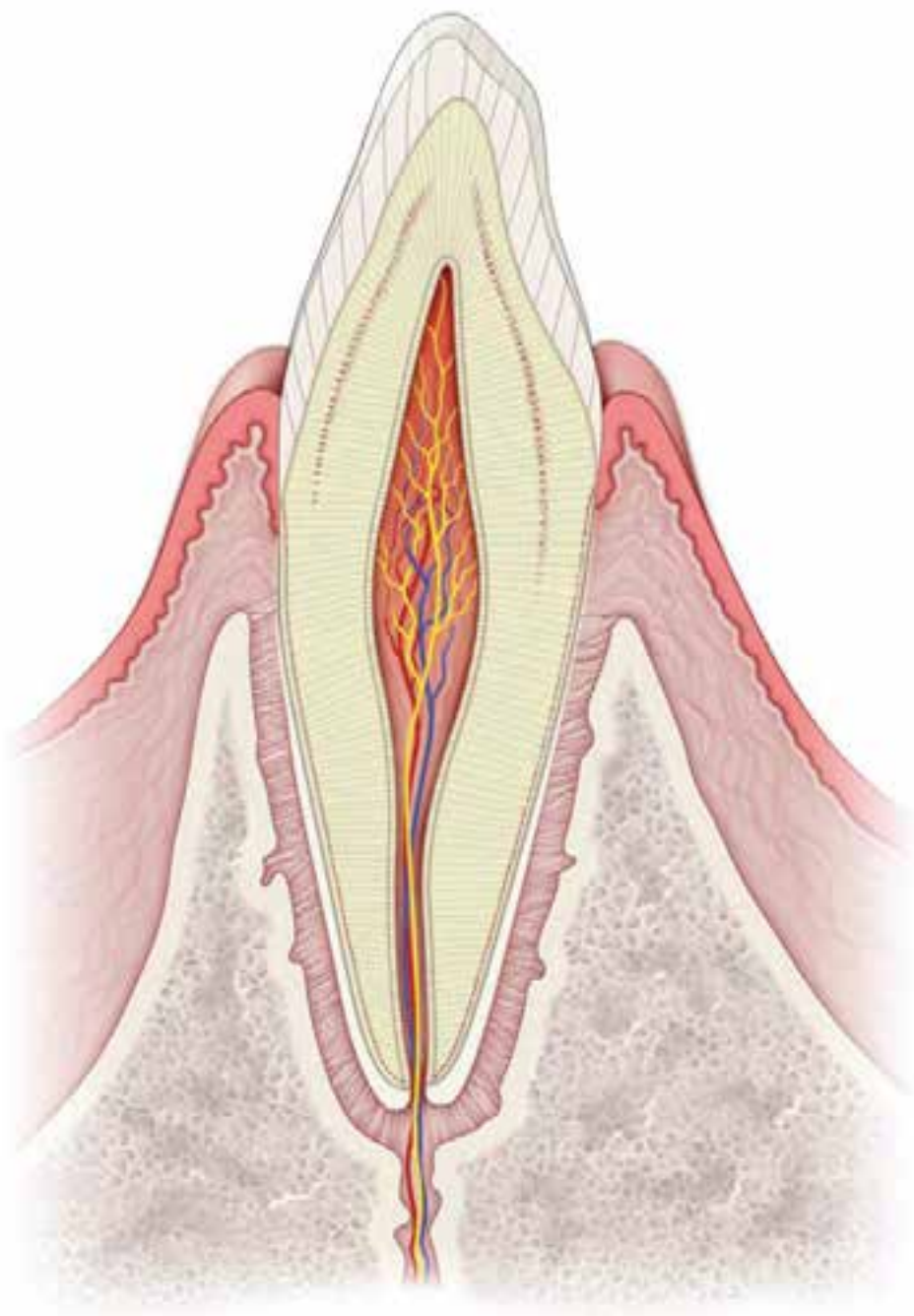
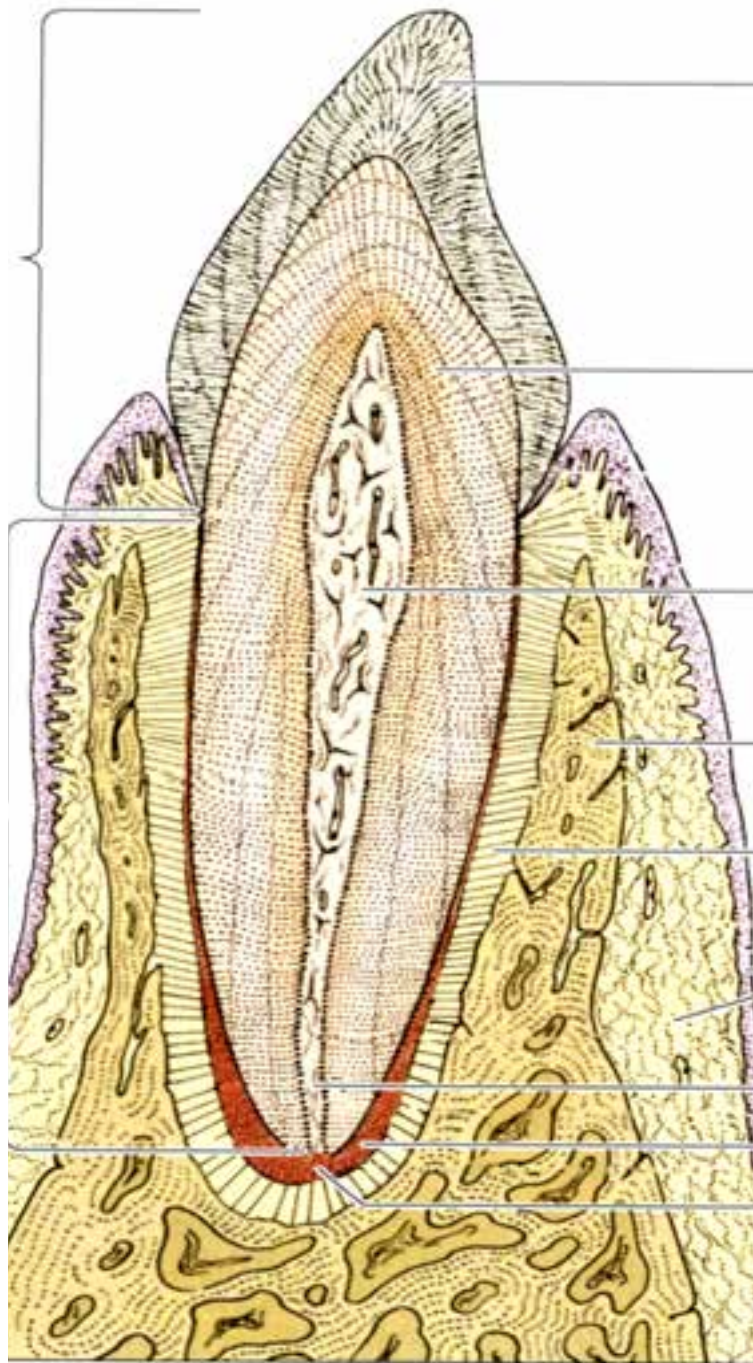
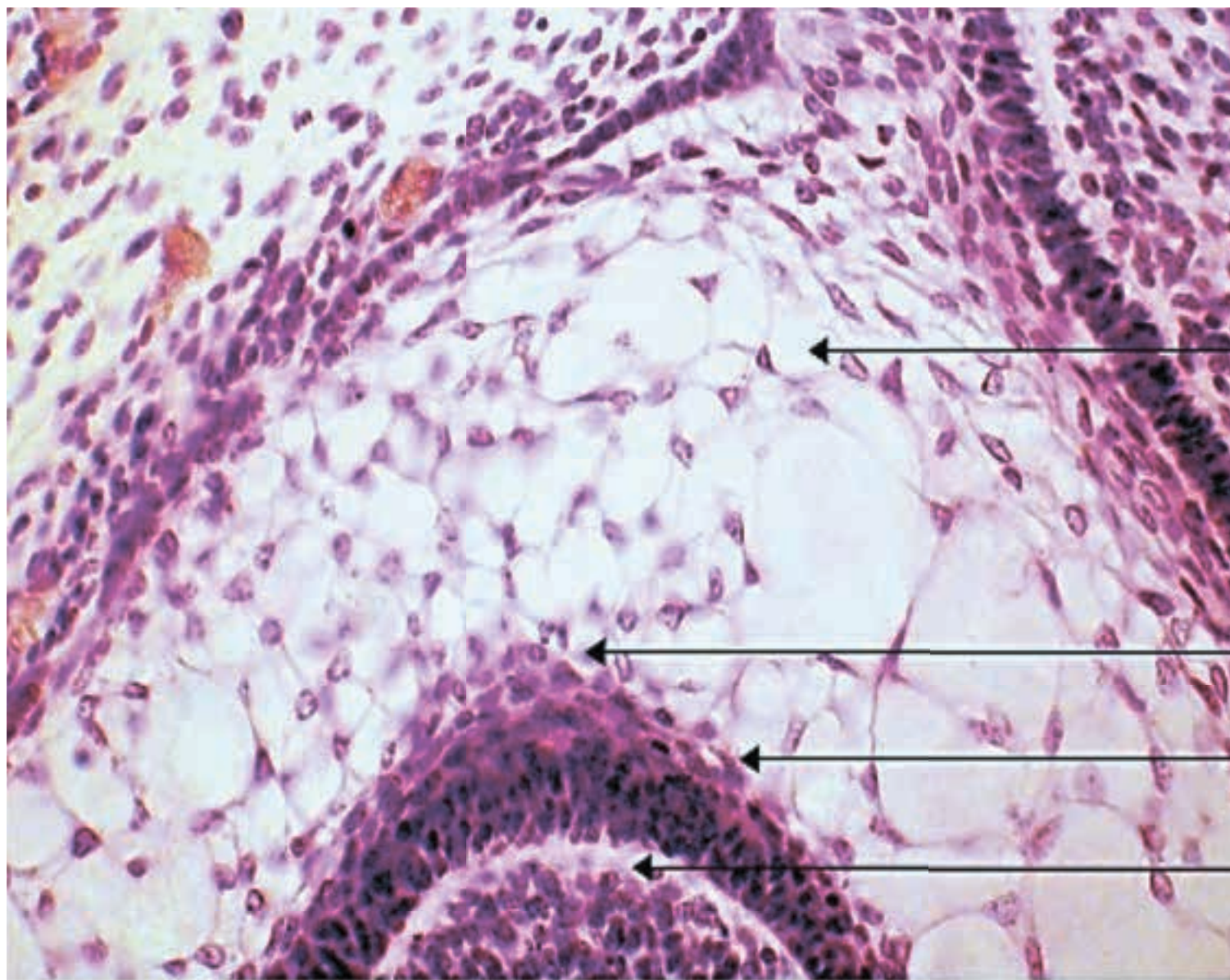


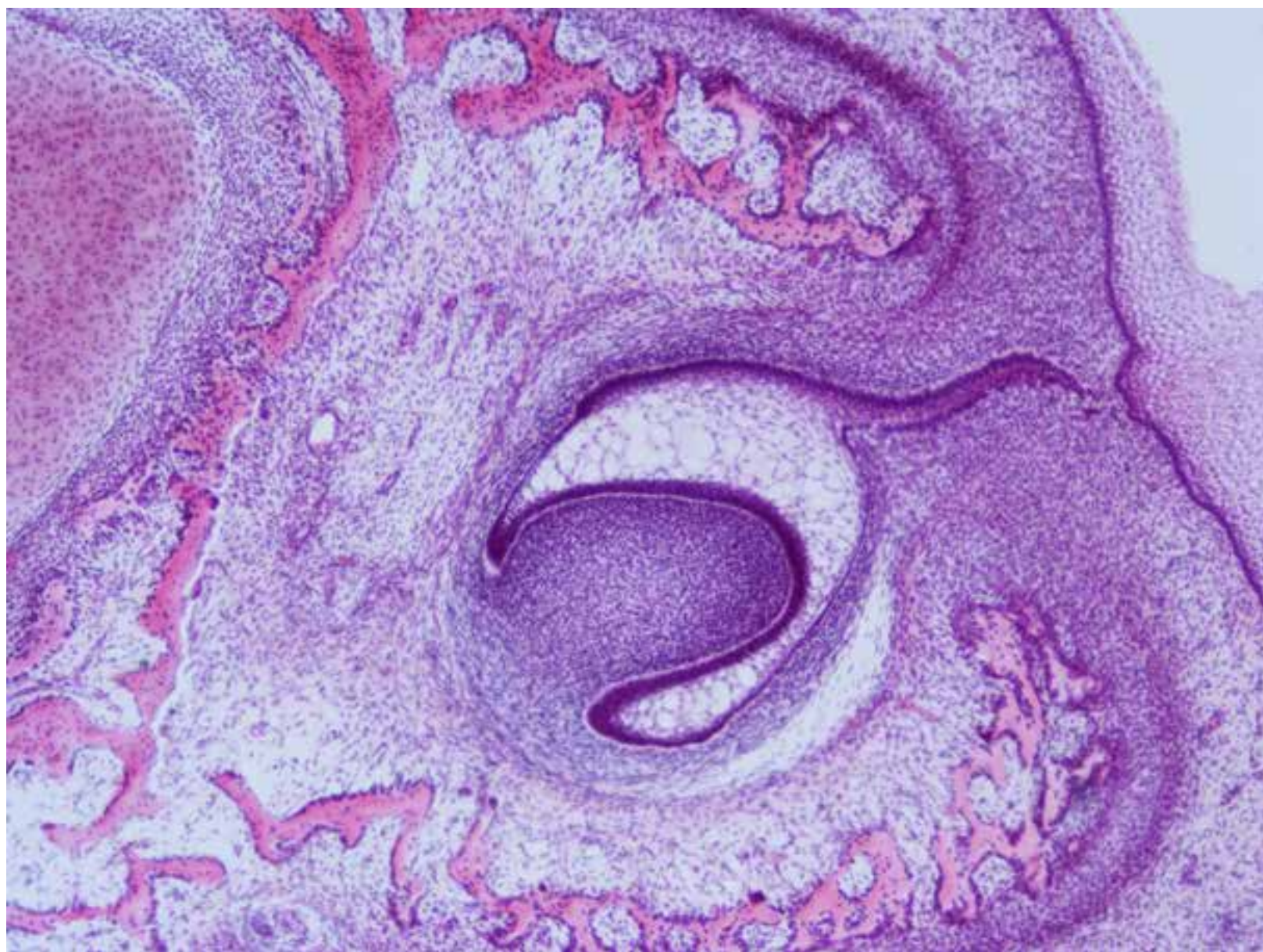


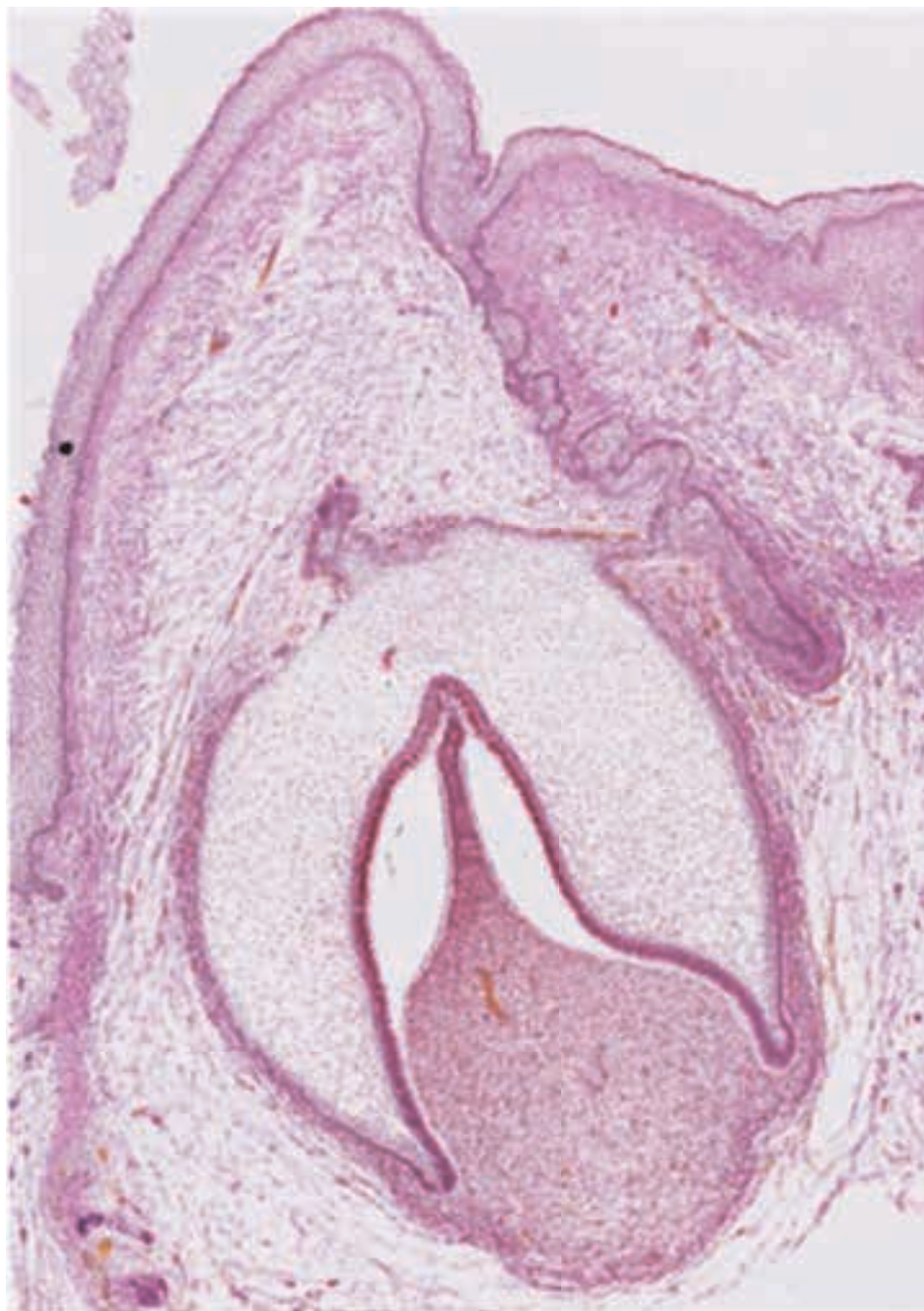




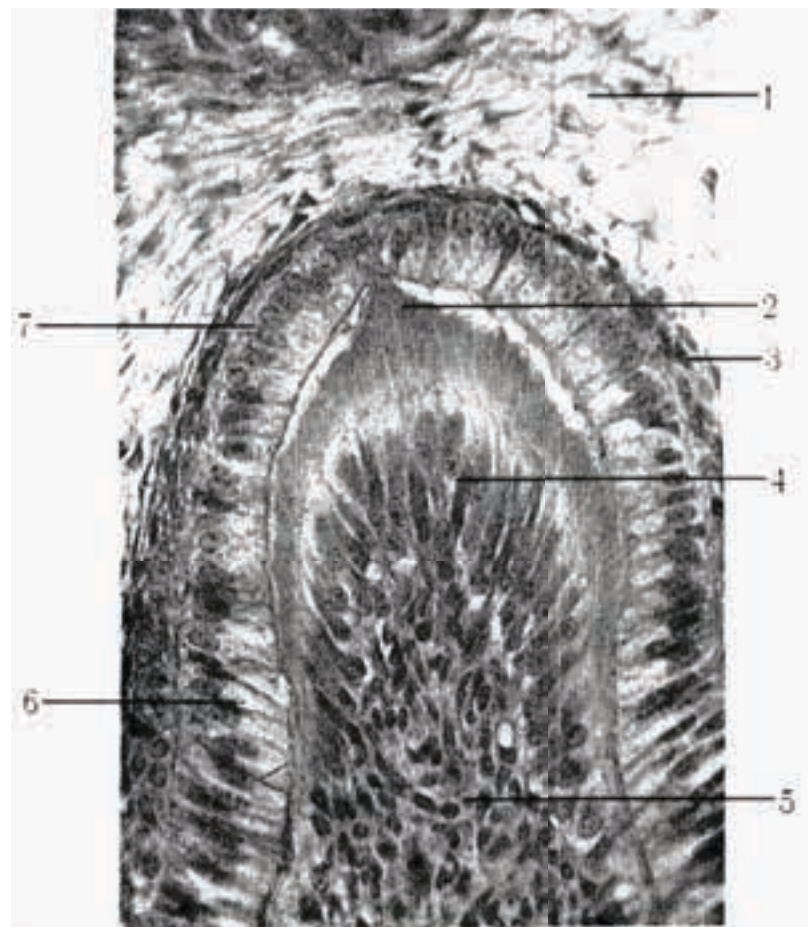
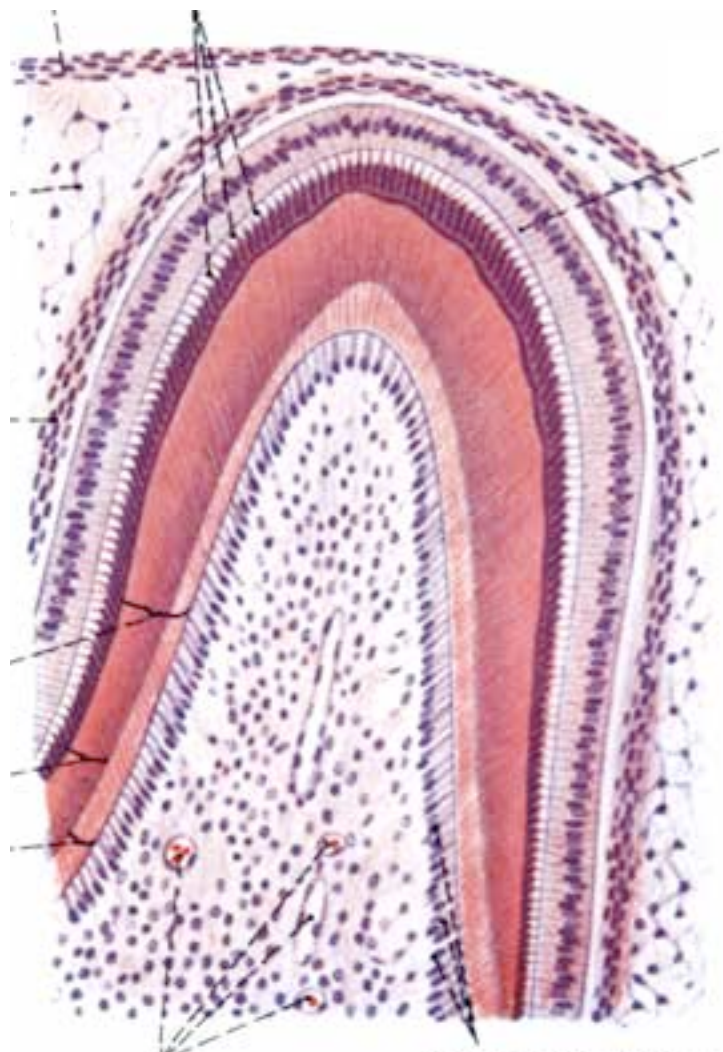


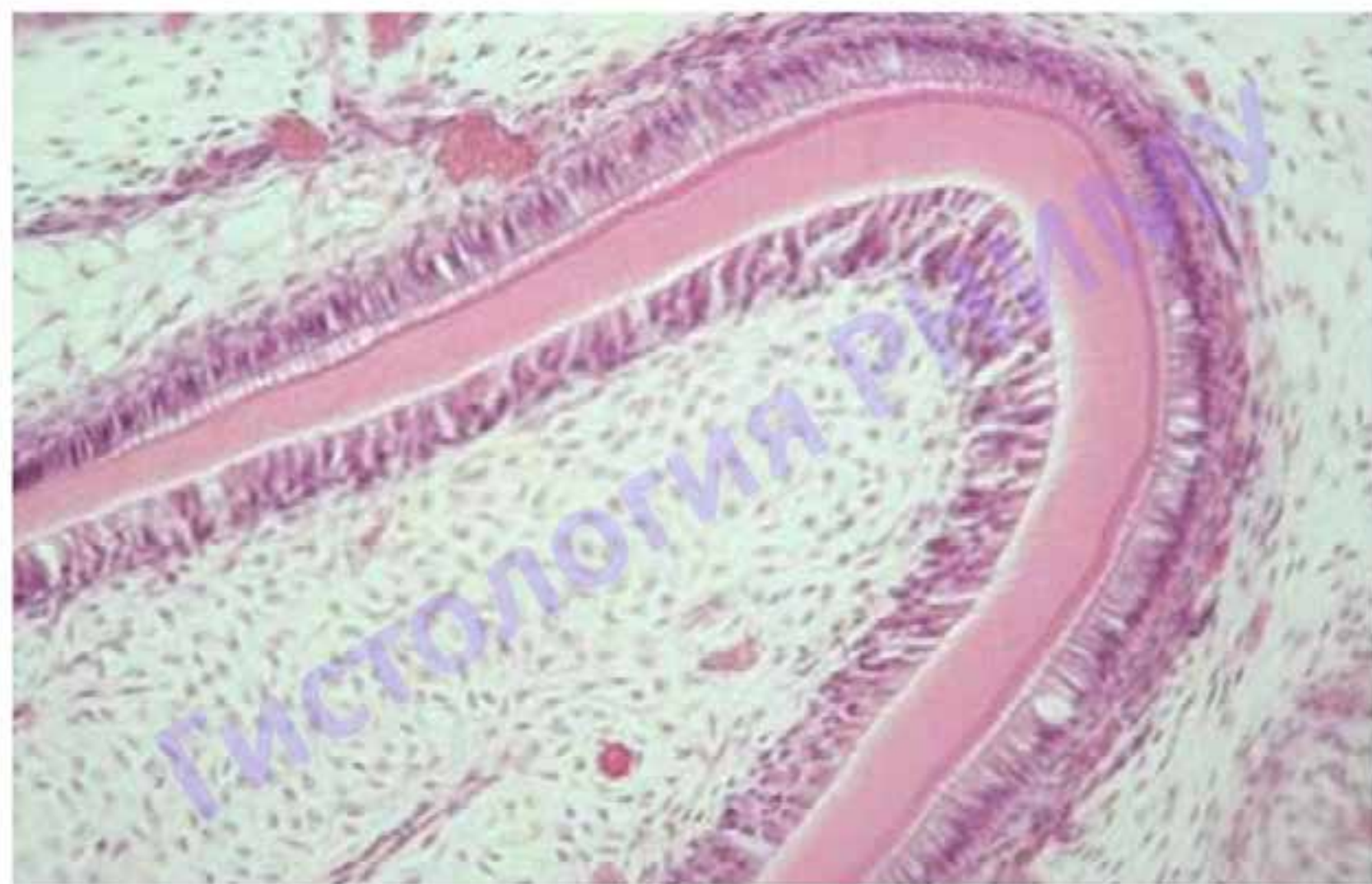




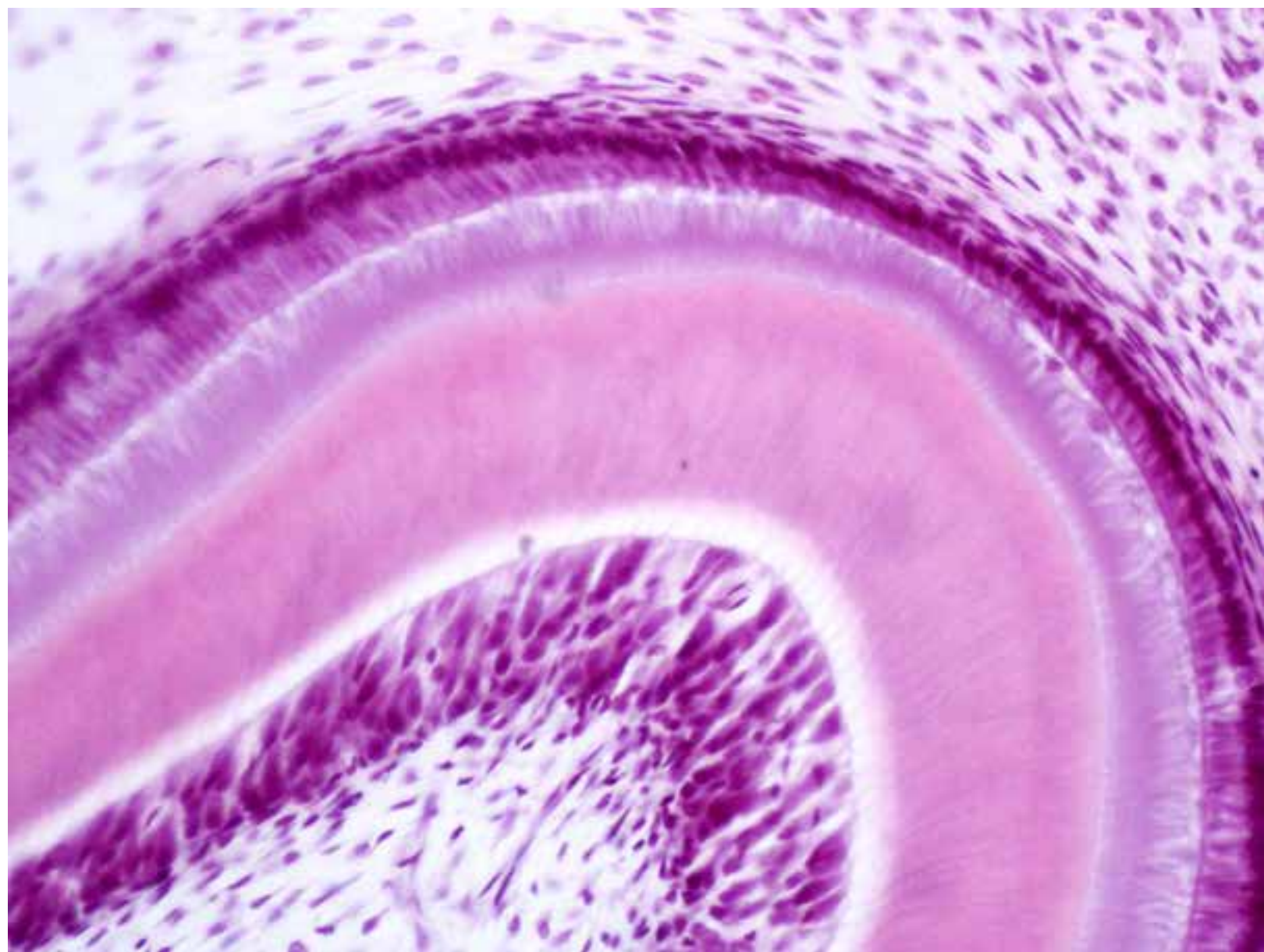


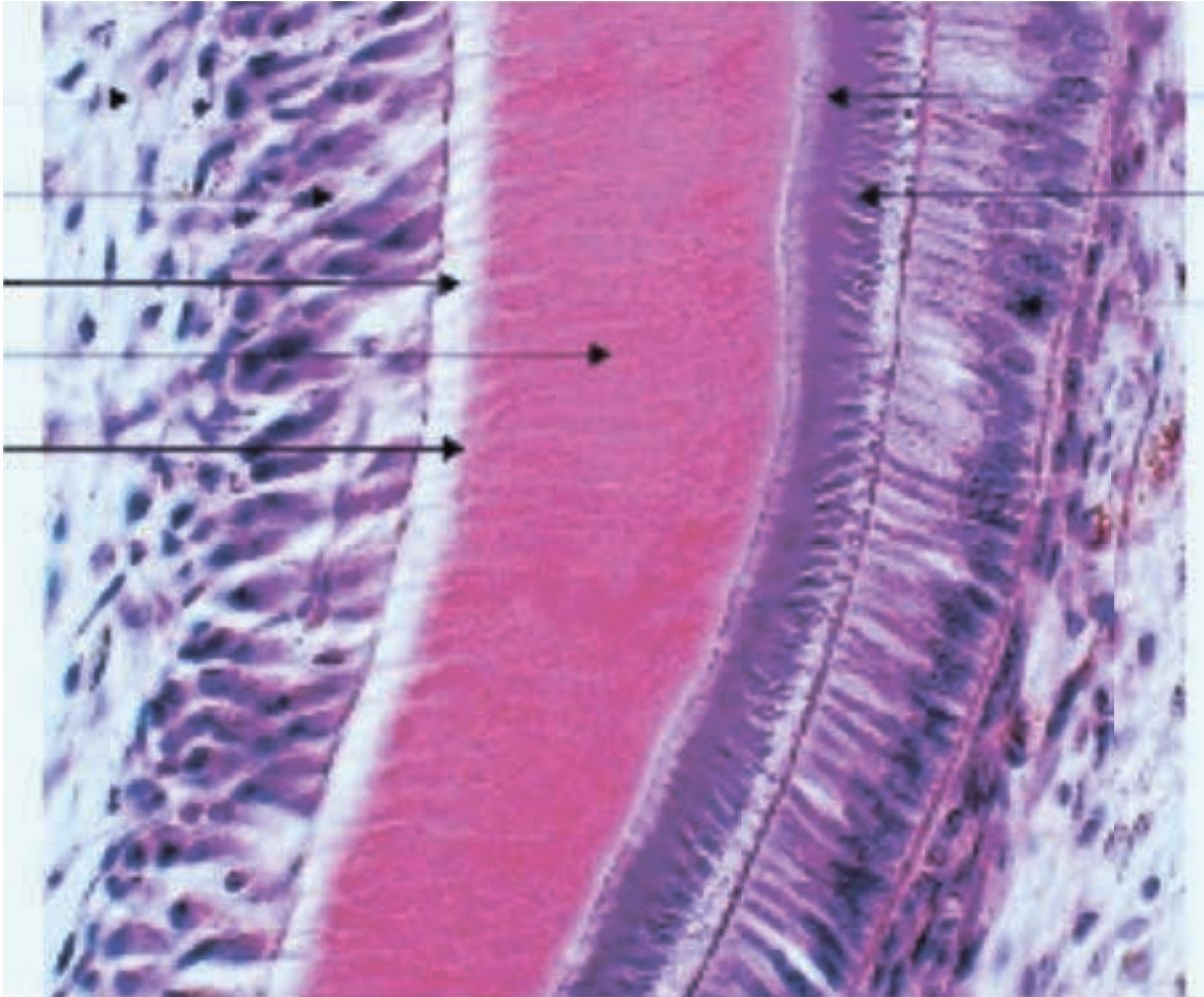


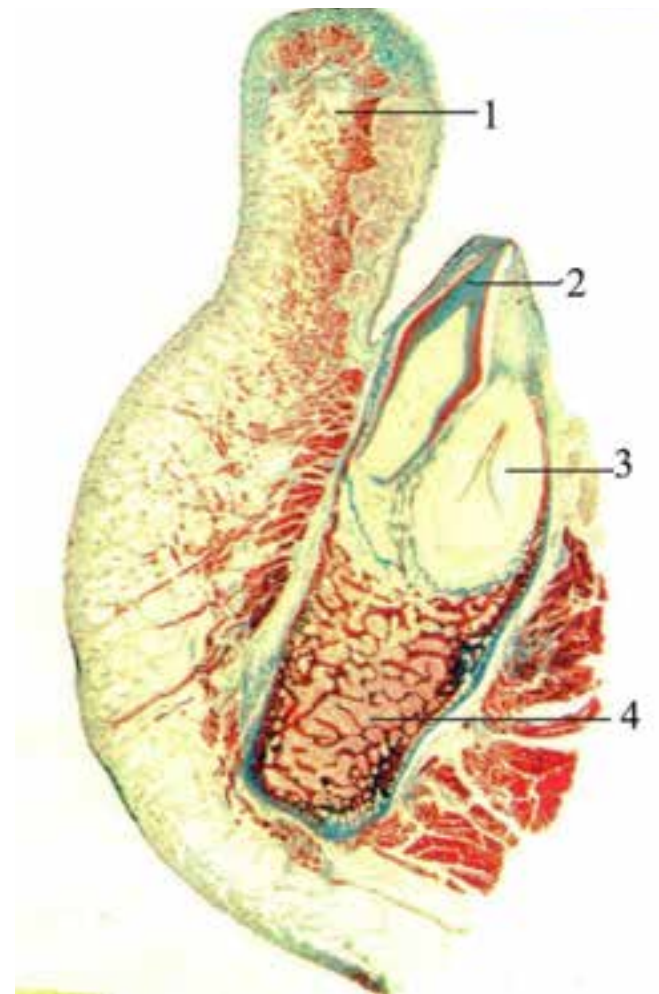




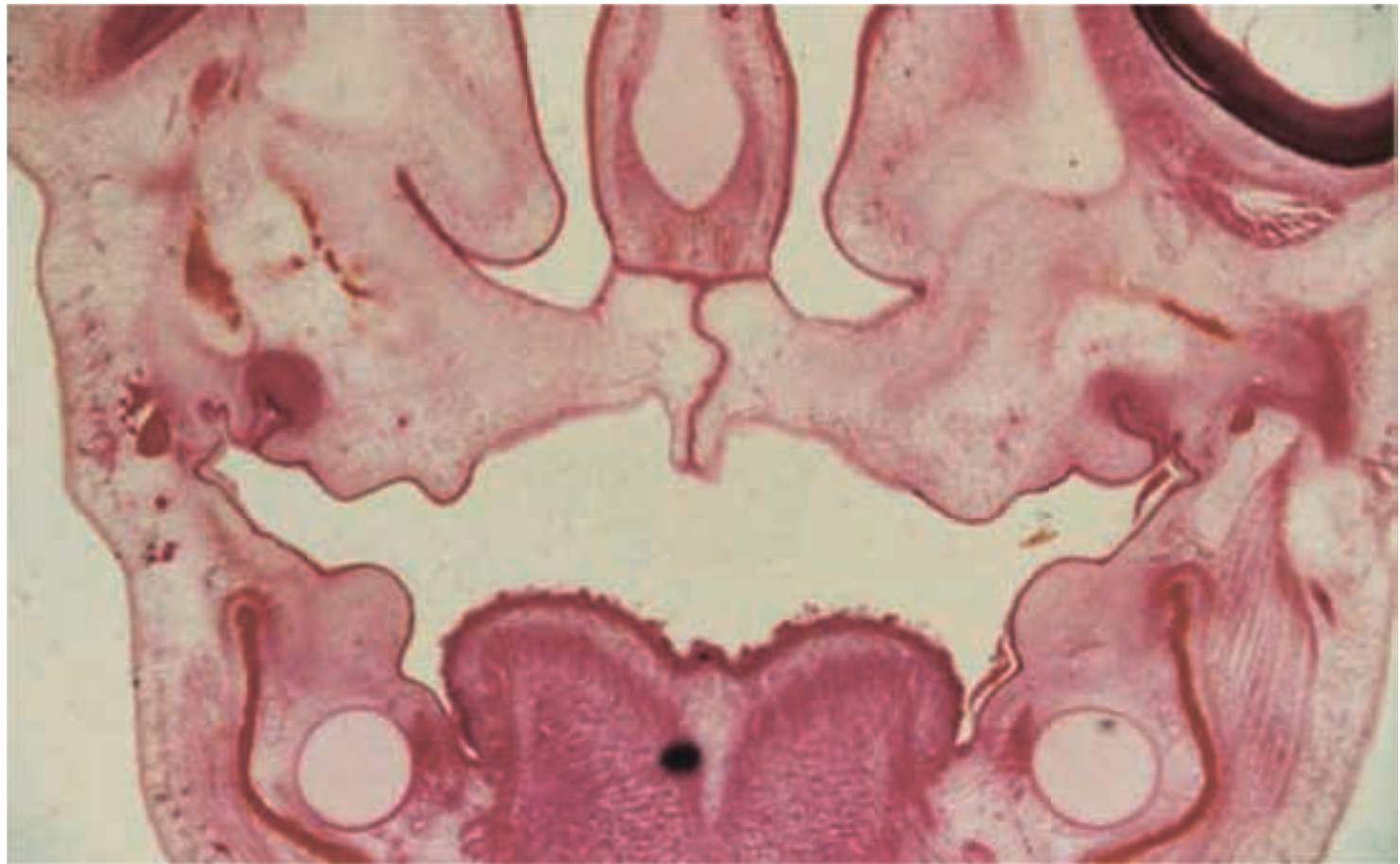


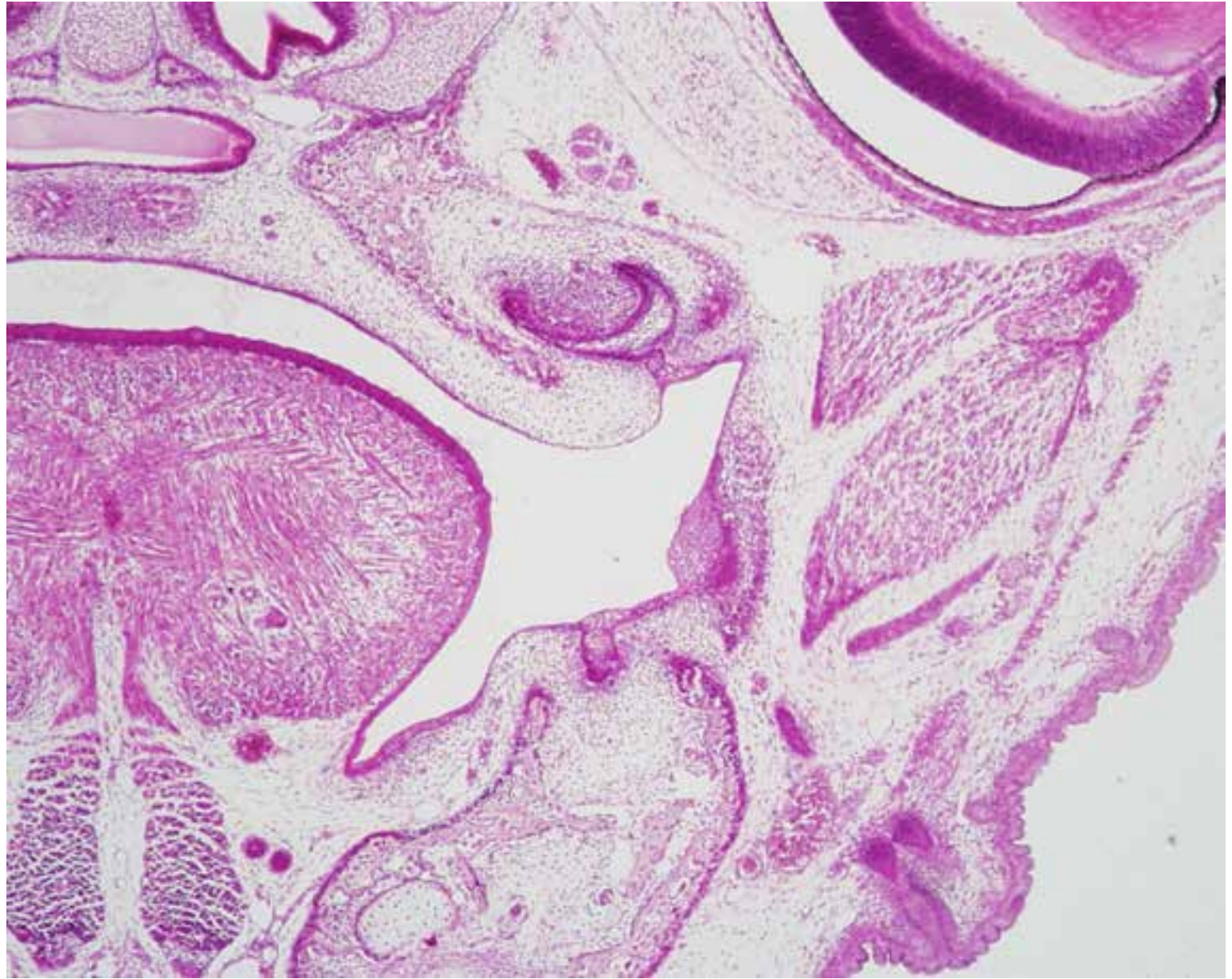


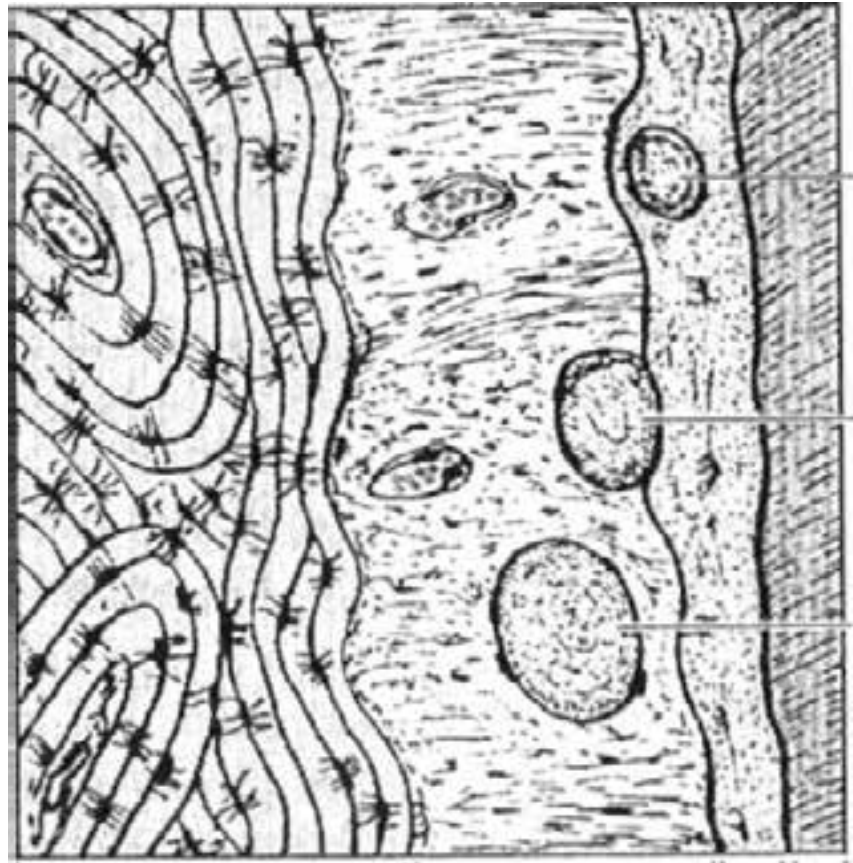
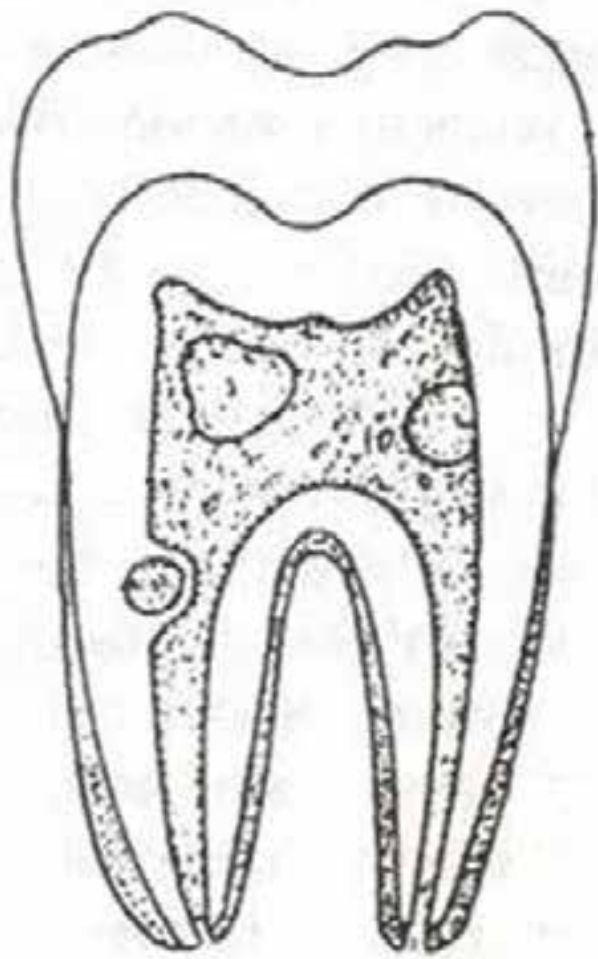


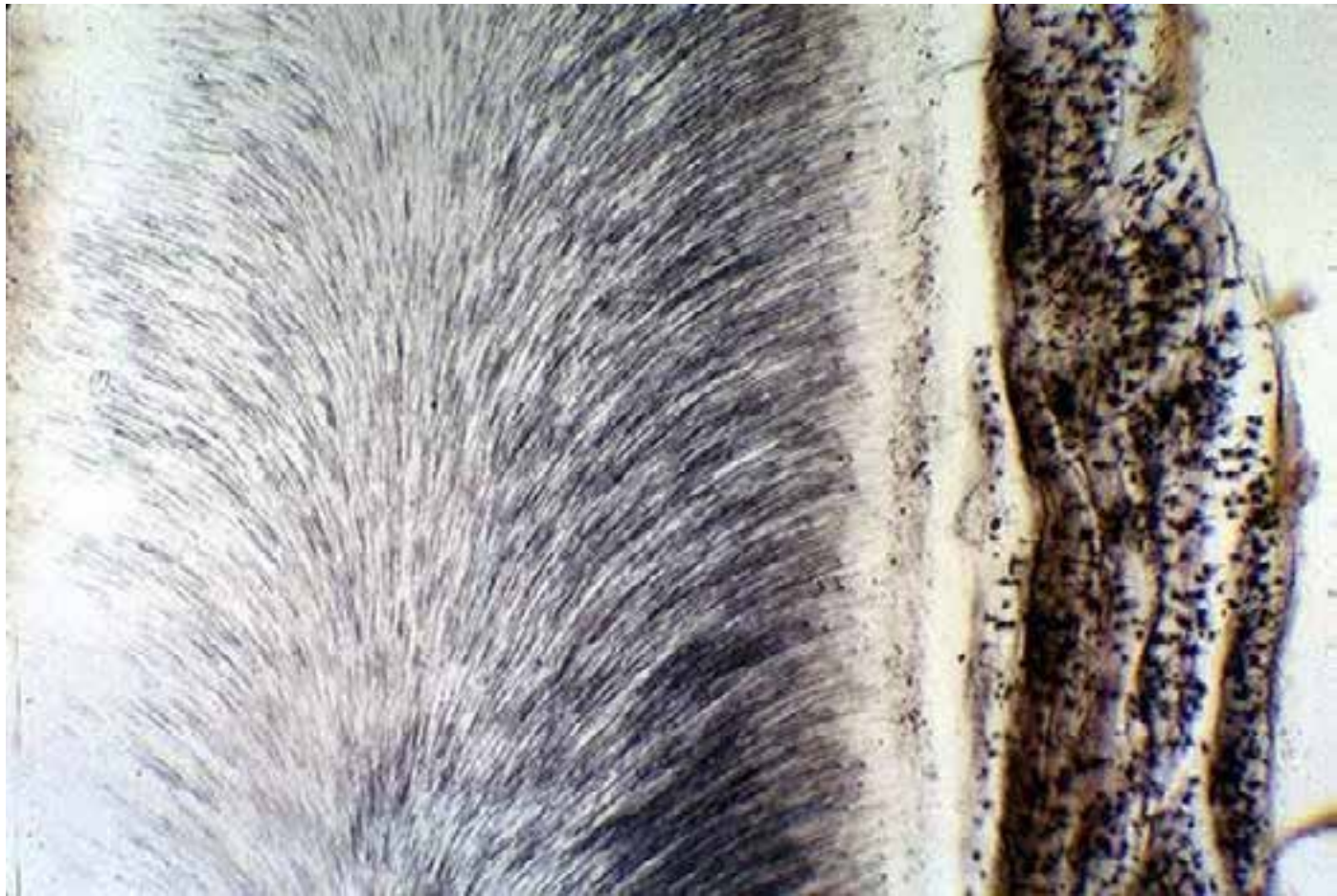


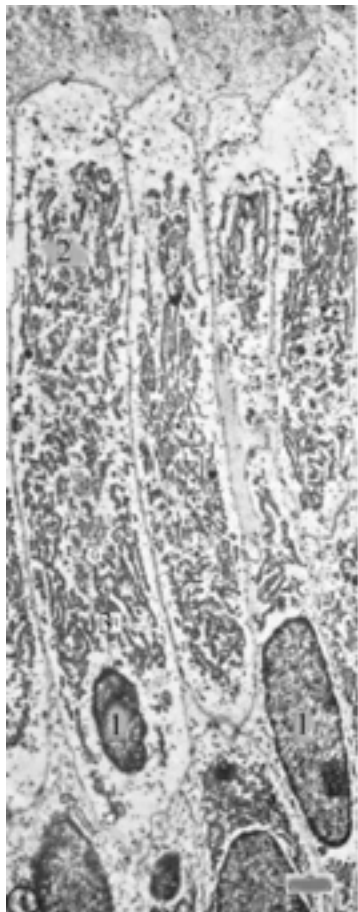
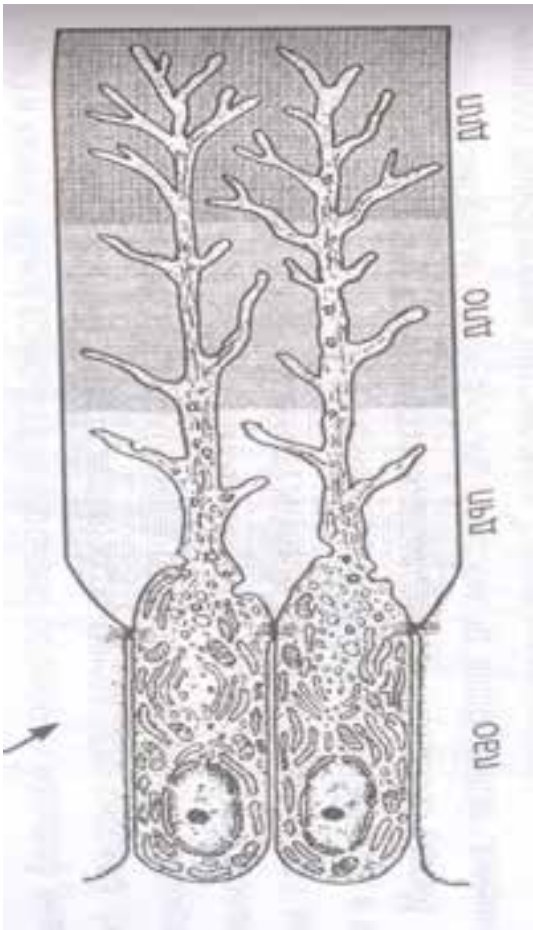


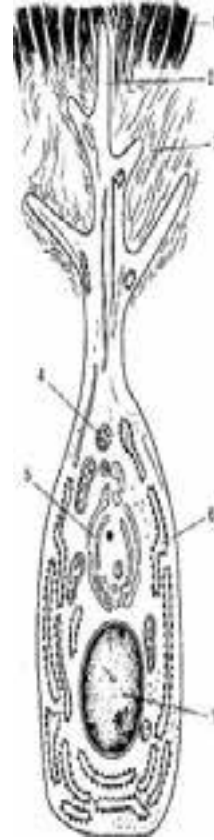
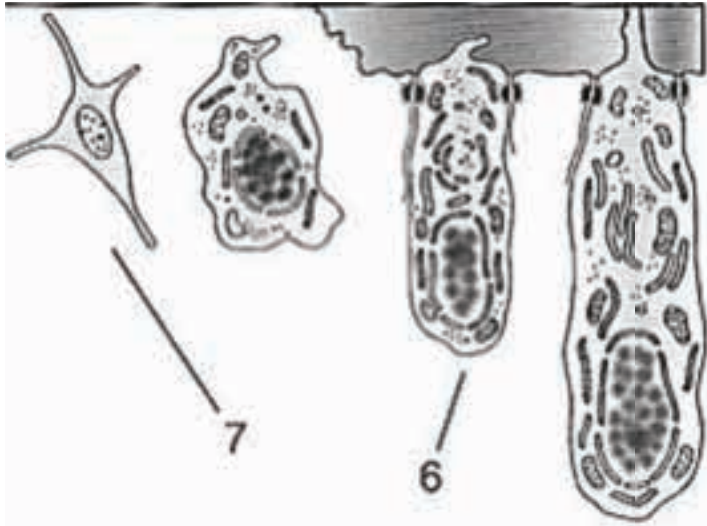


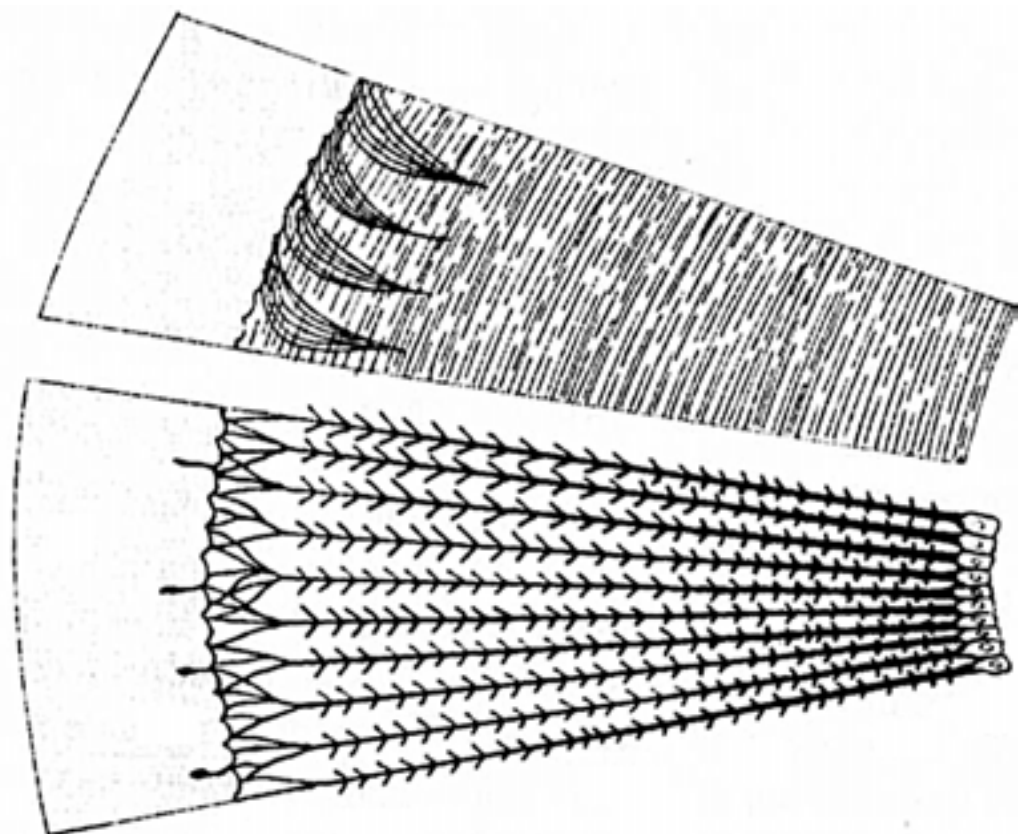


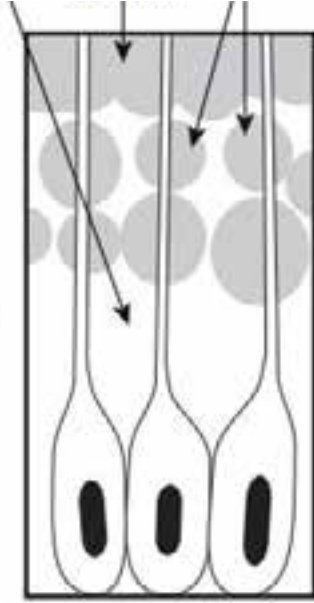


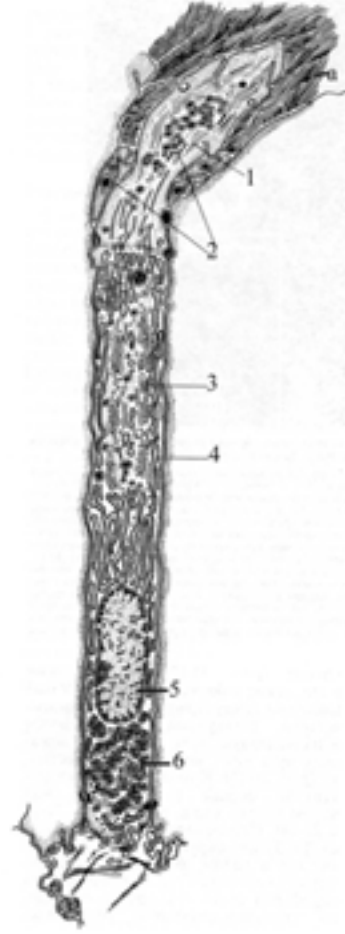
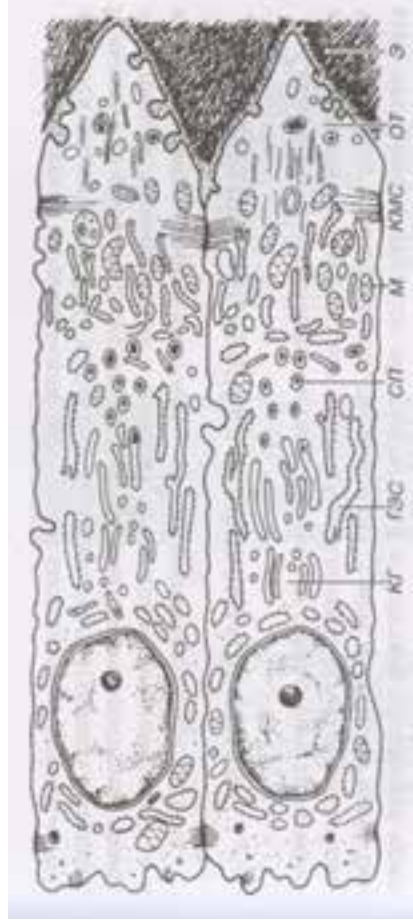


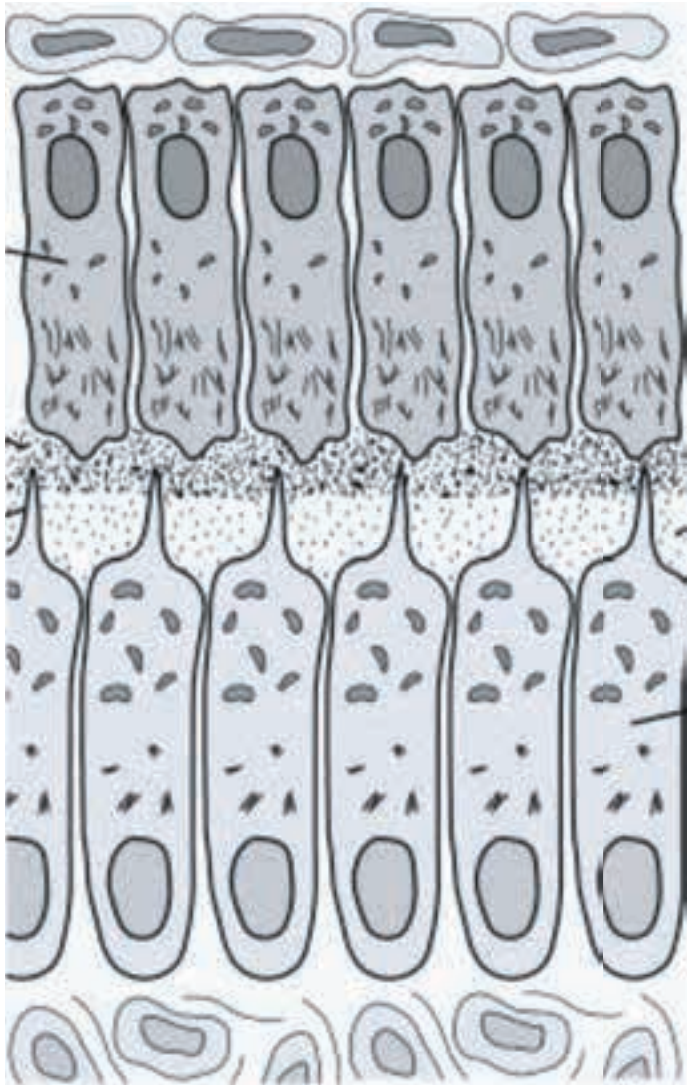


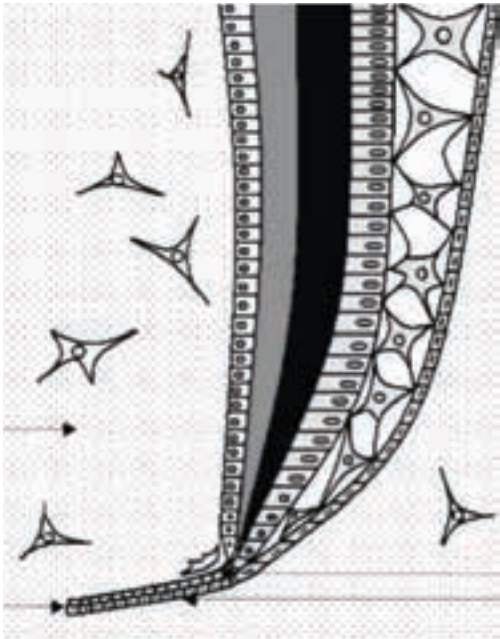


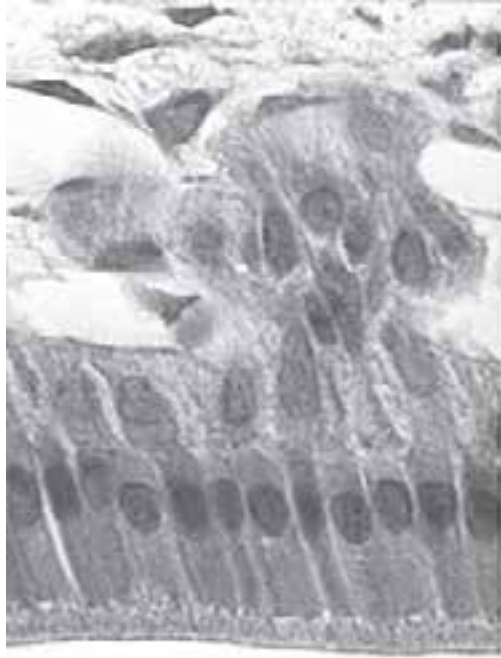


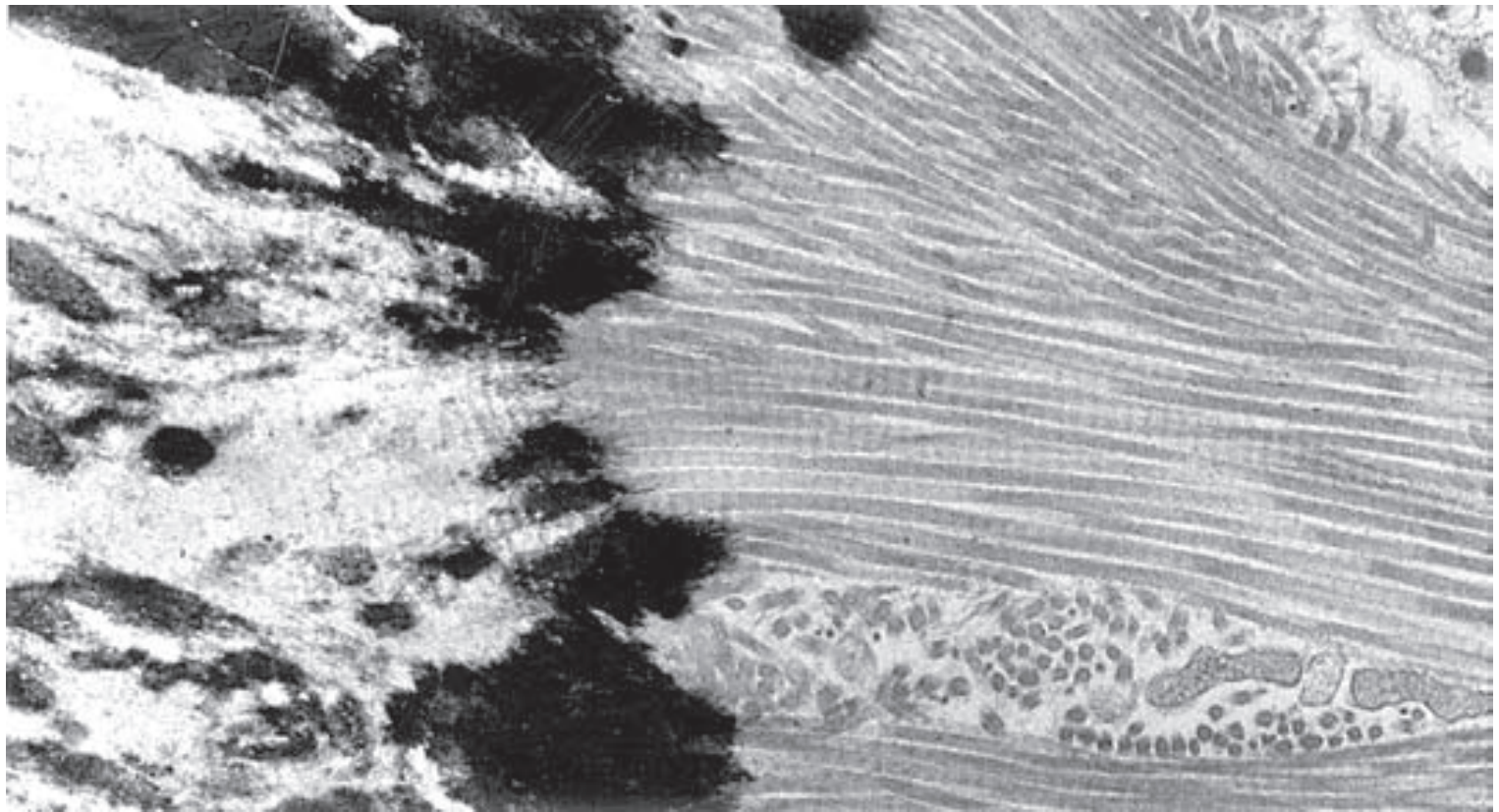


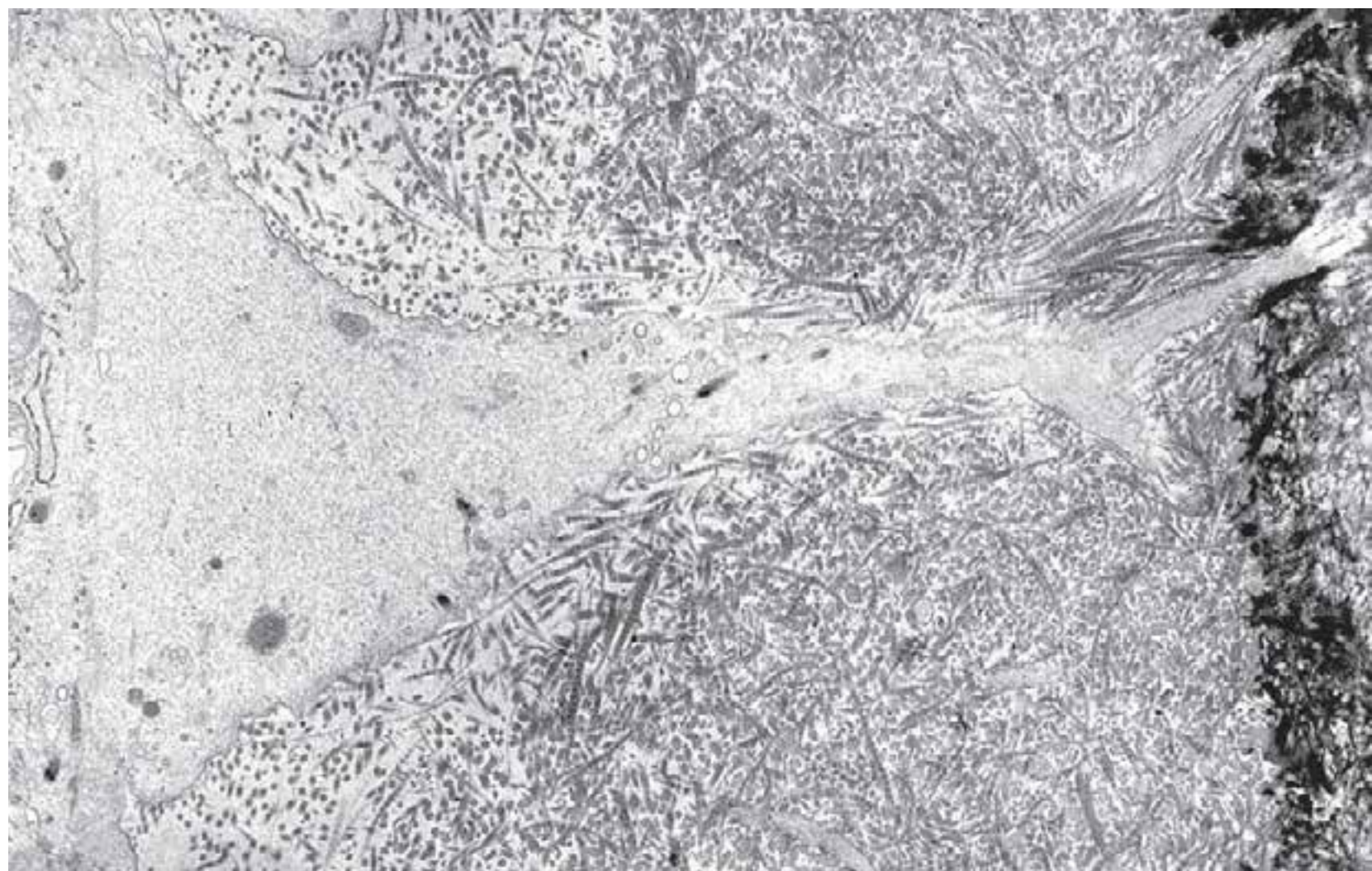


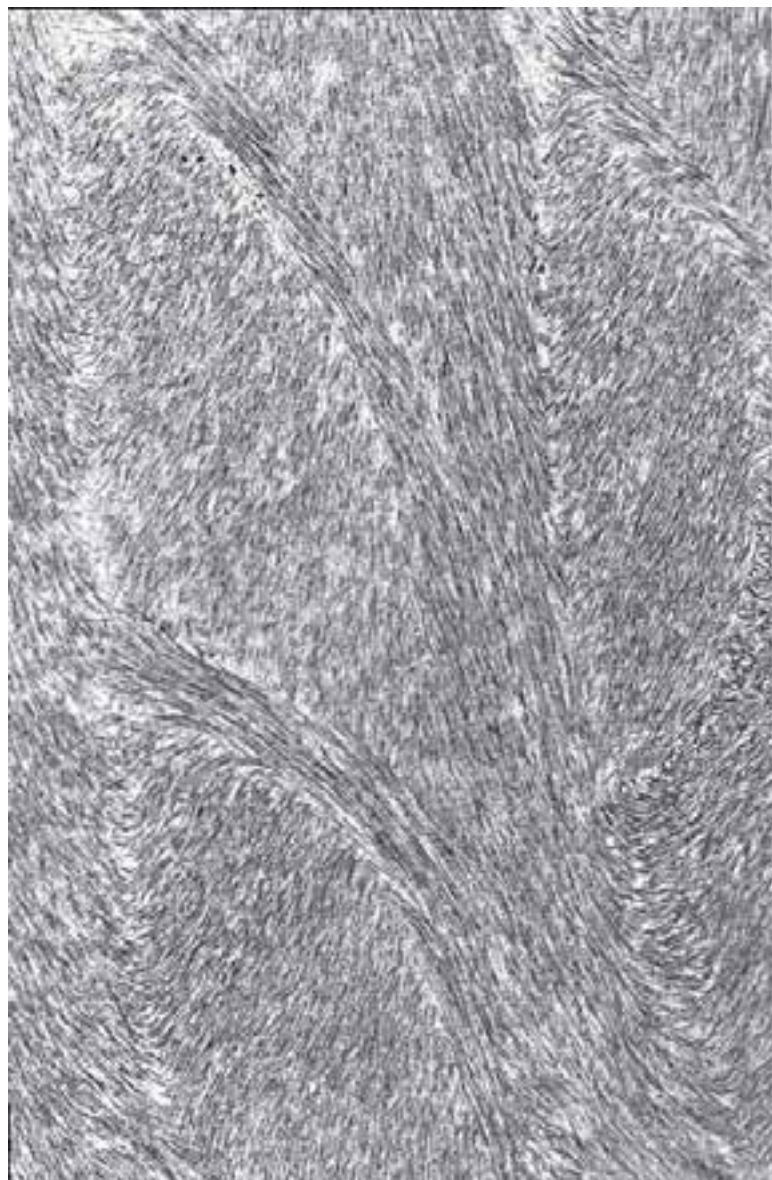


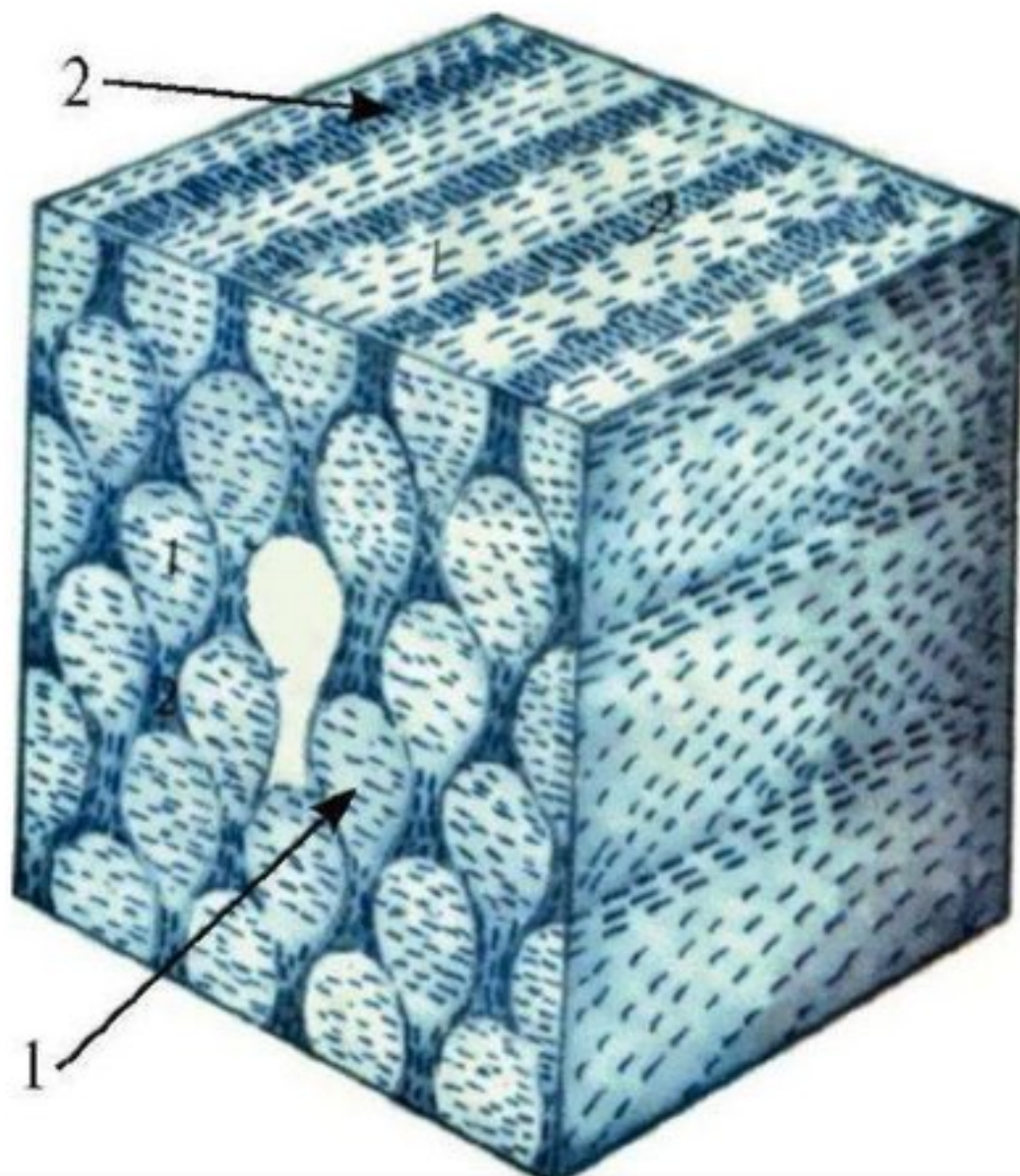




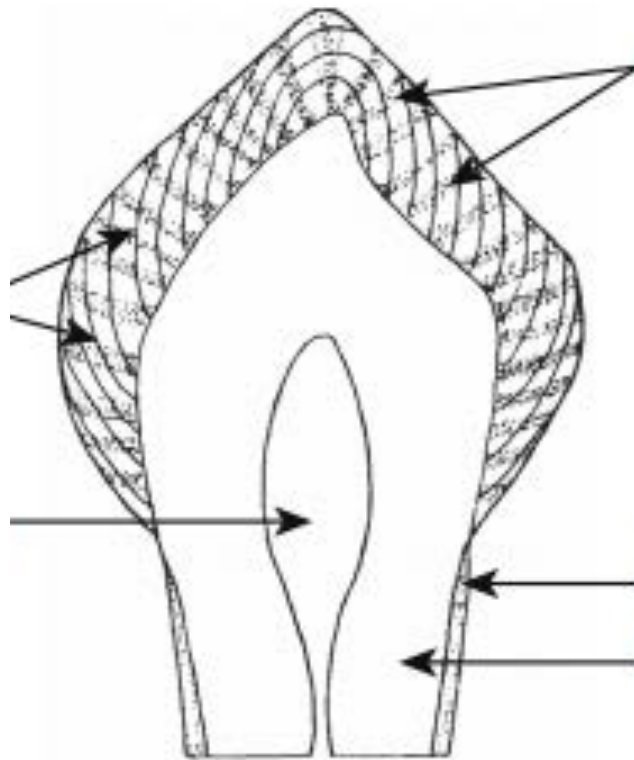




1. The diagram shows a cross-section of a tooth with a root canal. The root canal is filled with a material, and there are arrows pointing to various anatomical features.

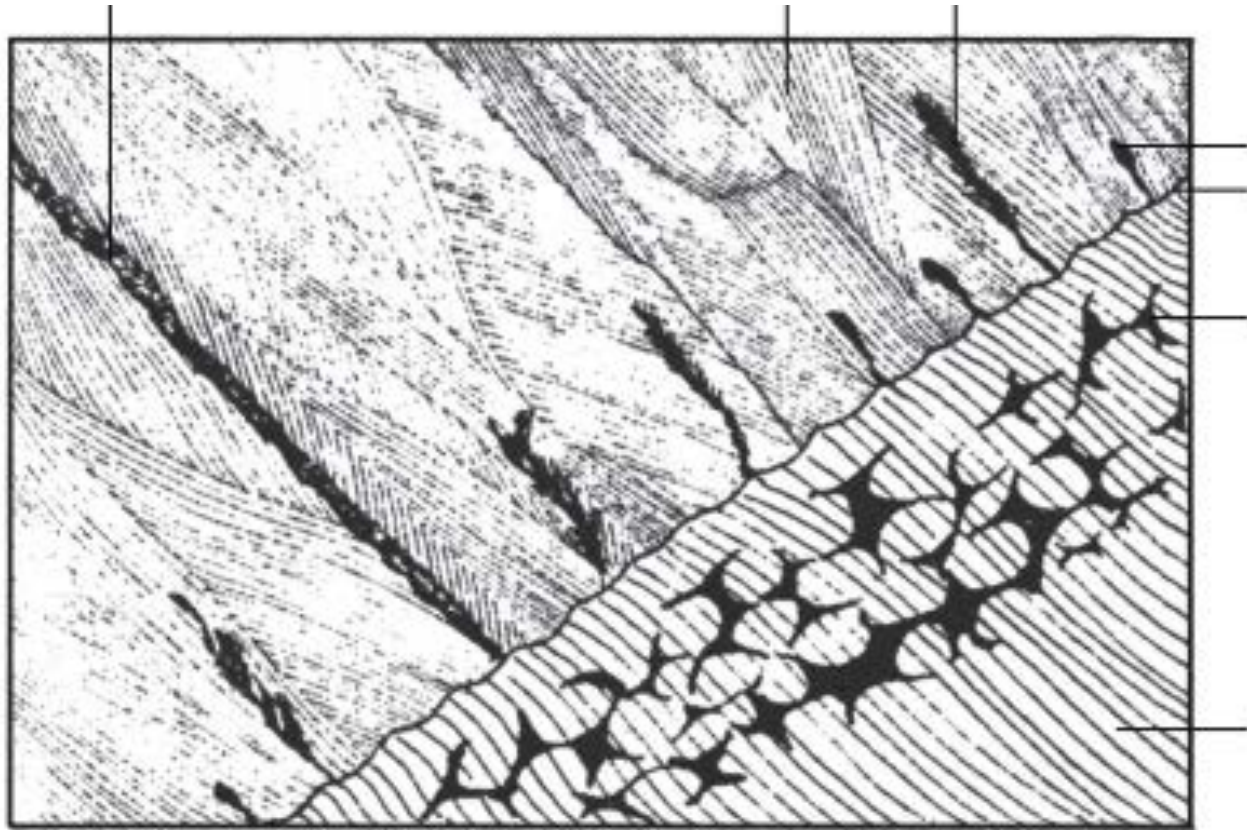

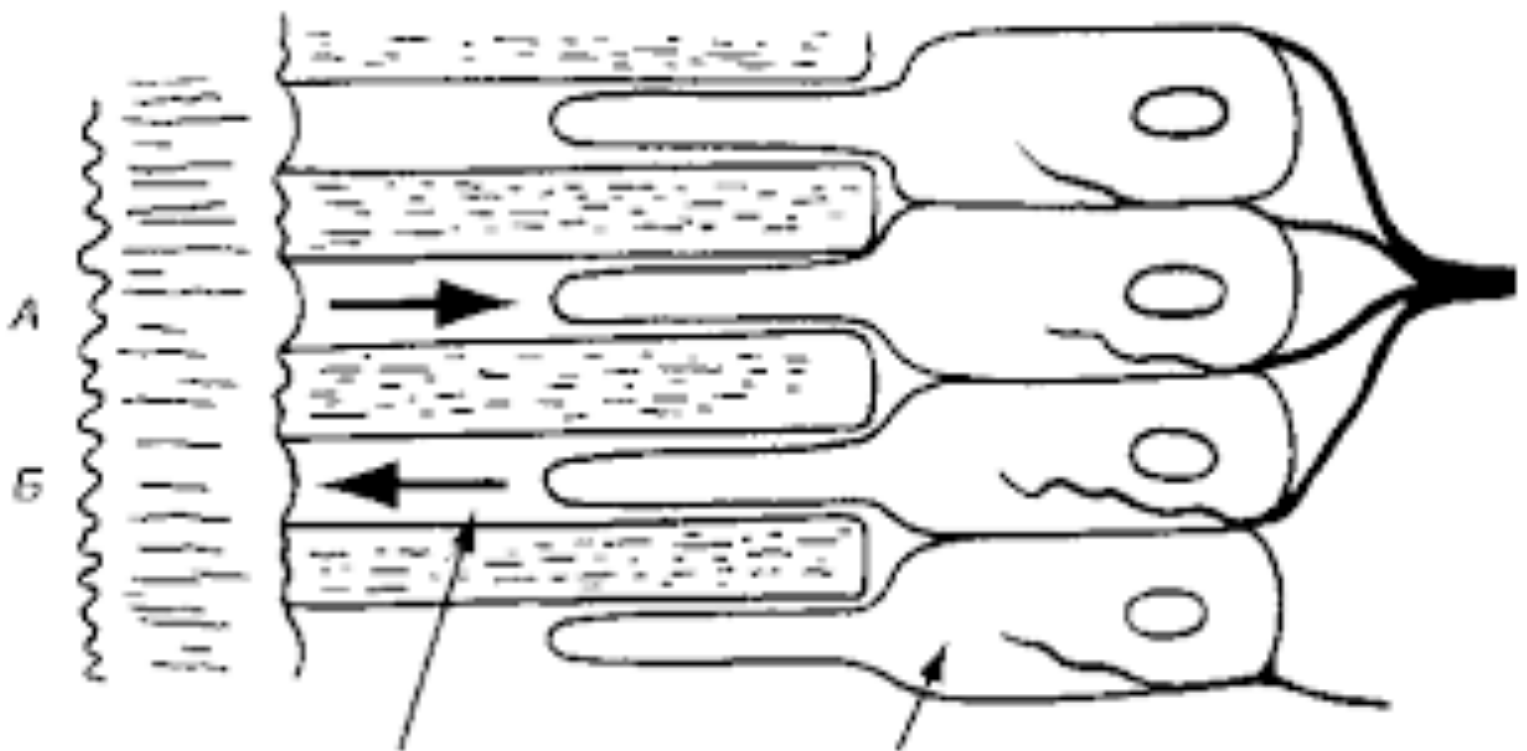

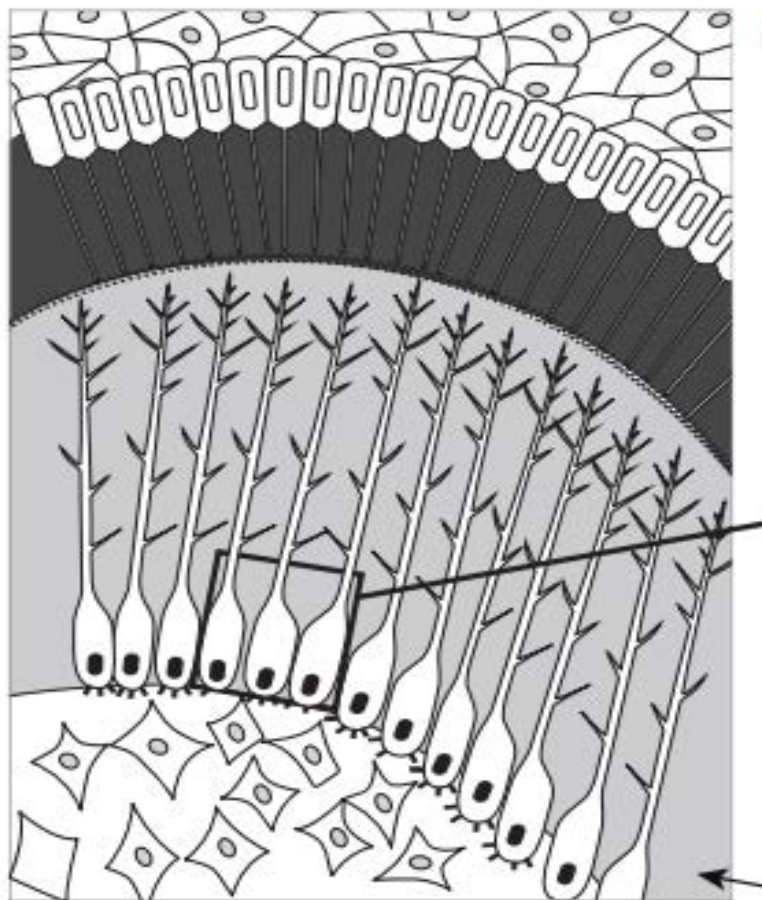

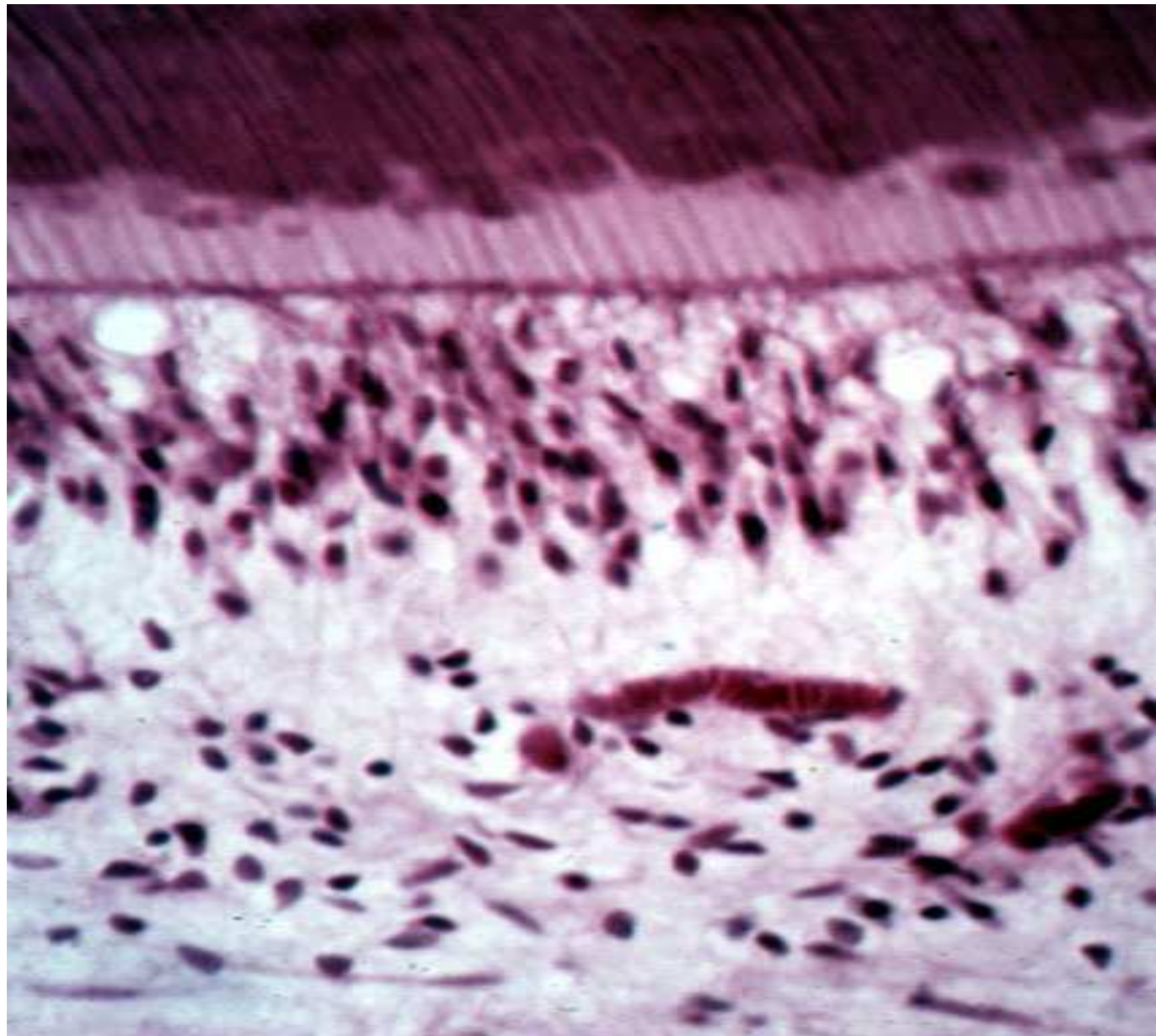

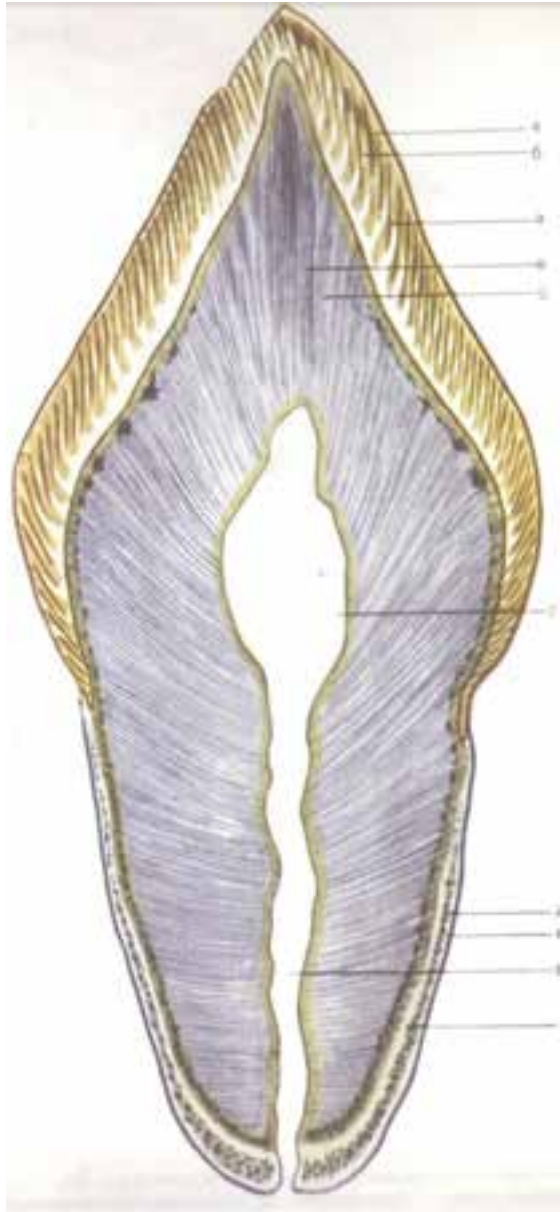

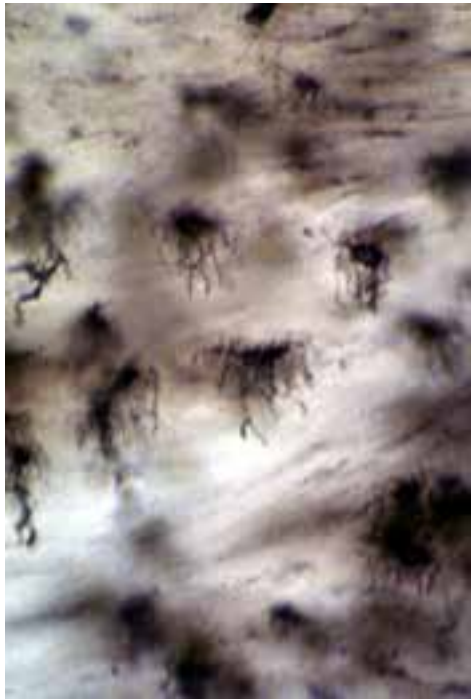

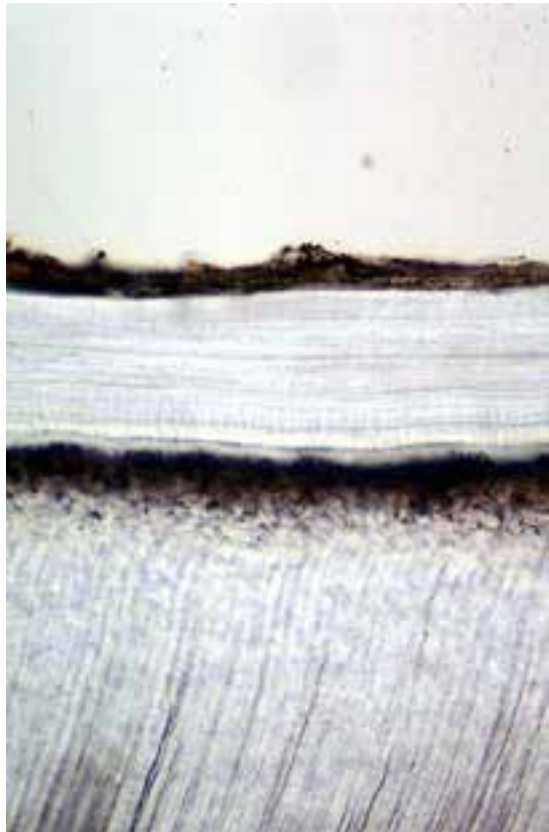

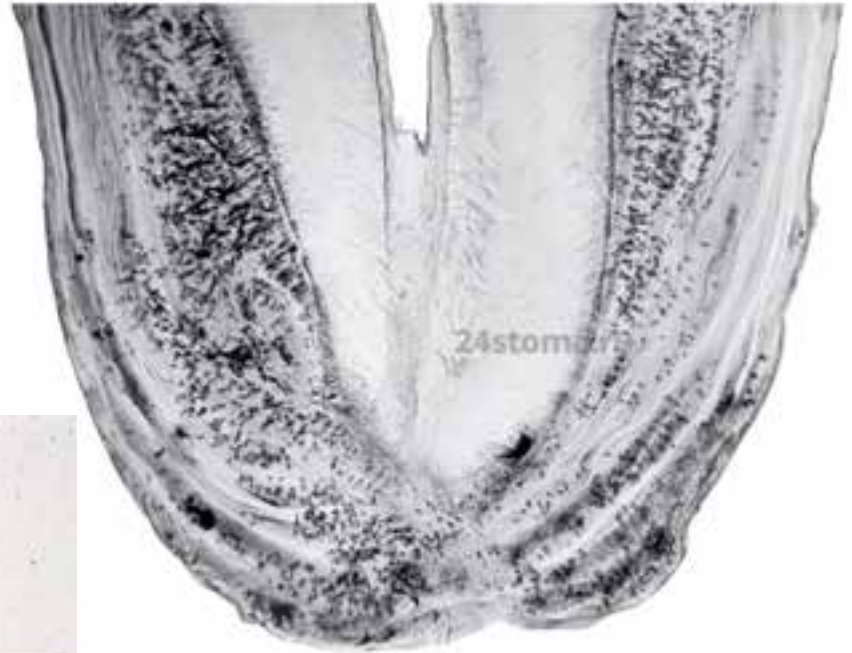

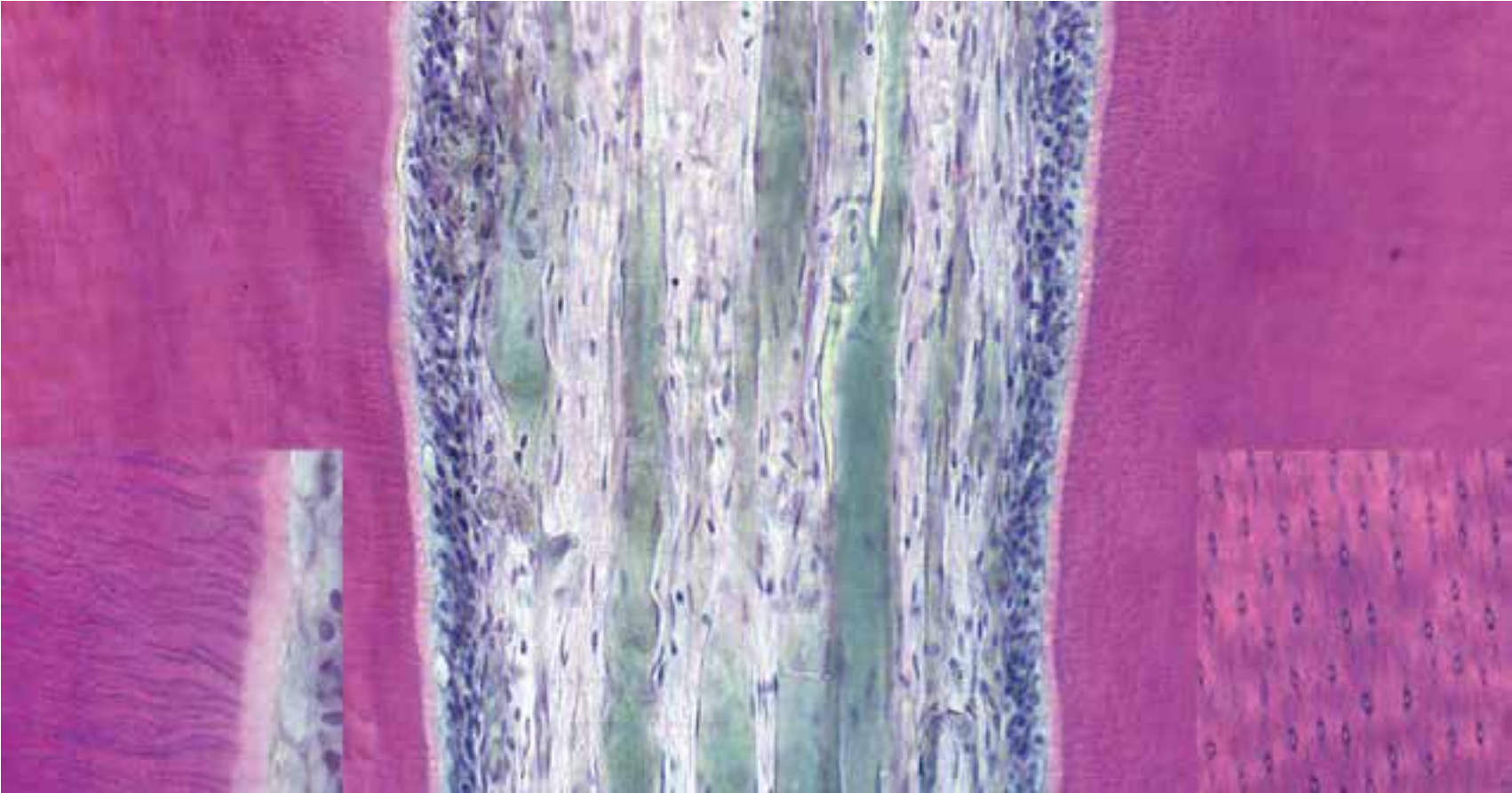

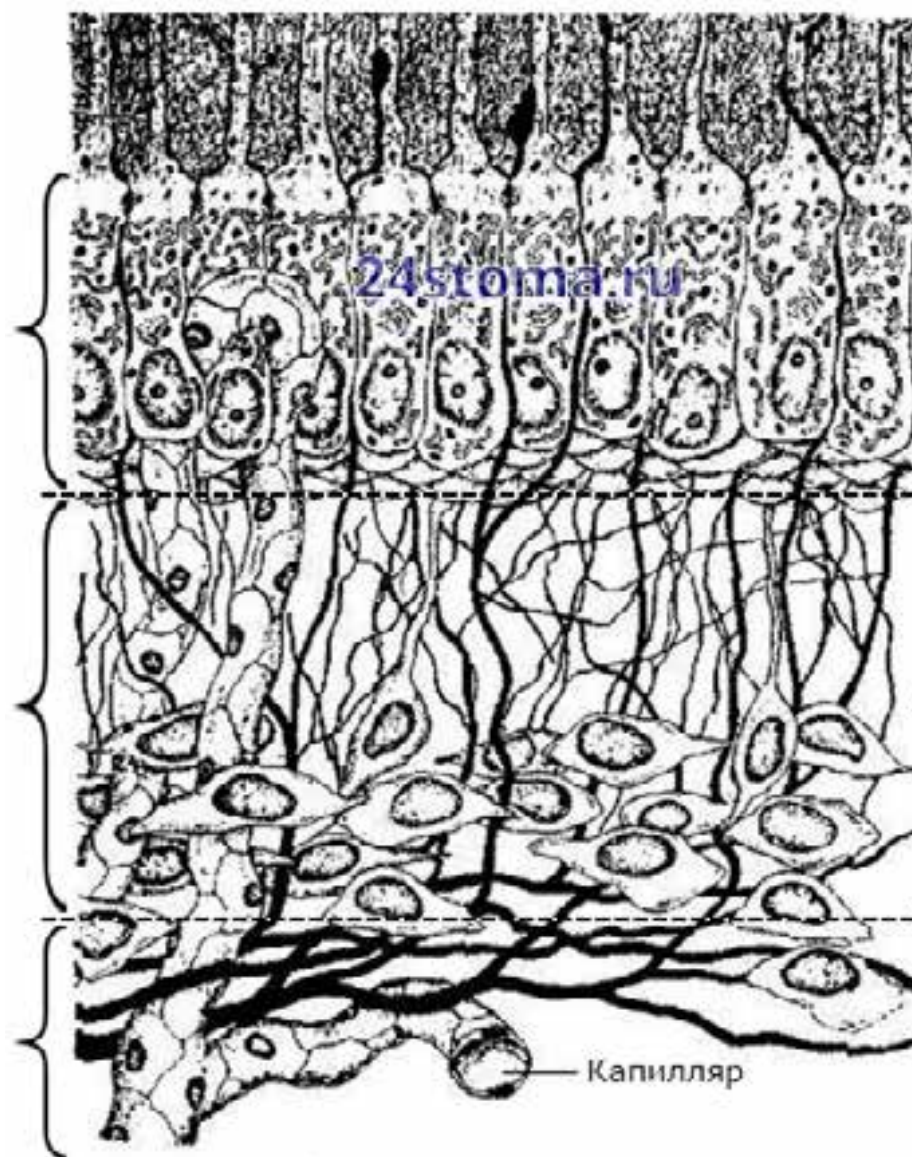

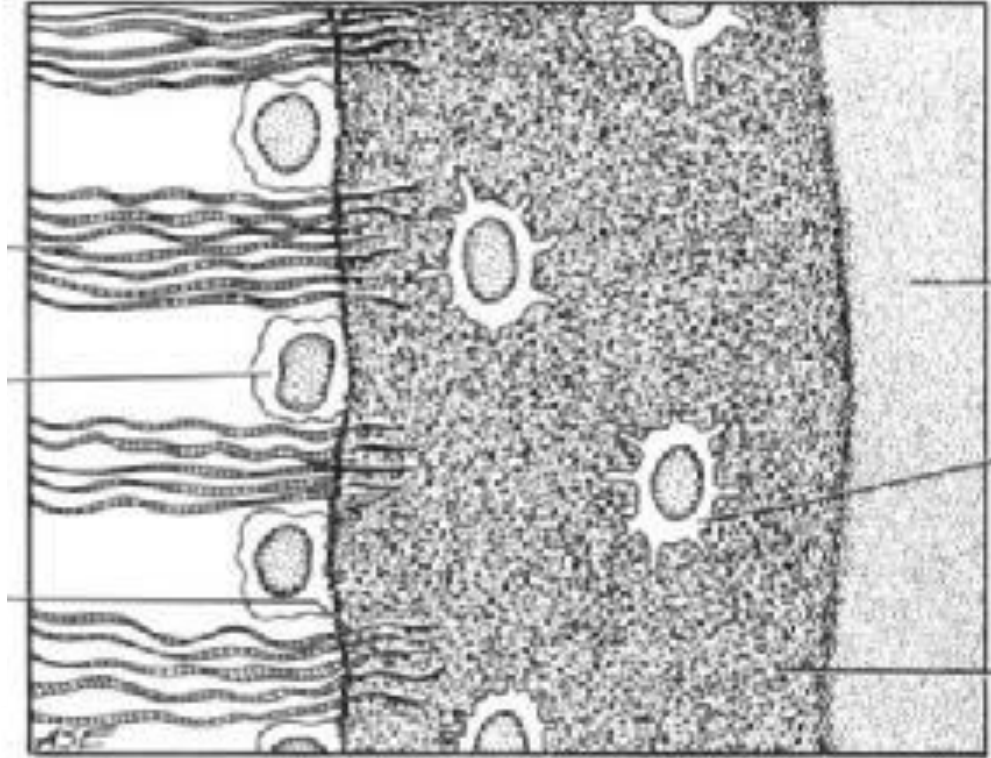

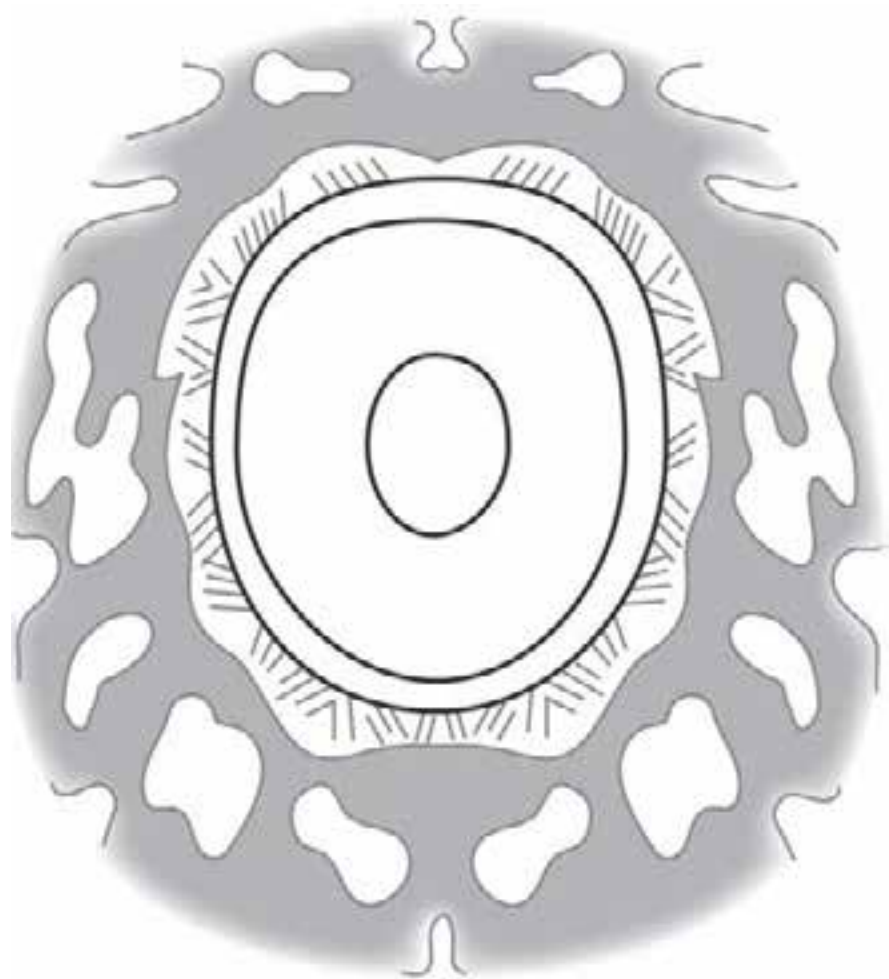

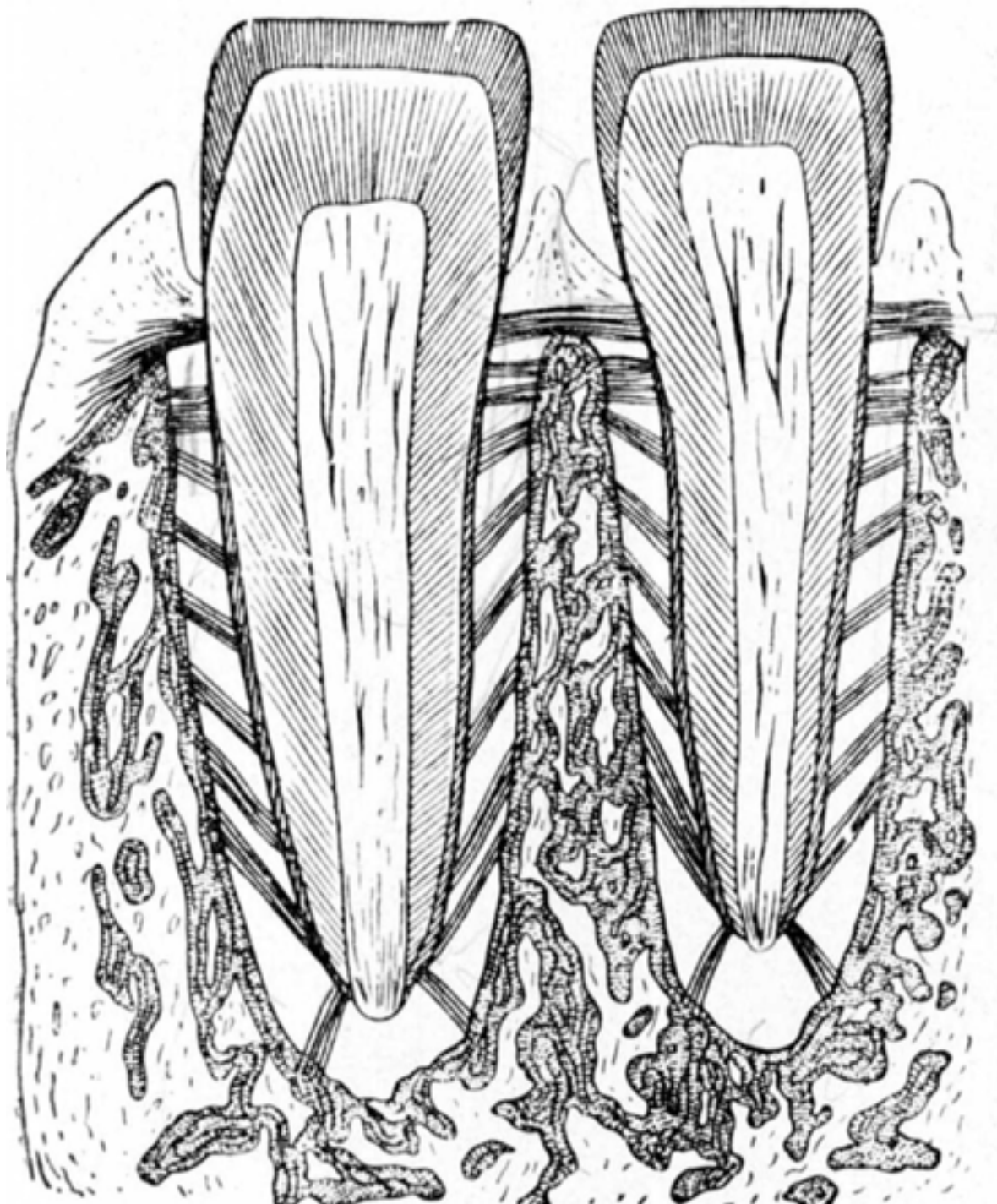

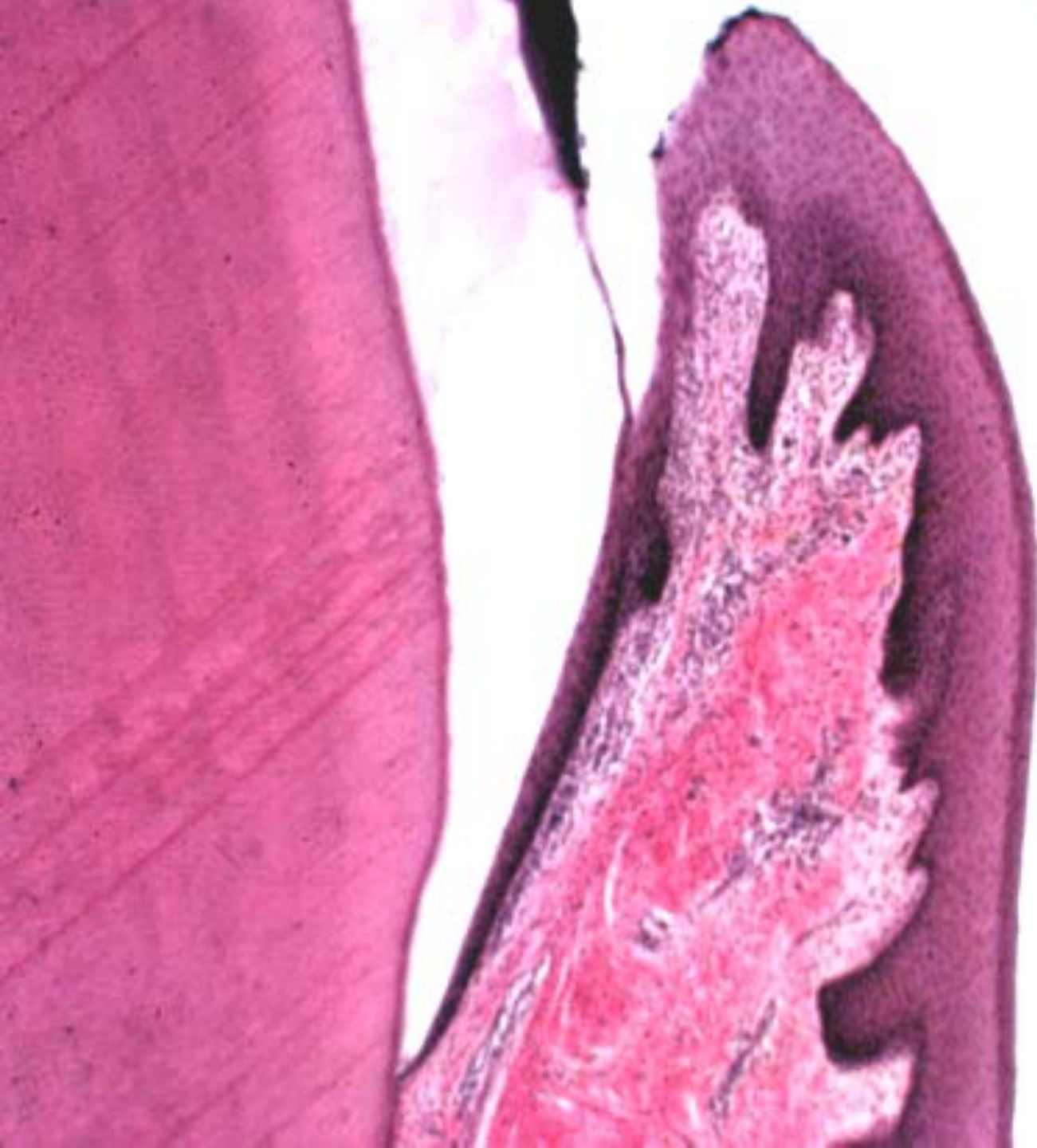

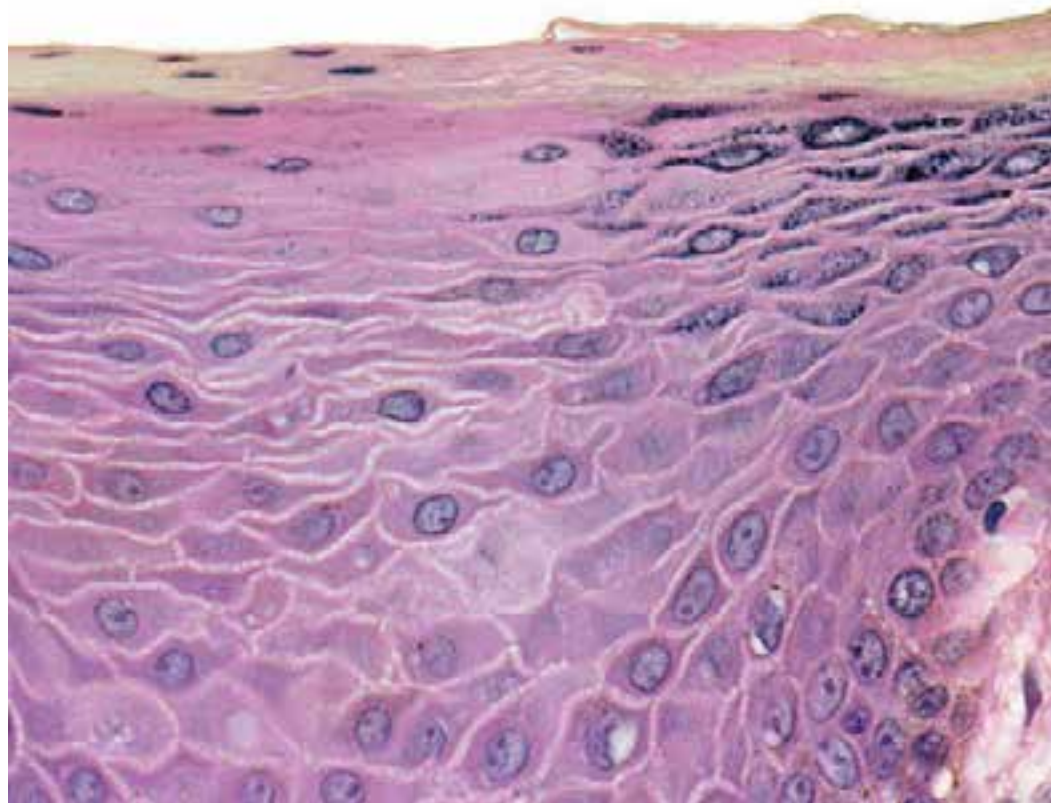

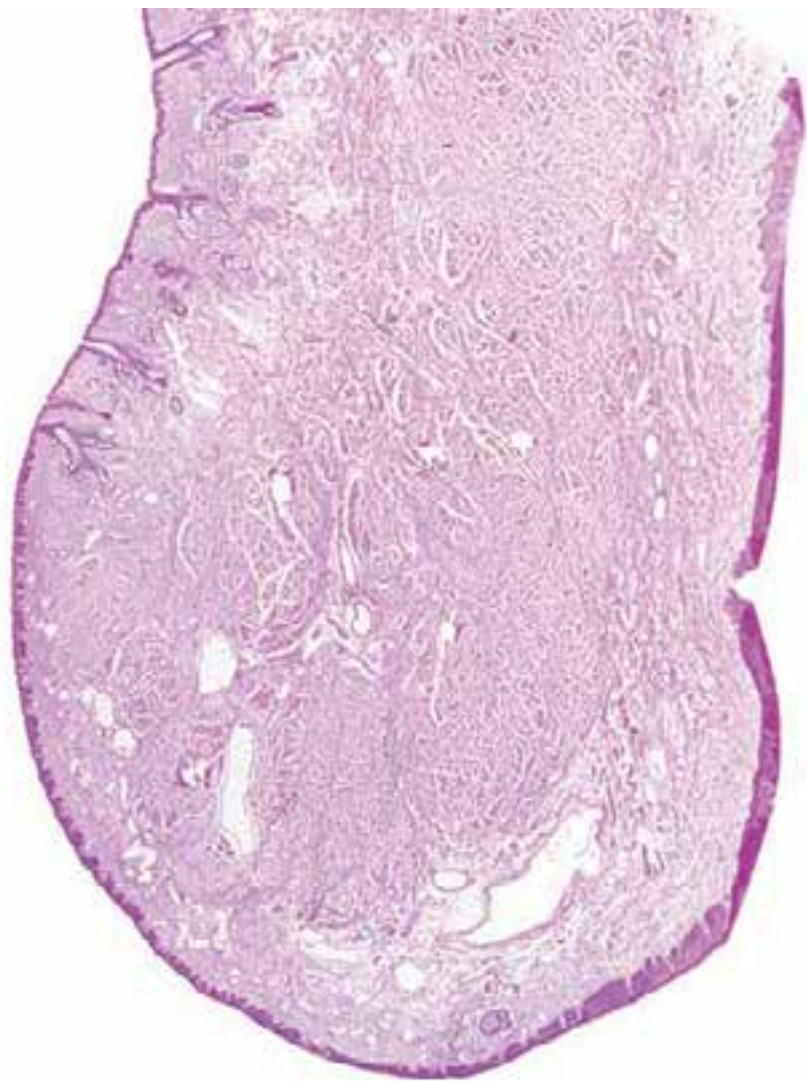

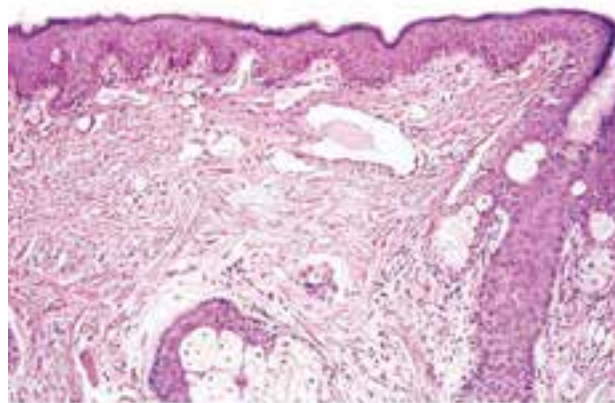

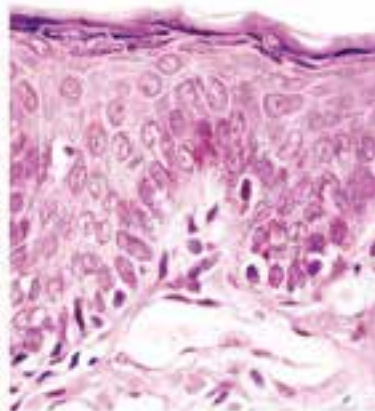

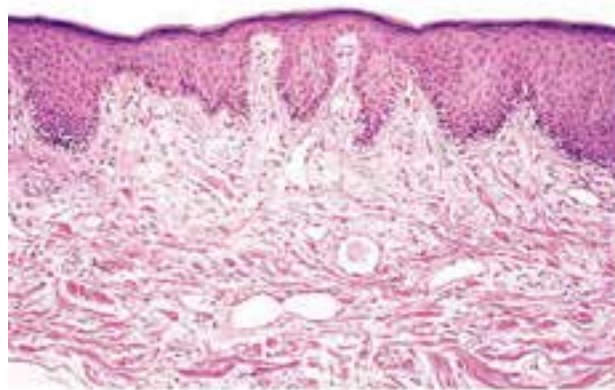

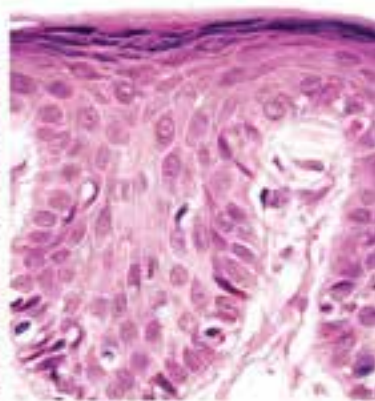

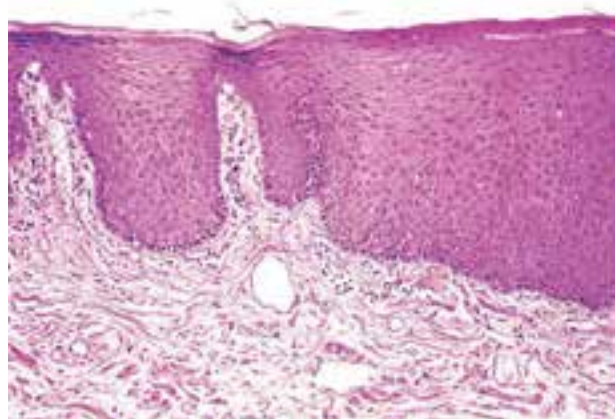

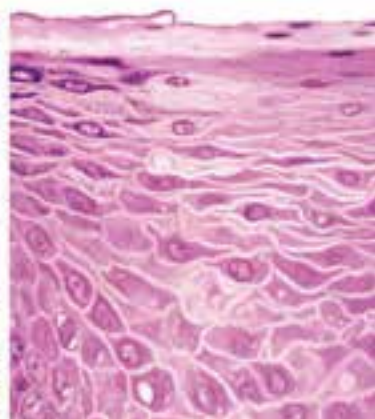

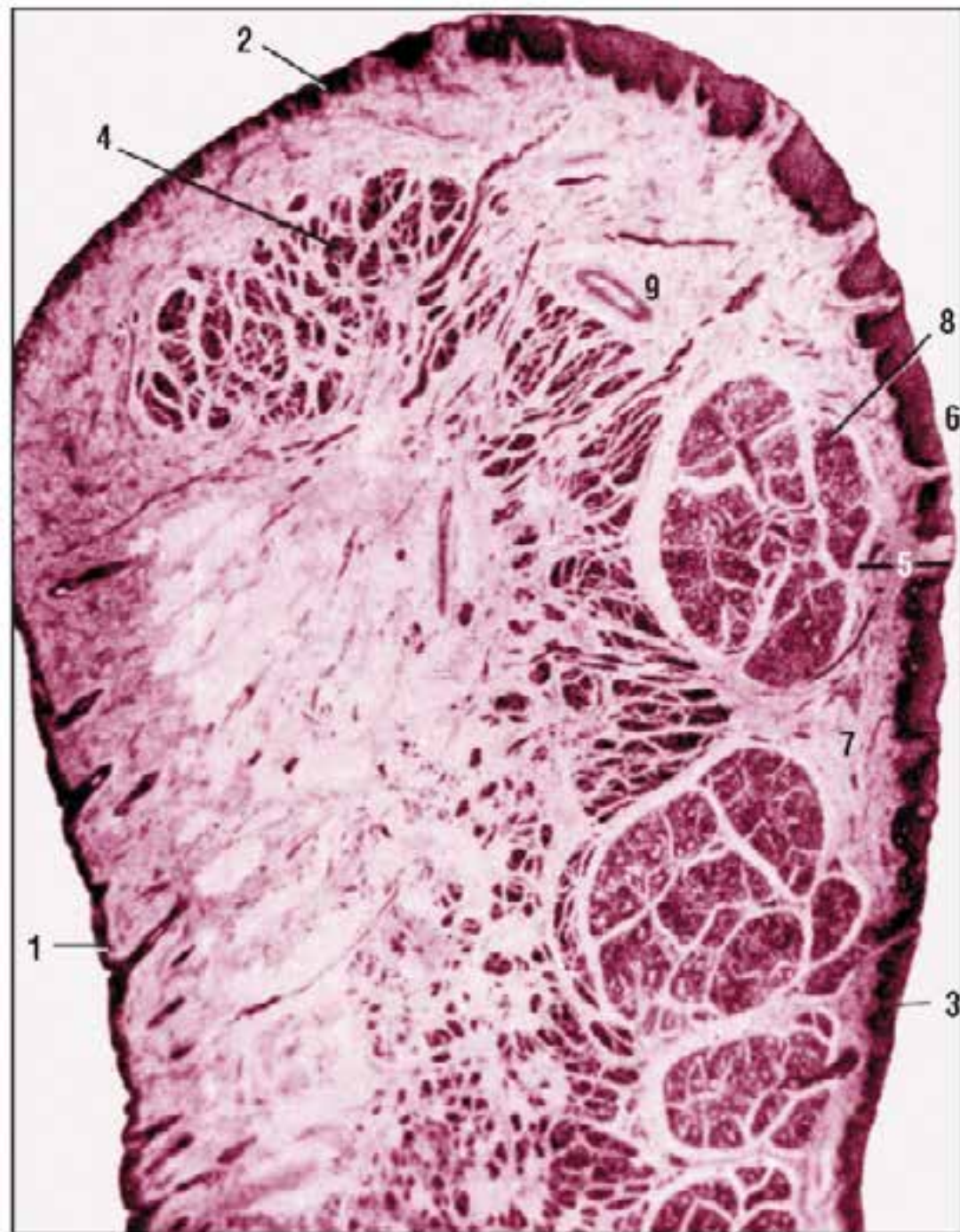

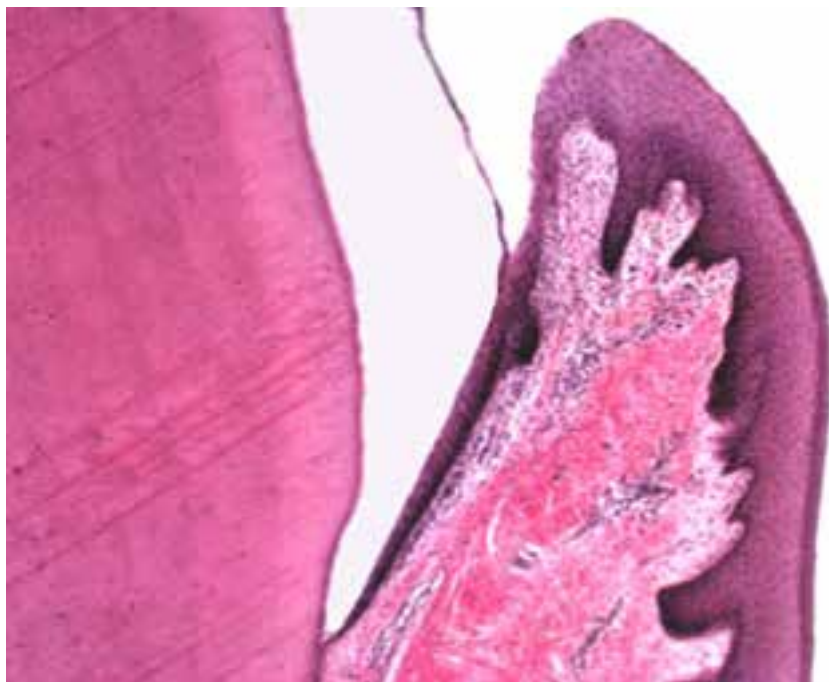

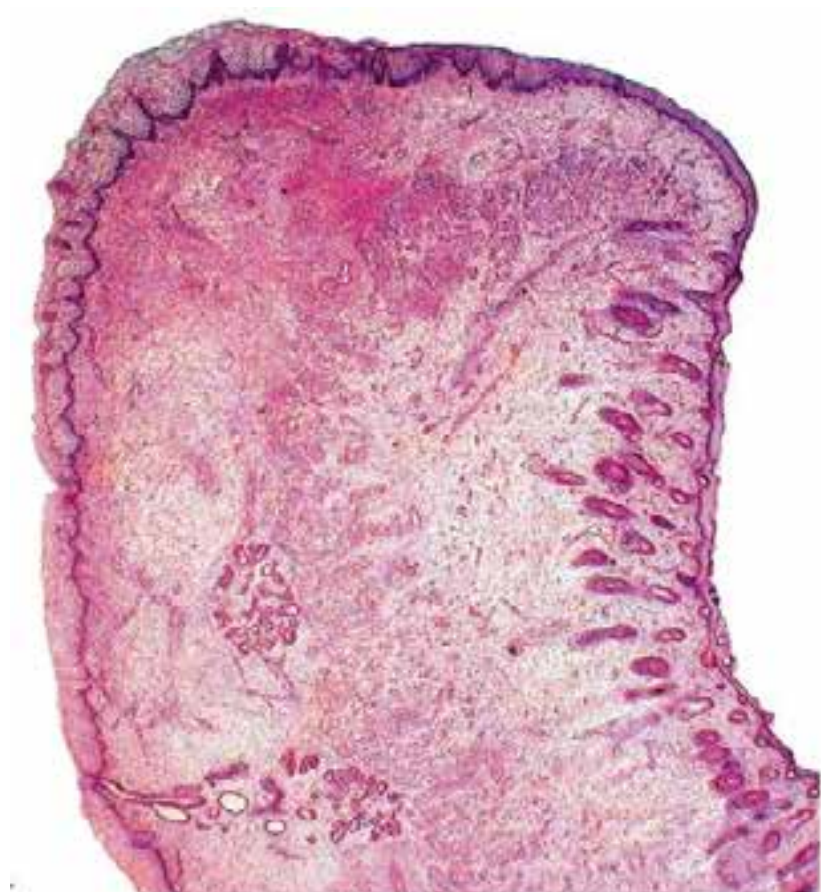

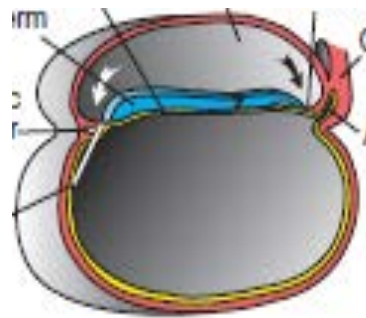

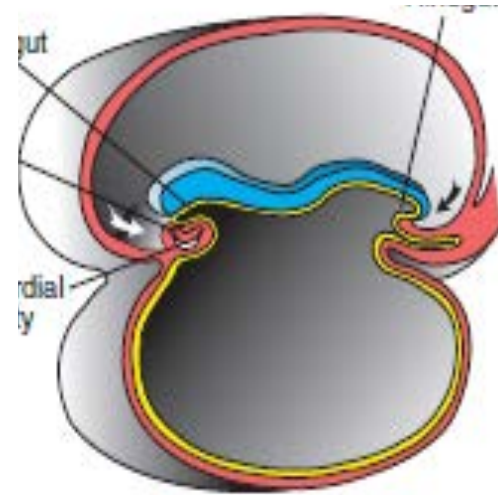

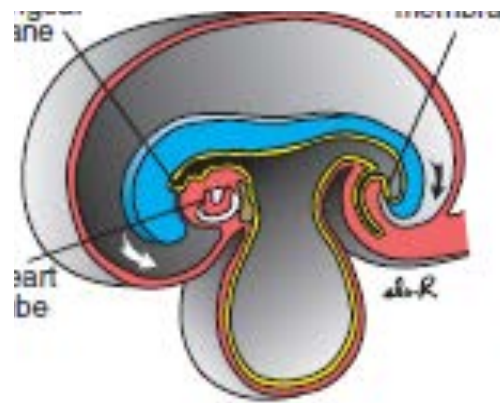

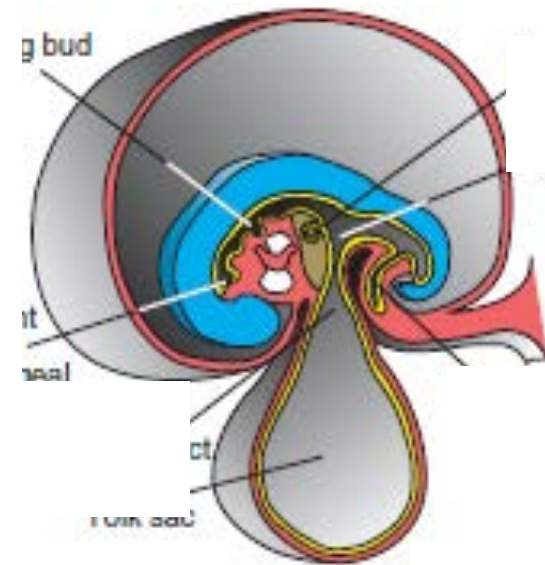

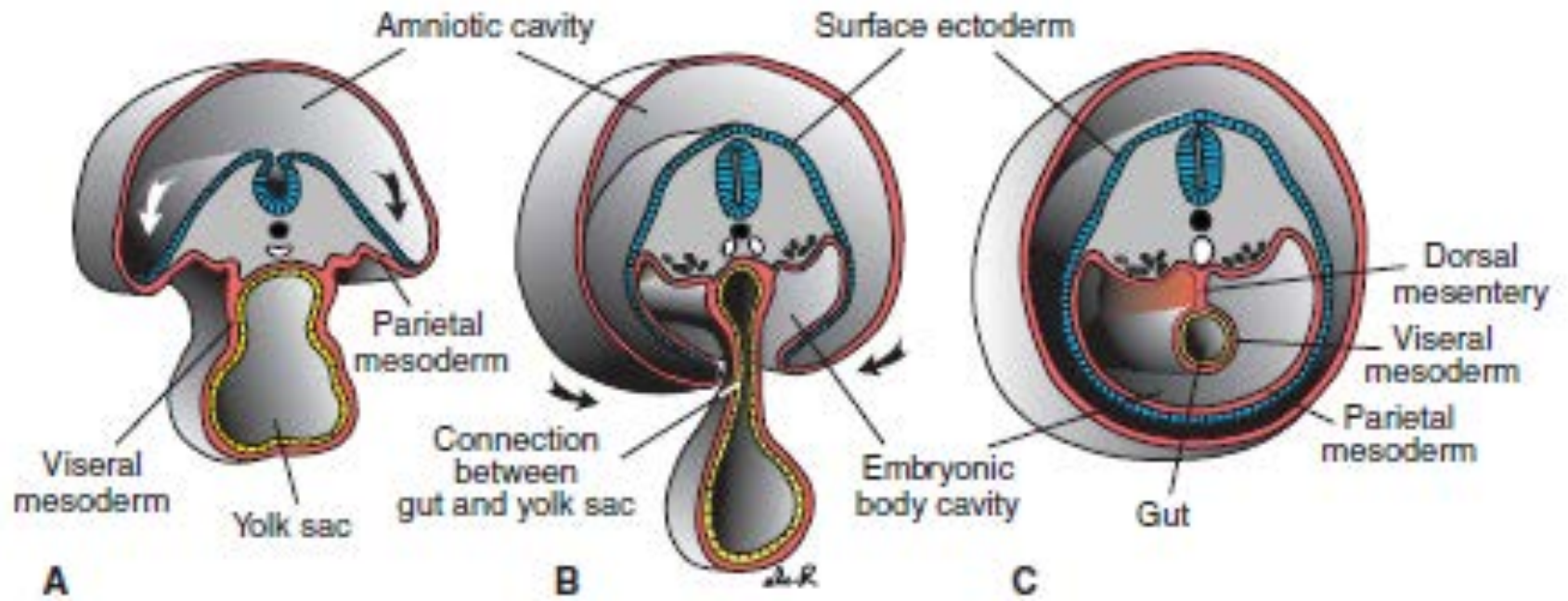

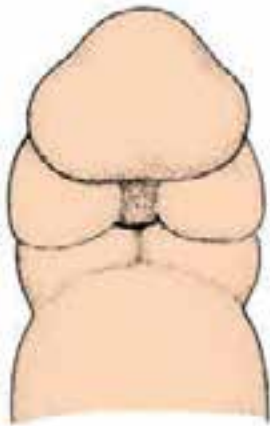

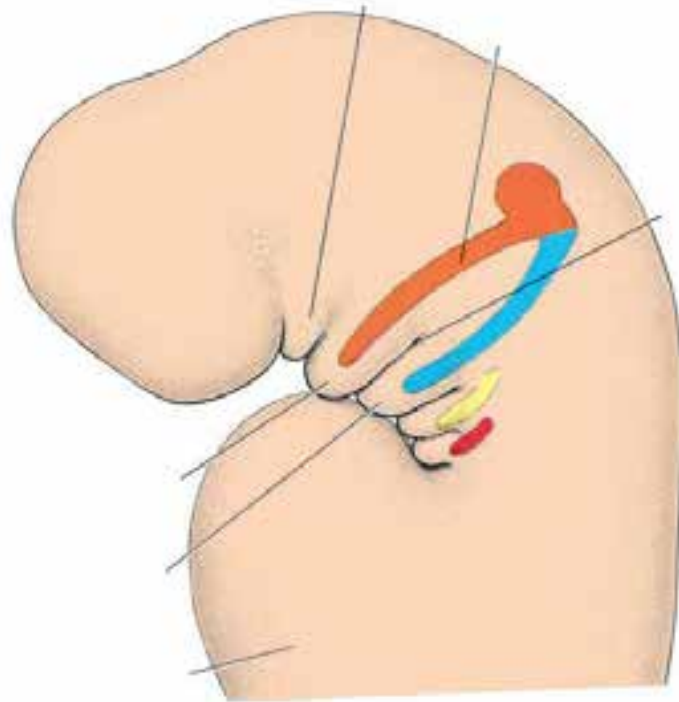

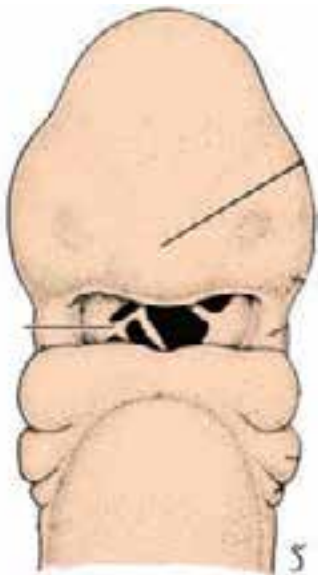

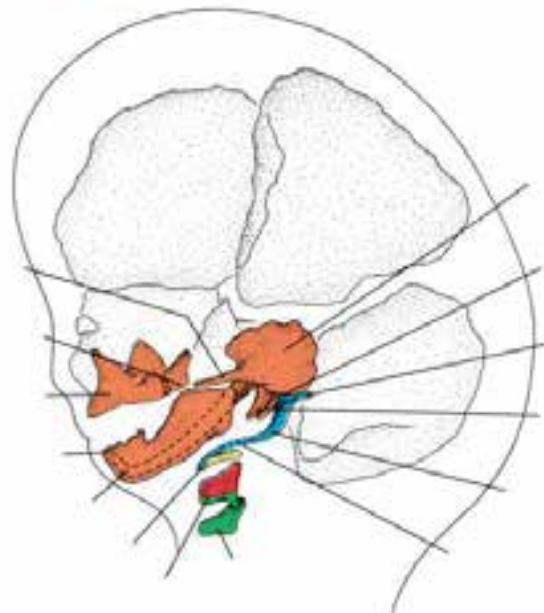

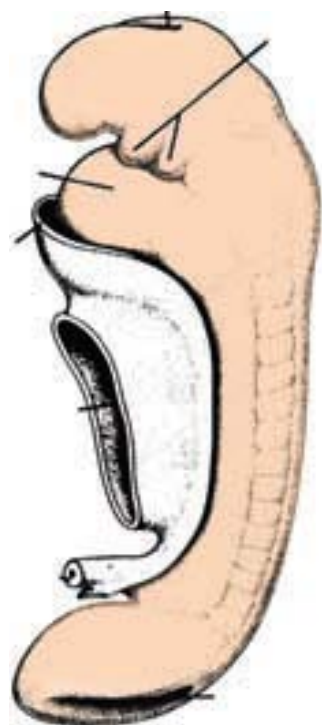

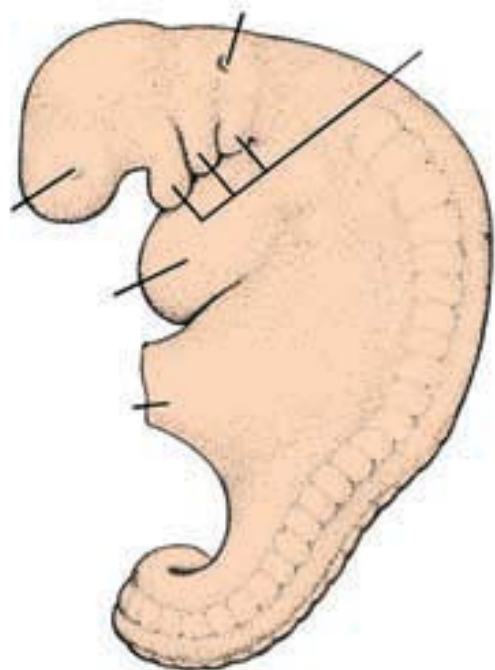

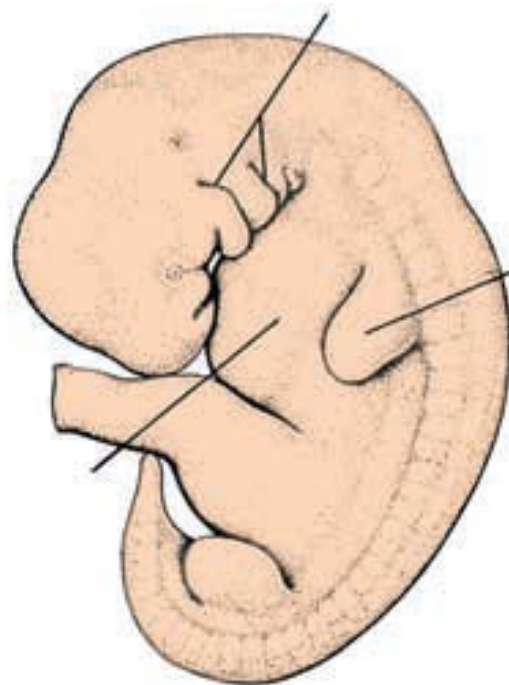

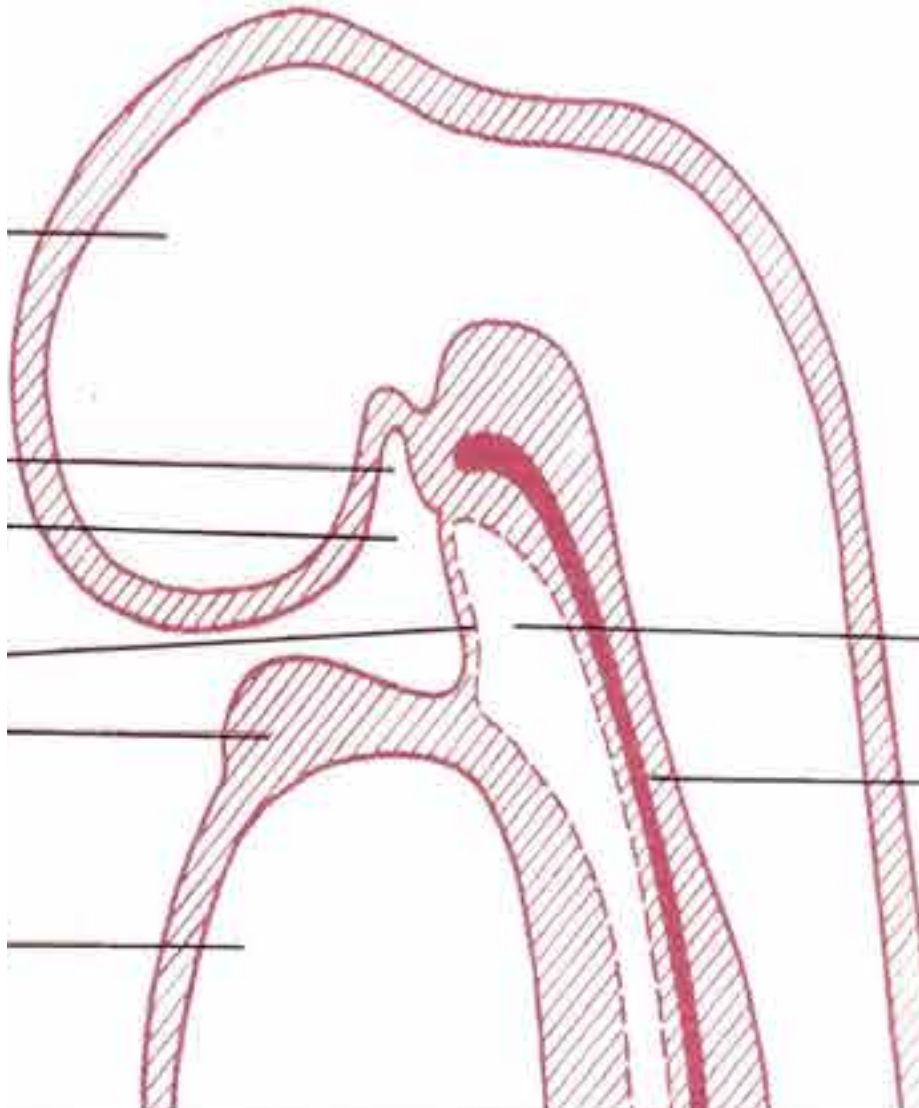

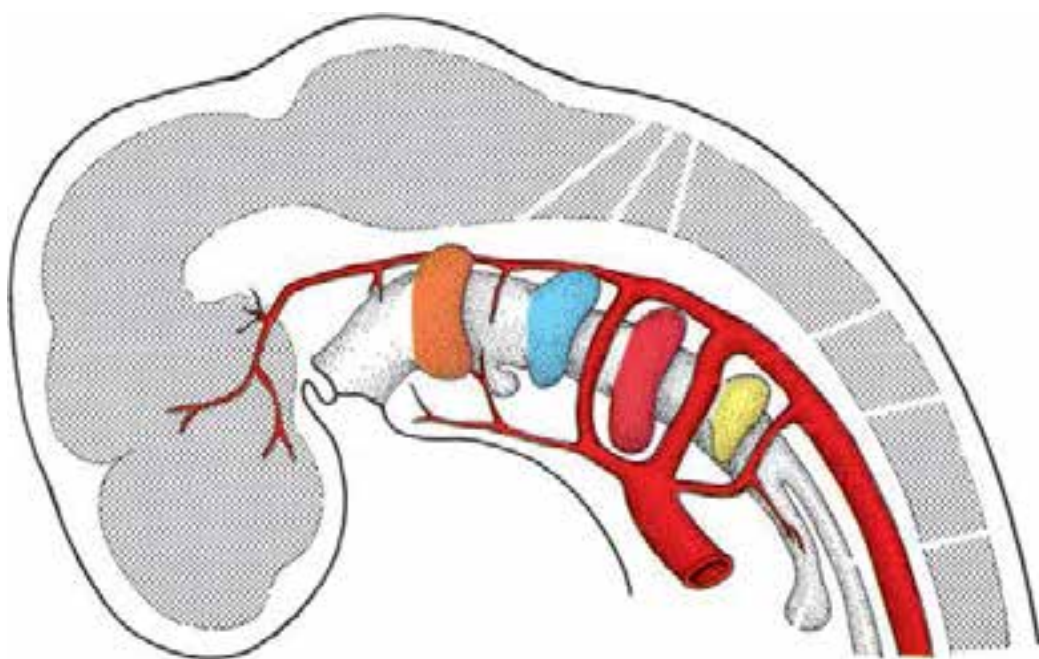

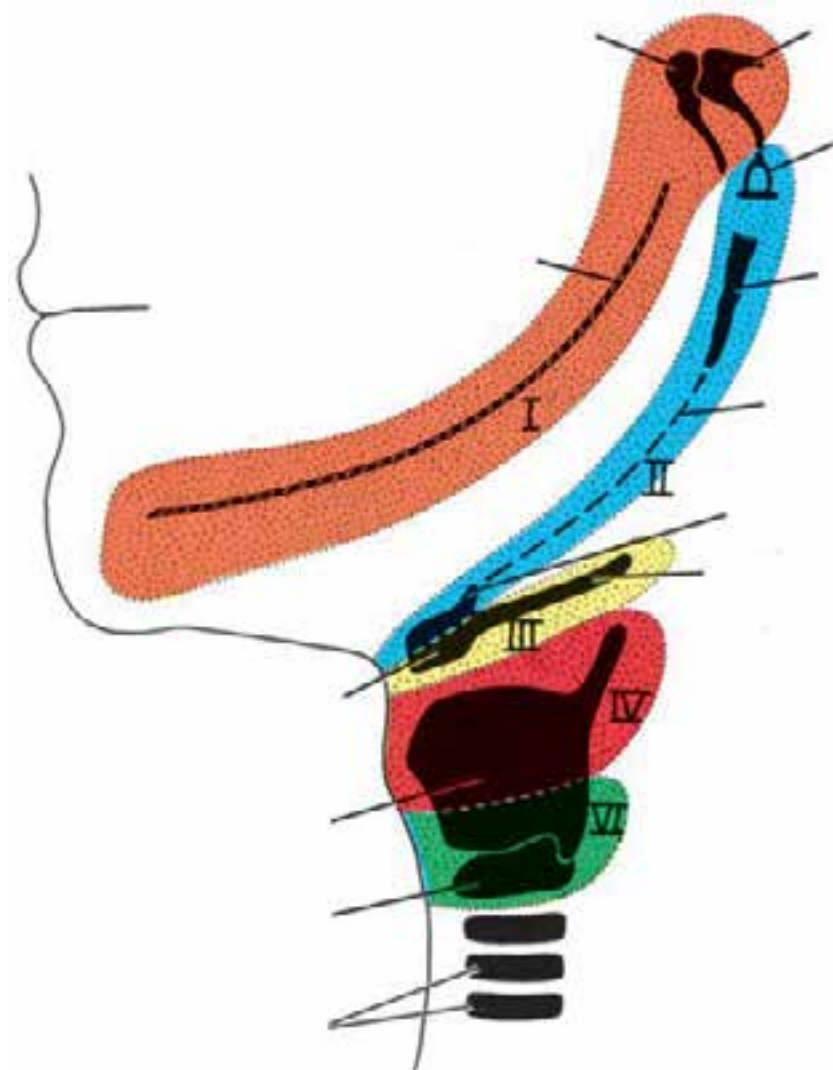

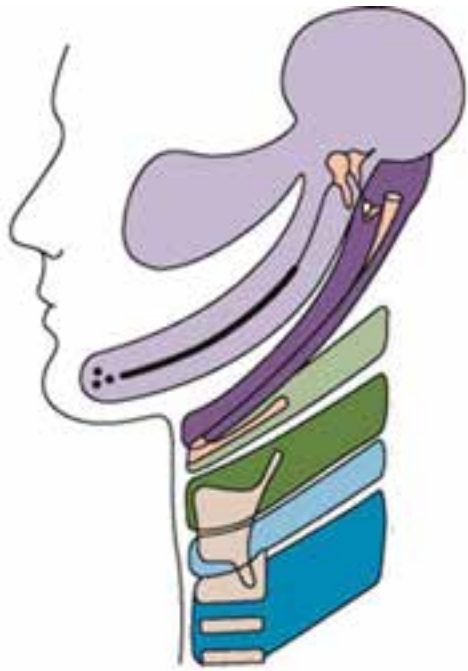

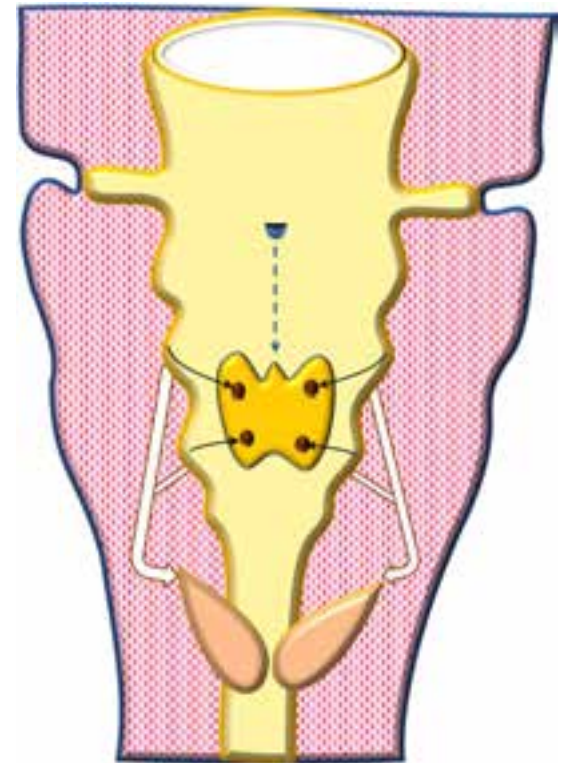

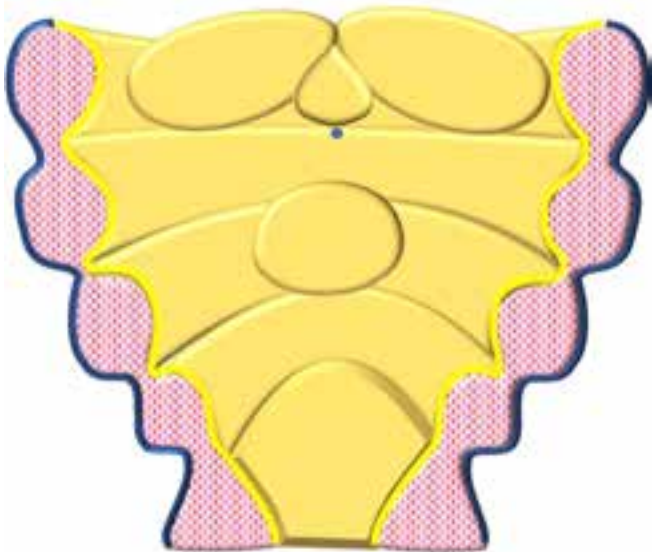

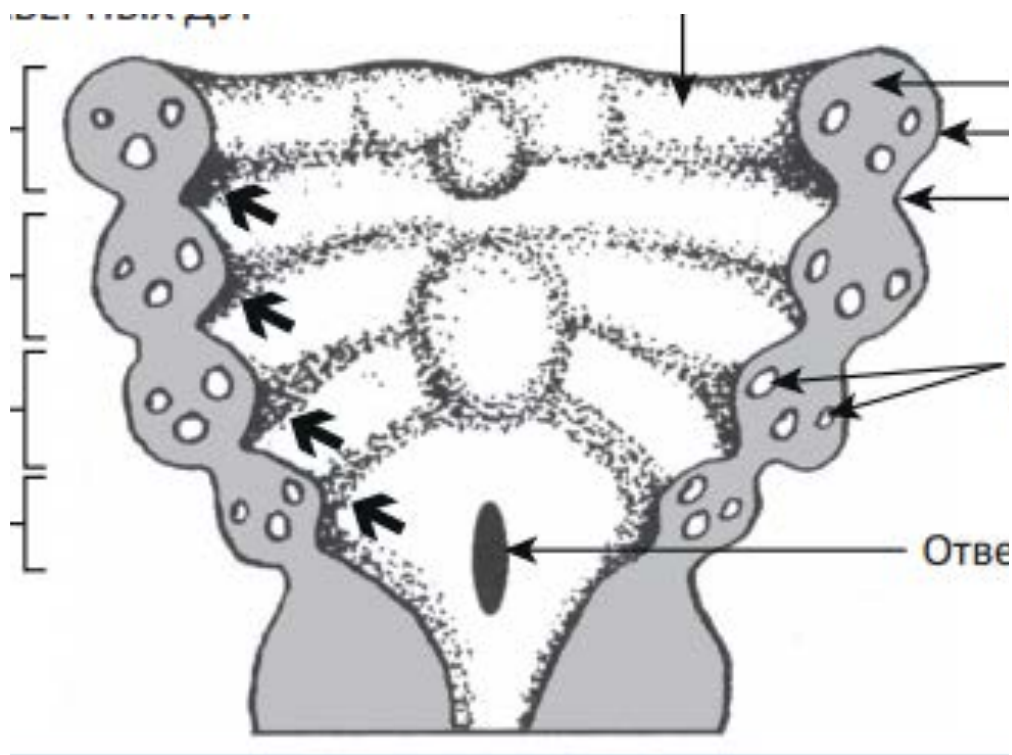

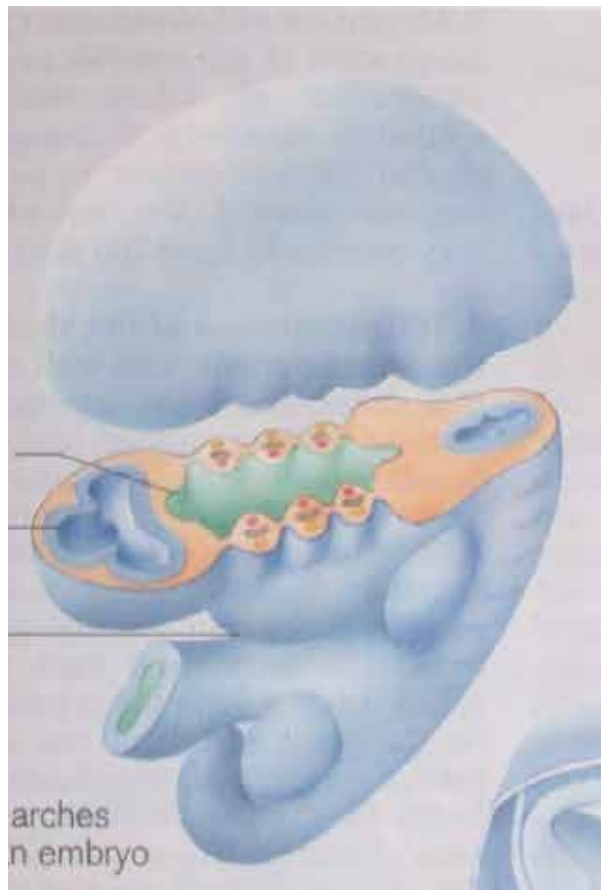

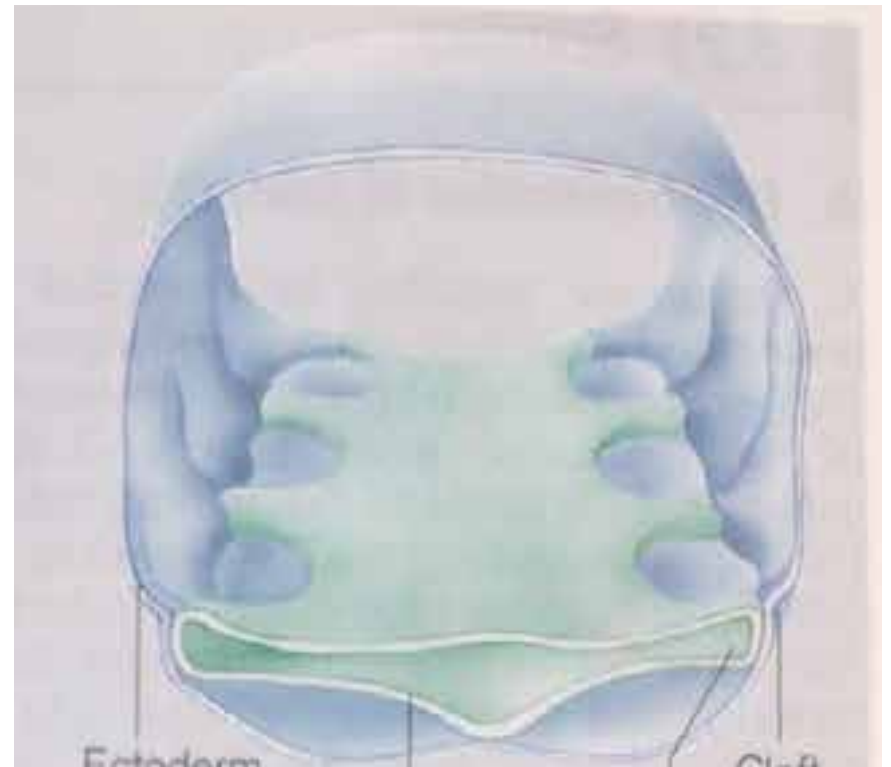

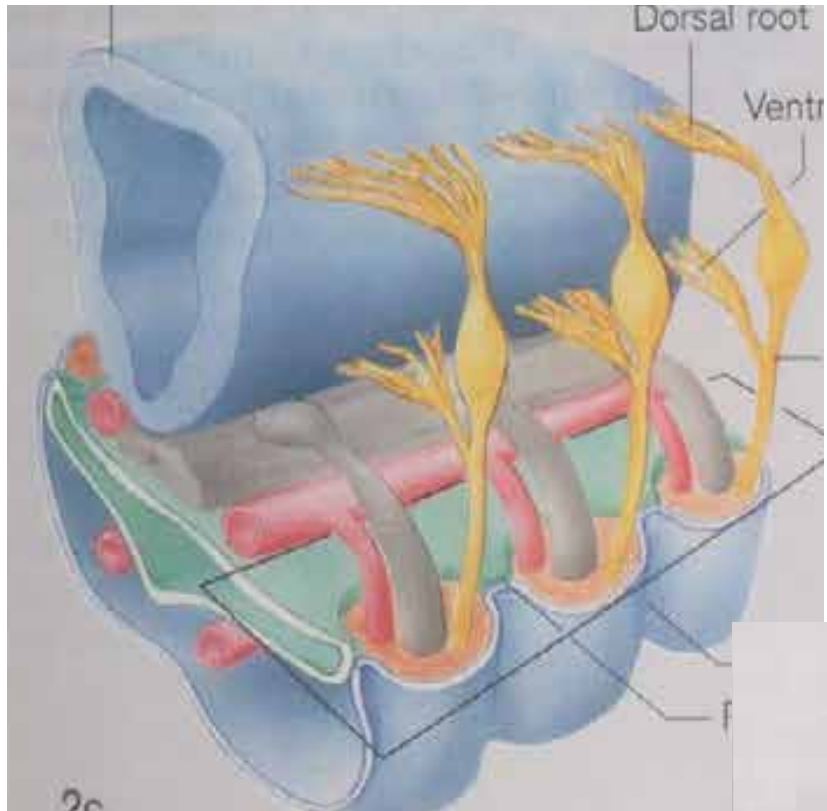

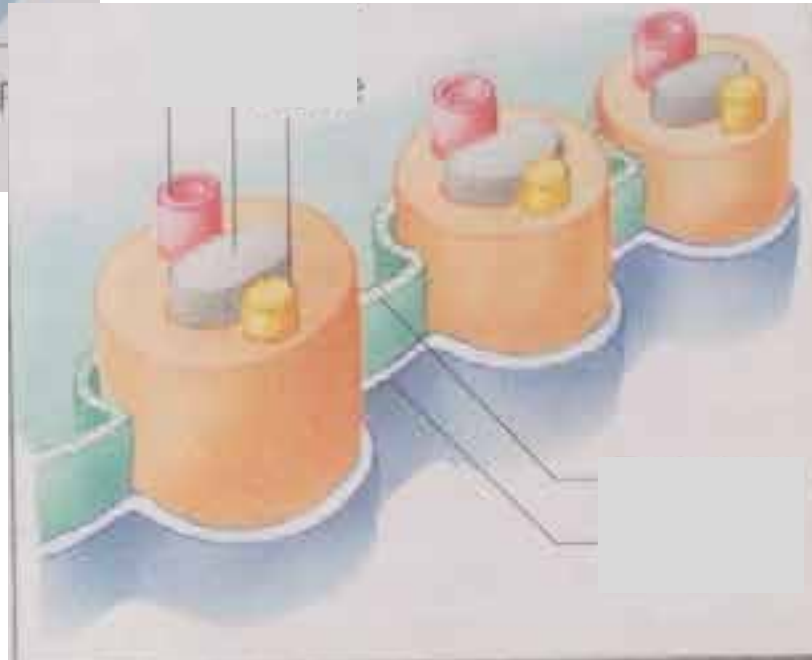

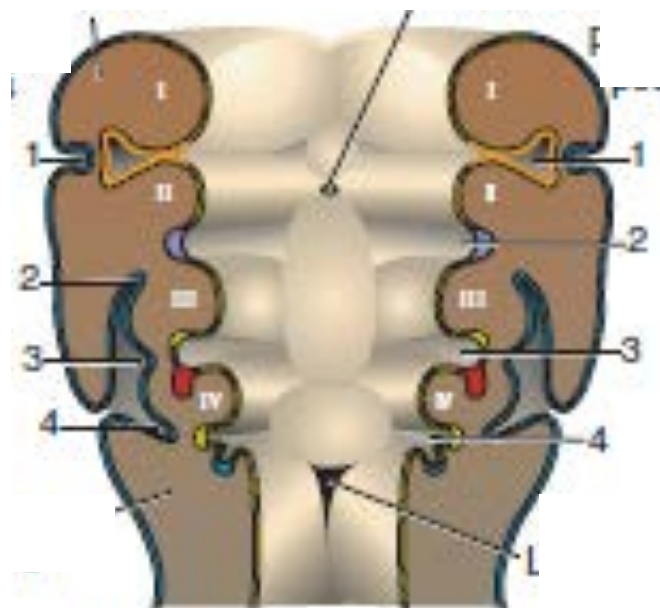

A



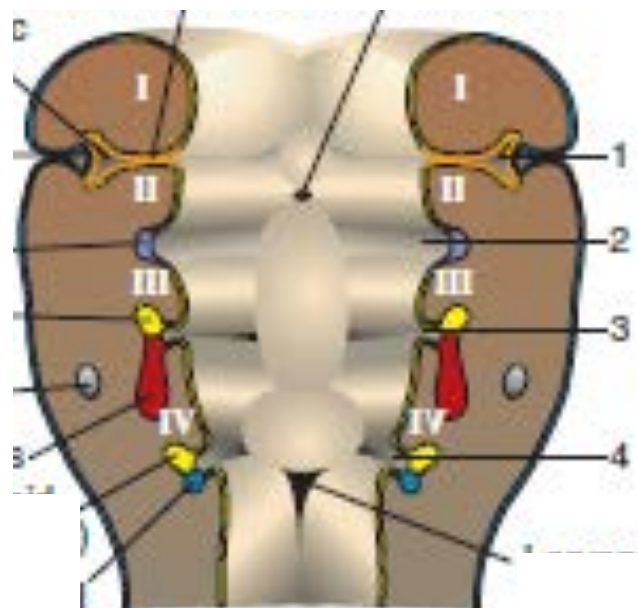

B

