MICROSCOPIC
PREPARATIONS
OF
CONTROL
ON SECTION 4



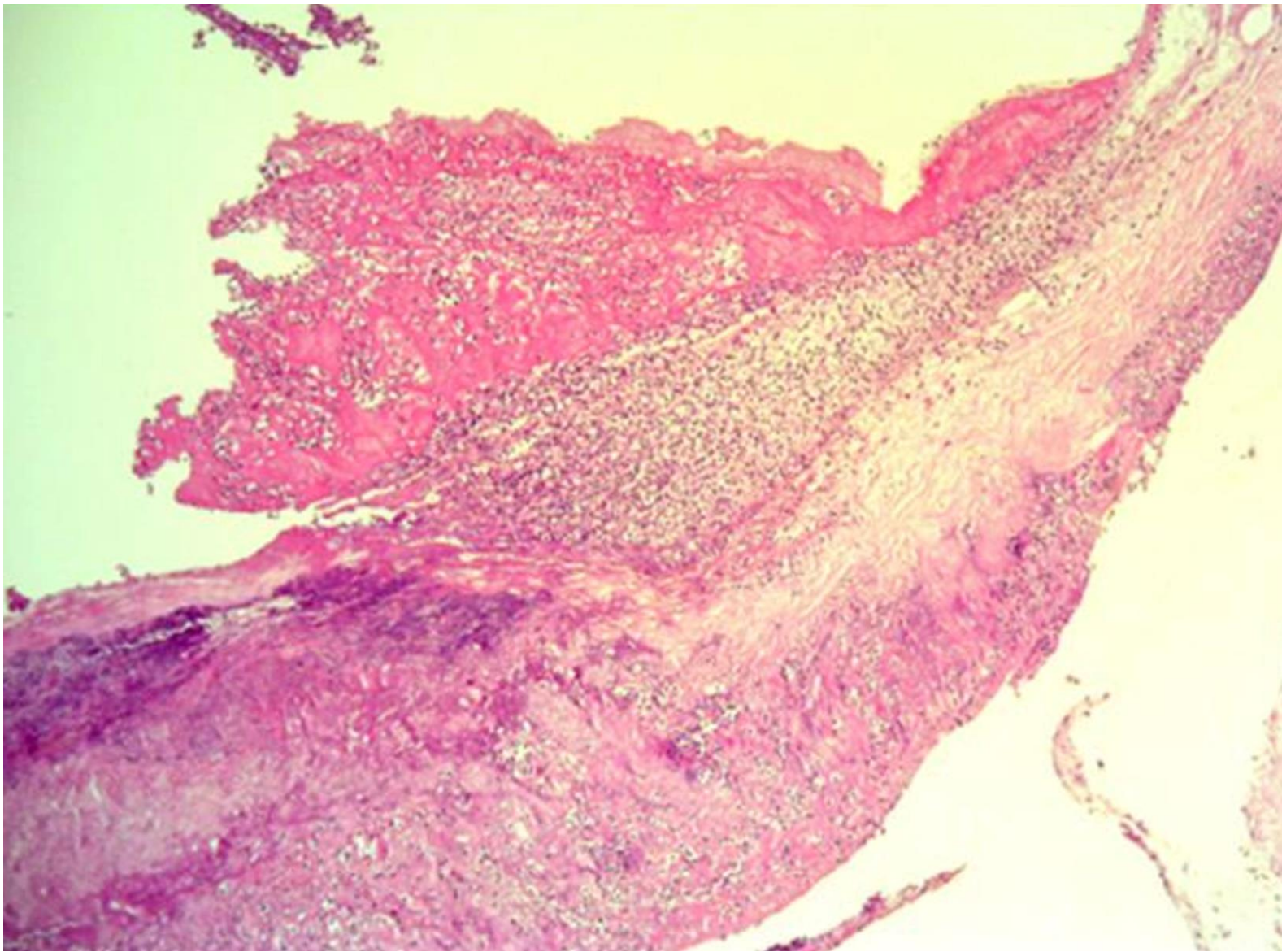

1

Polypous ulcerative endocarditis

2



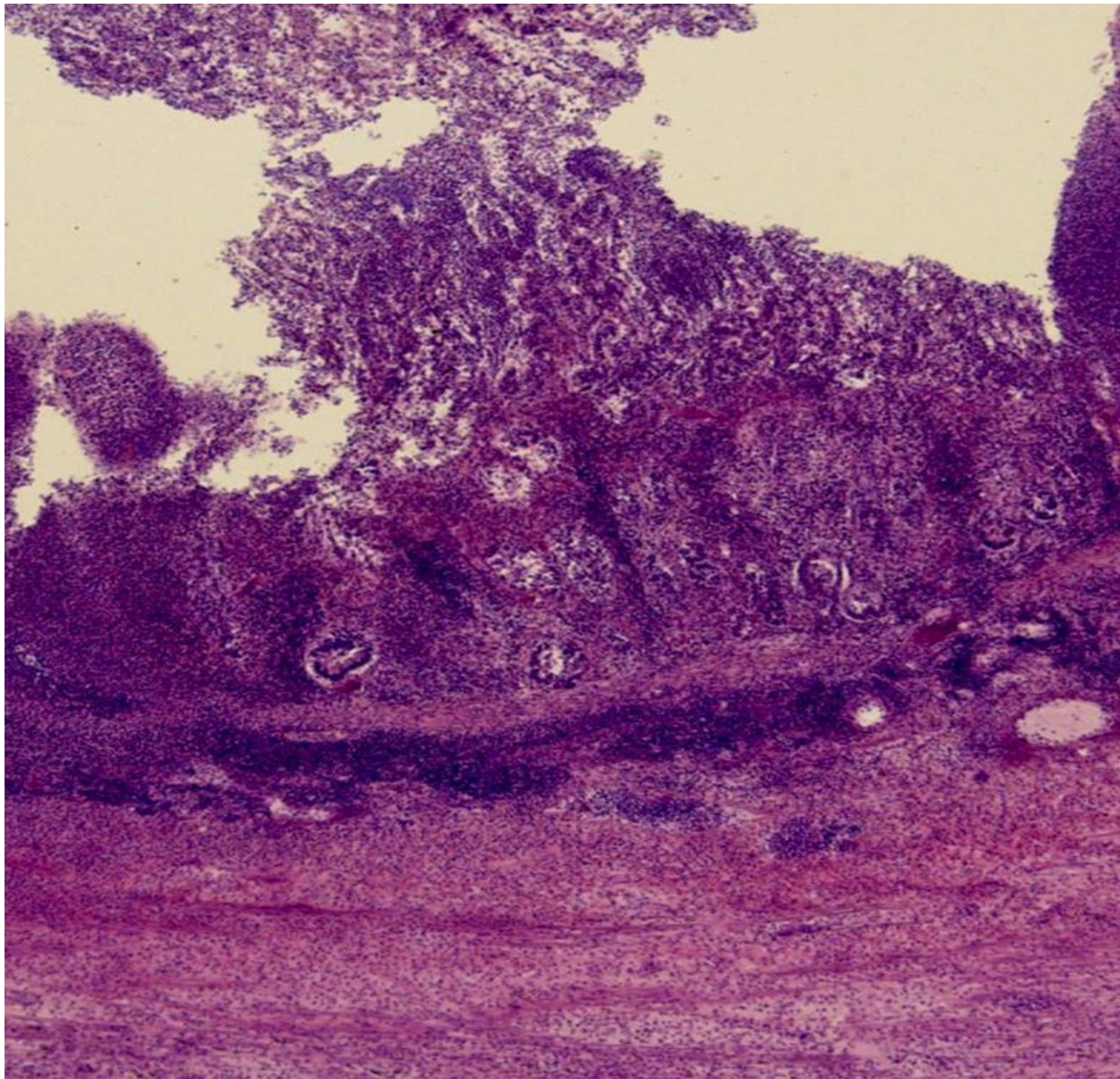

Phlegmonous ulcerous appendicitis



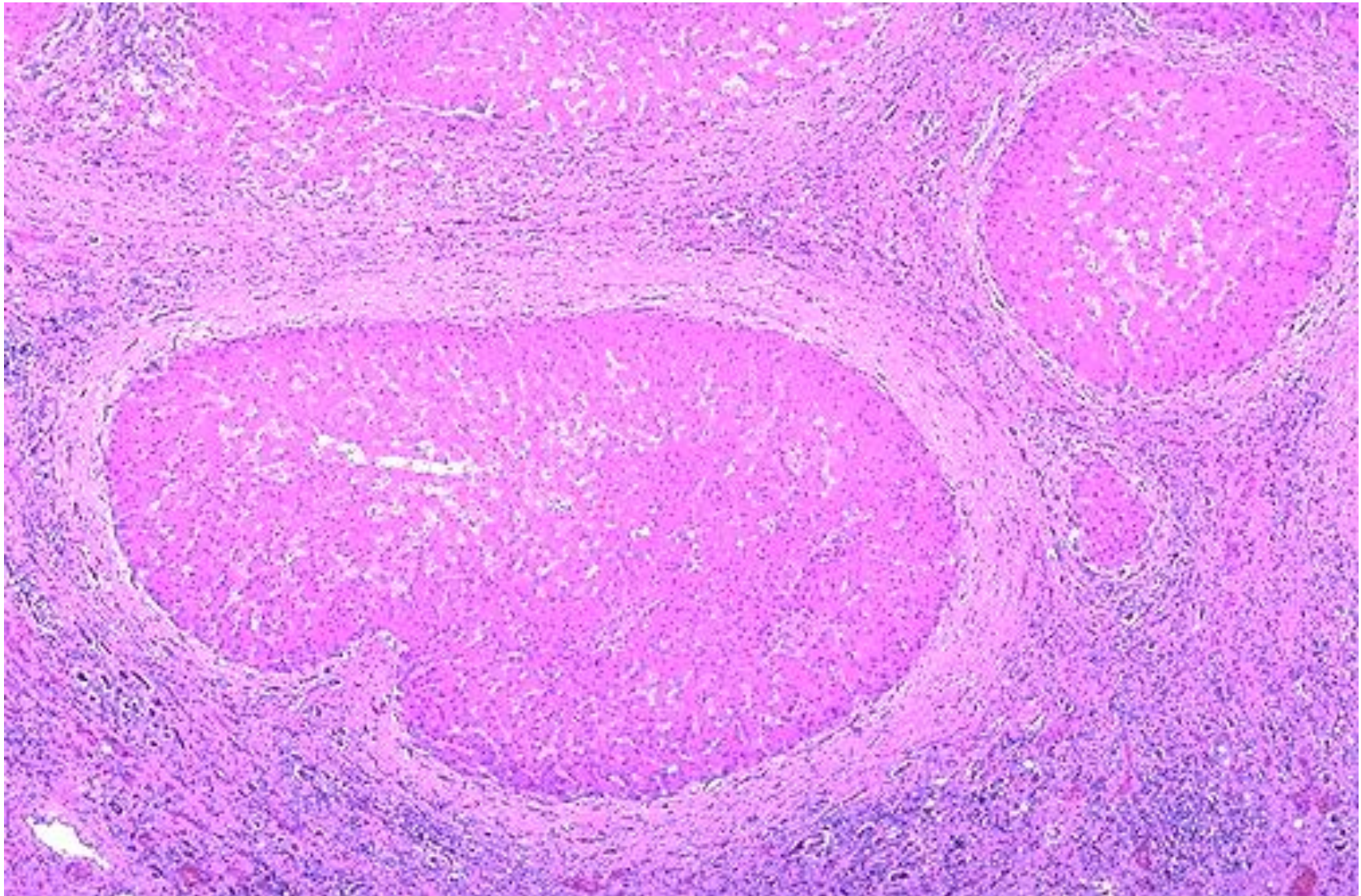

Portal cirrhosis of the liver



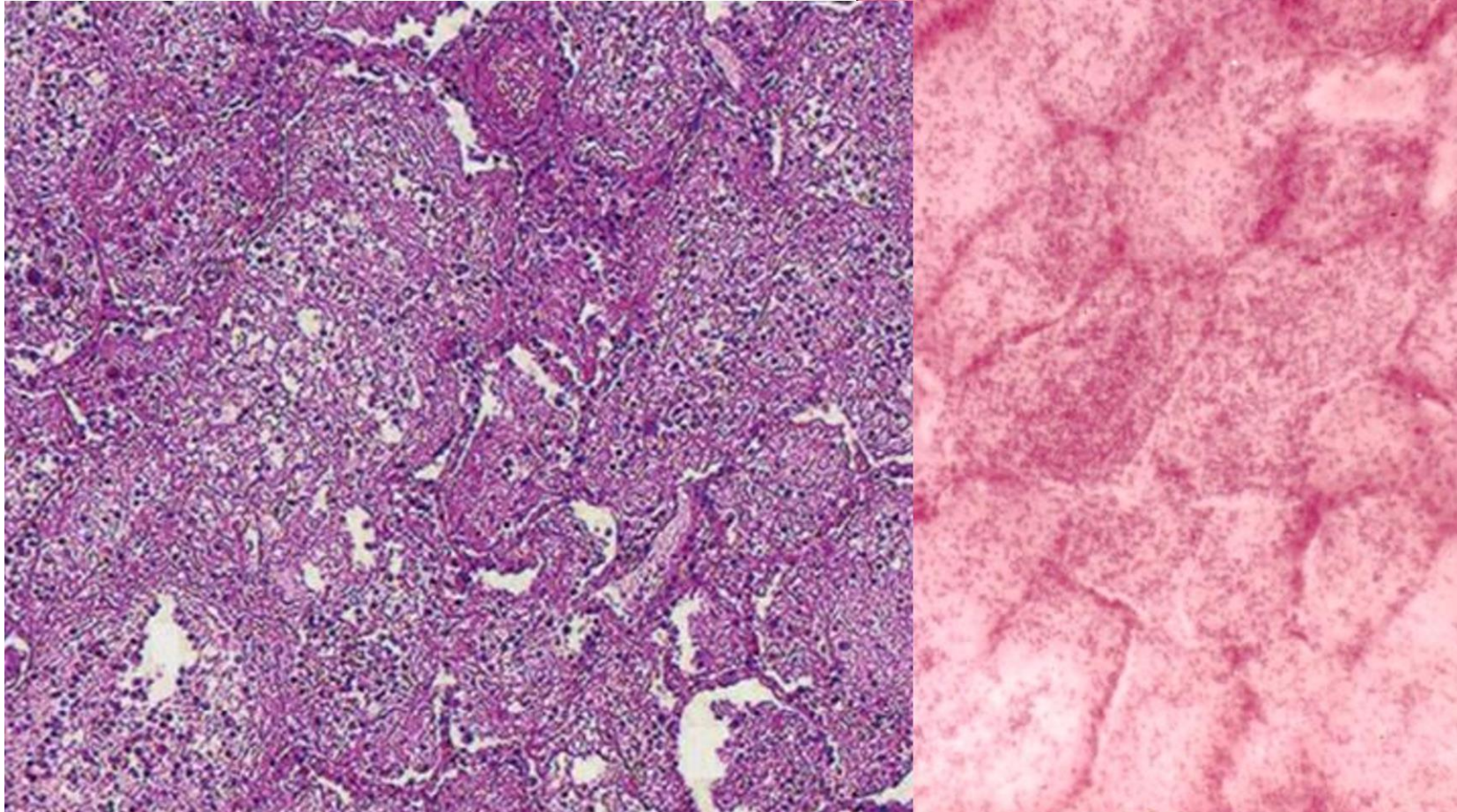

Croupous pneumonia



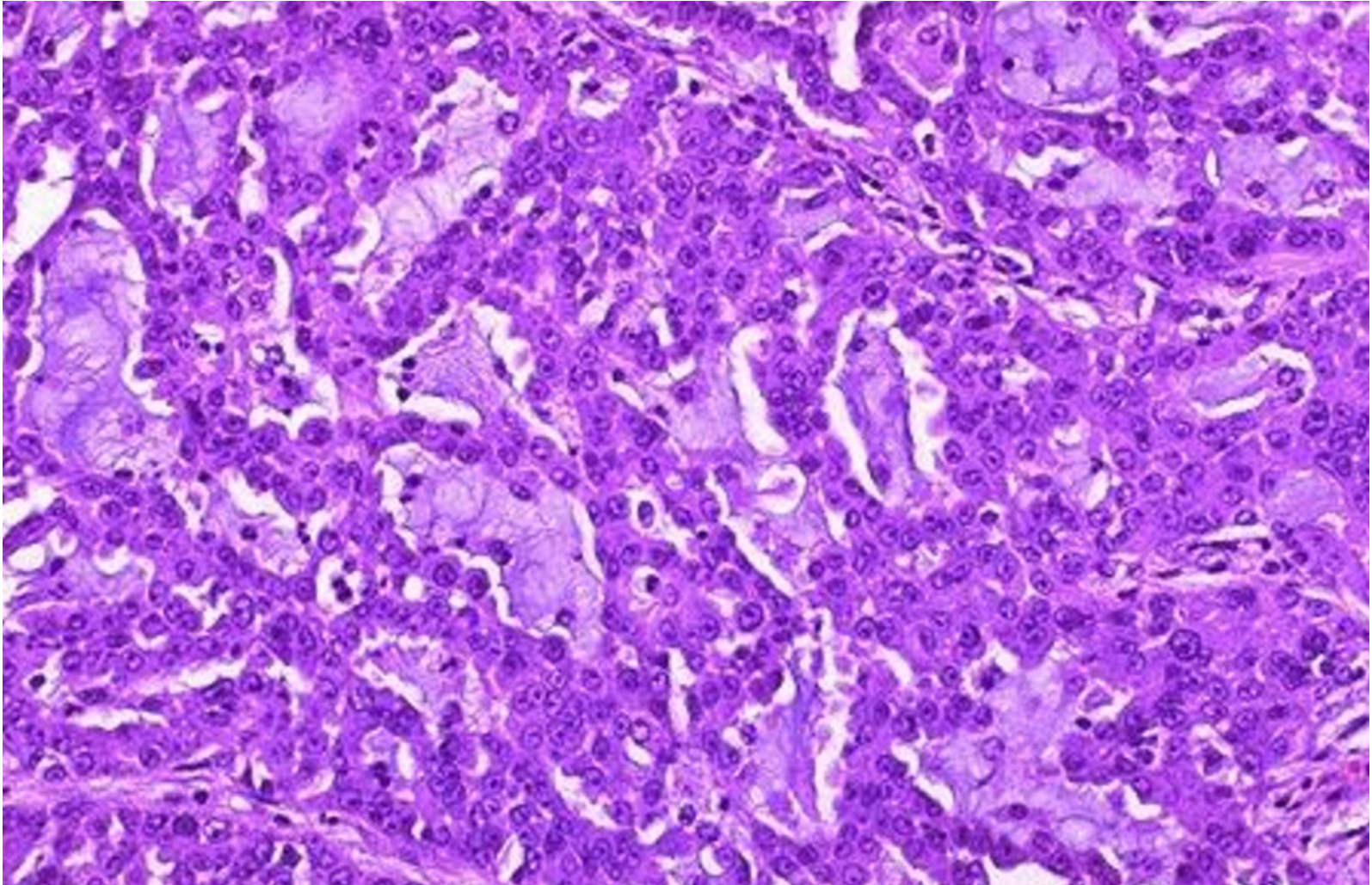

Adenocarcinoma of the colon



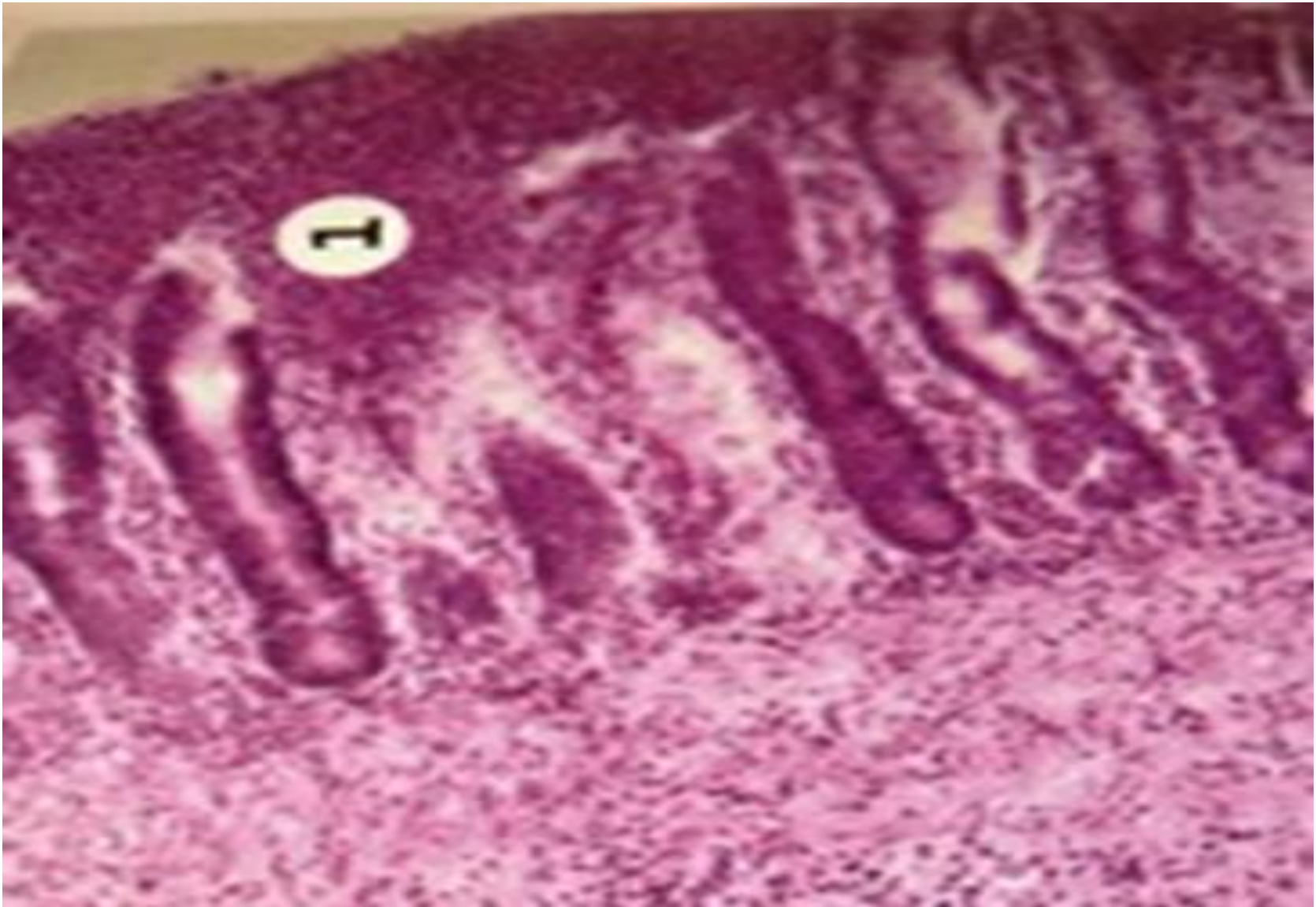

Fibrinous colitis in dysentery



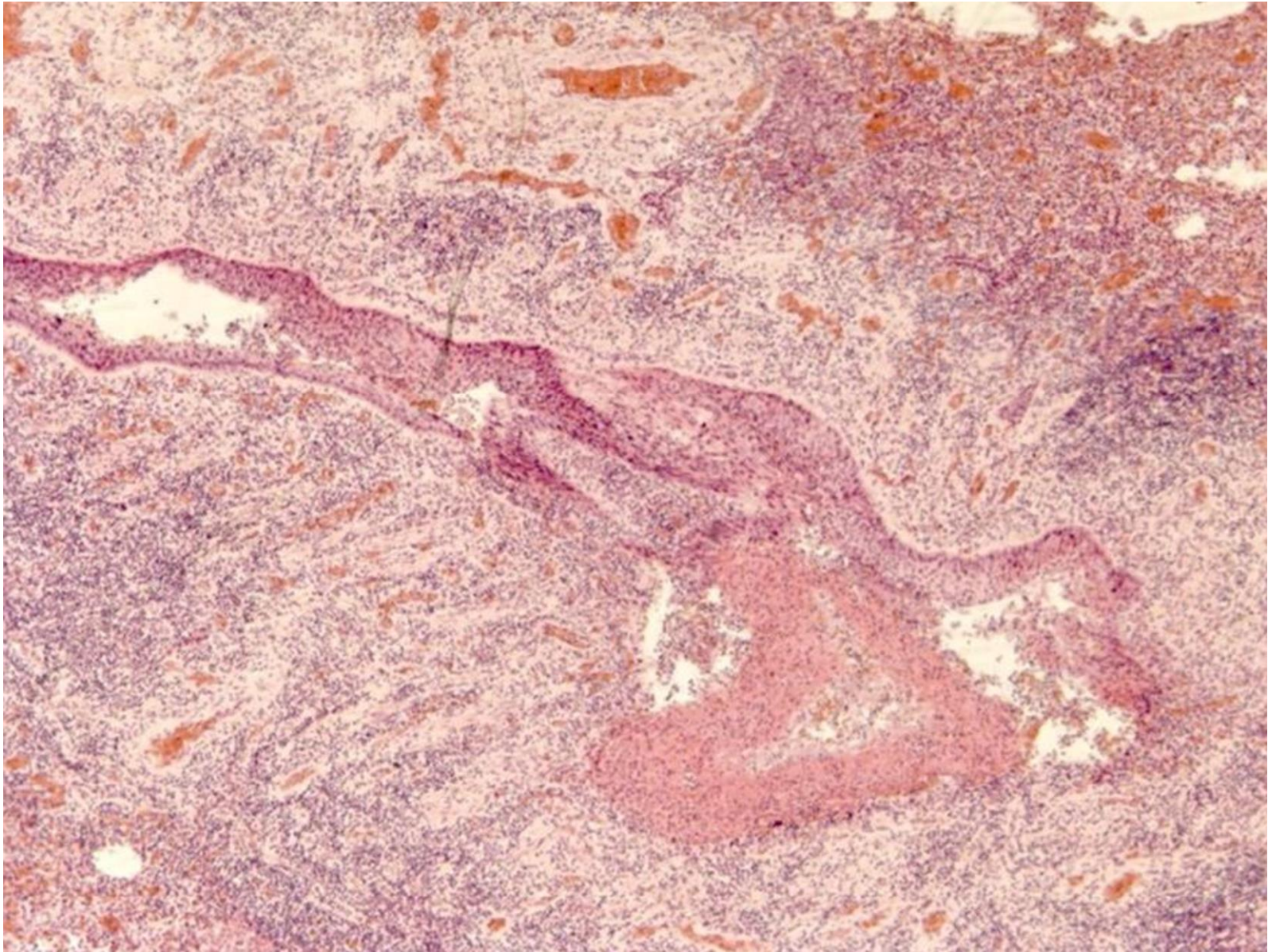

Chronic bronchitis with bronchiectasis



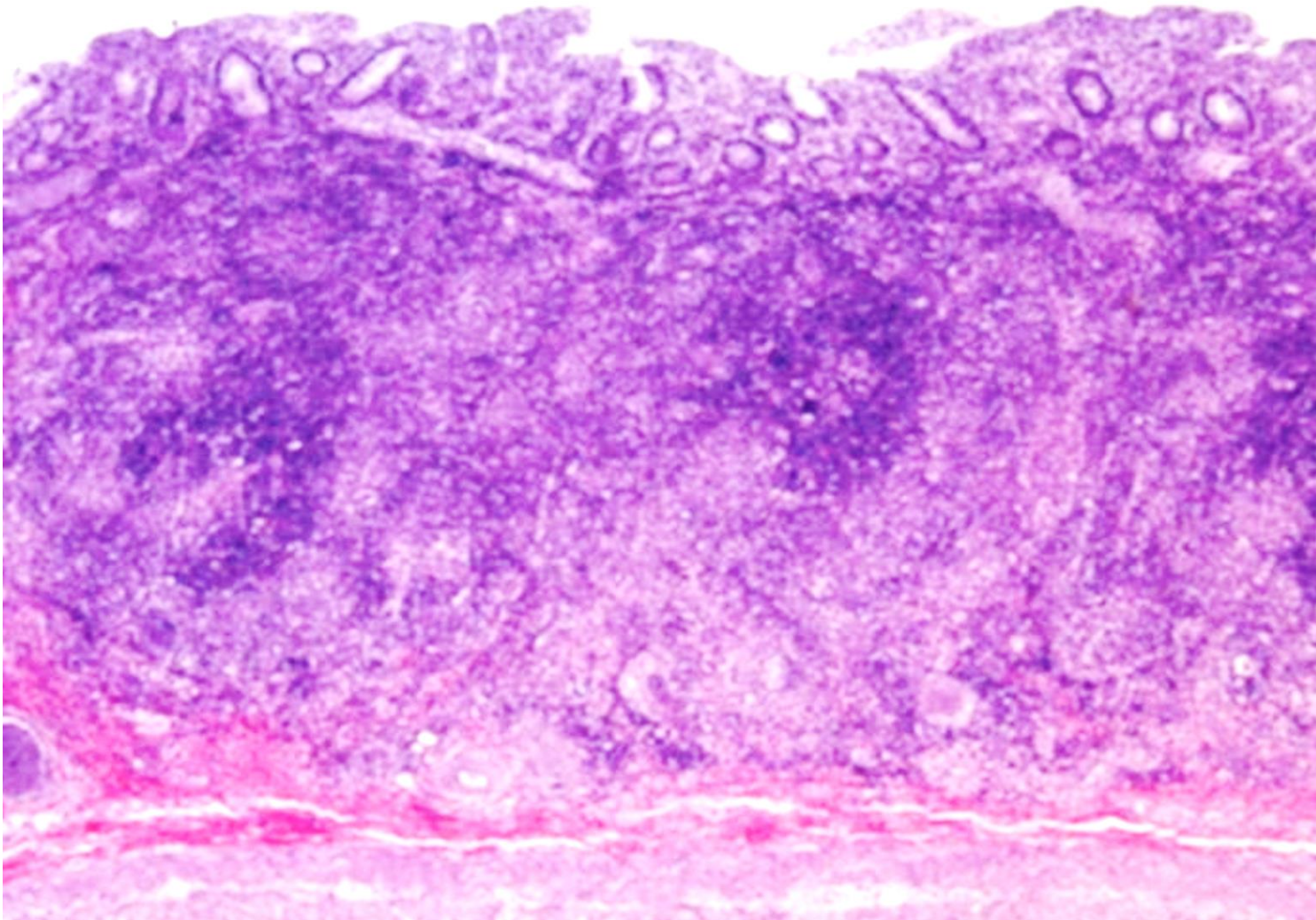

Brain-like swelling of Peyer's patches
with typhoid fever



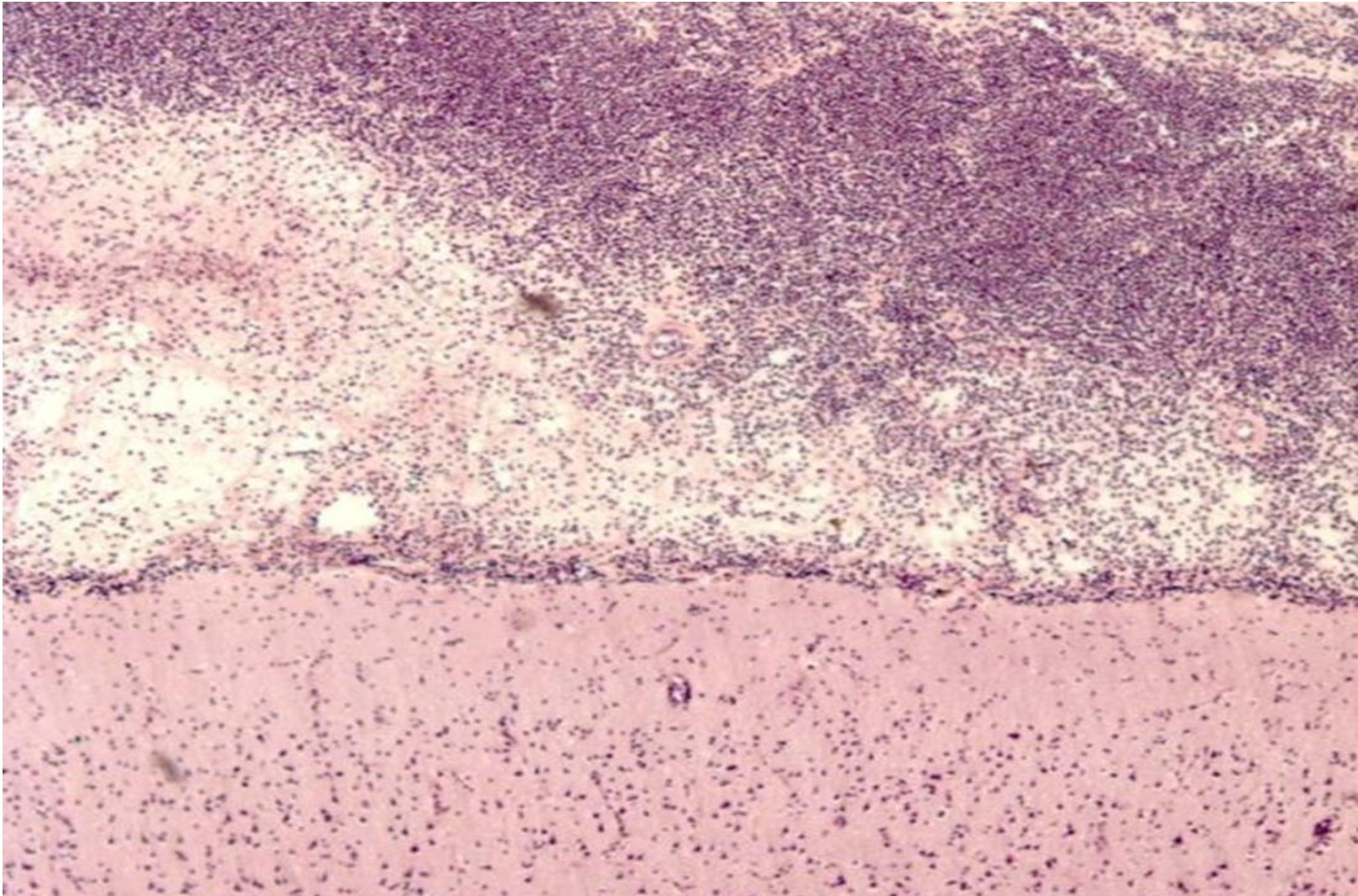

Purulent leptomeningitis



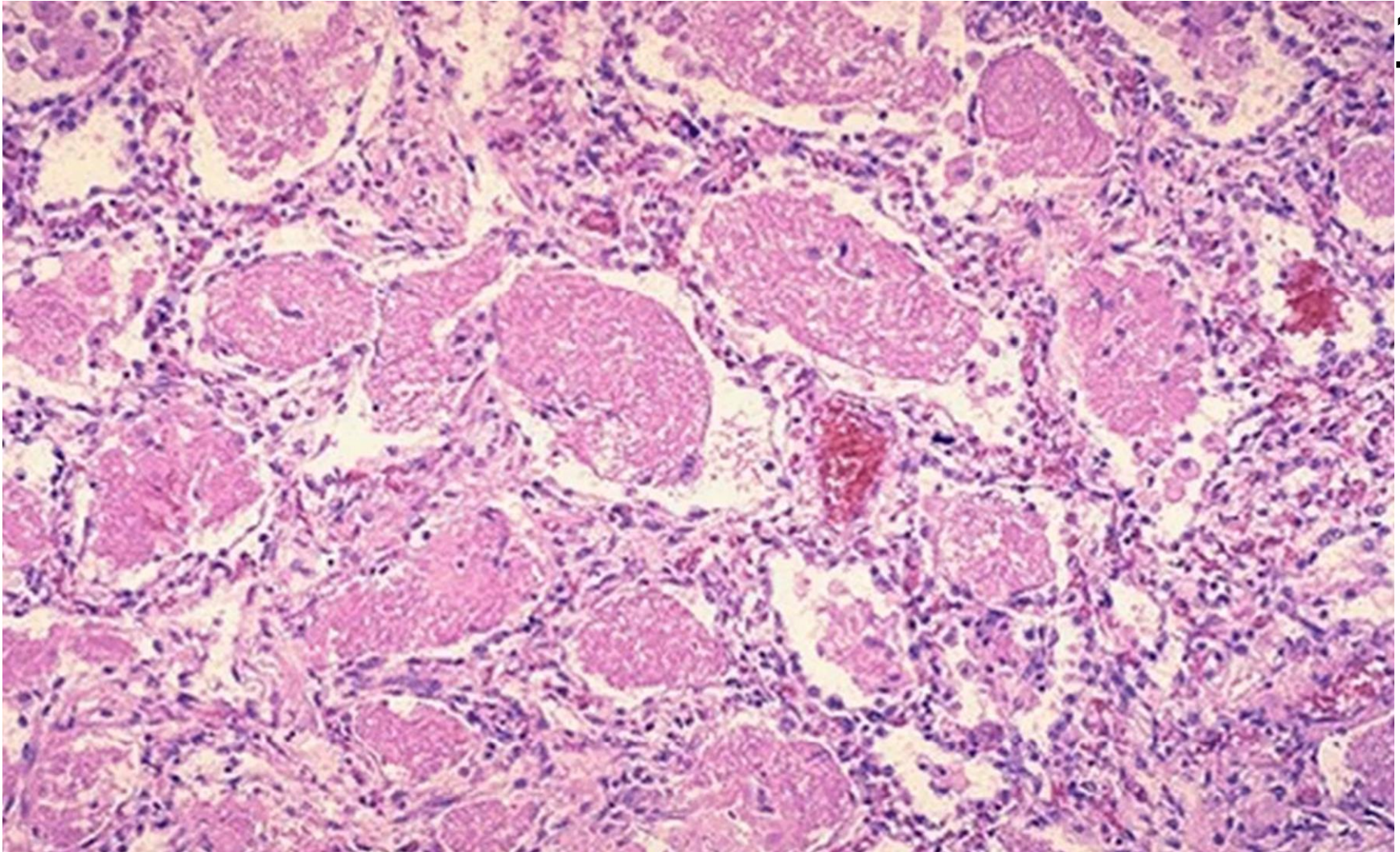

Pneumocystis pneumonia



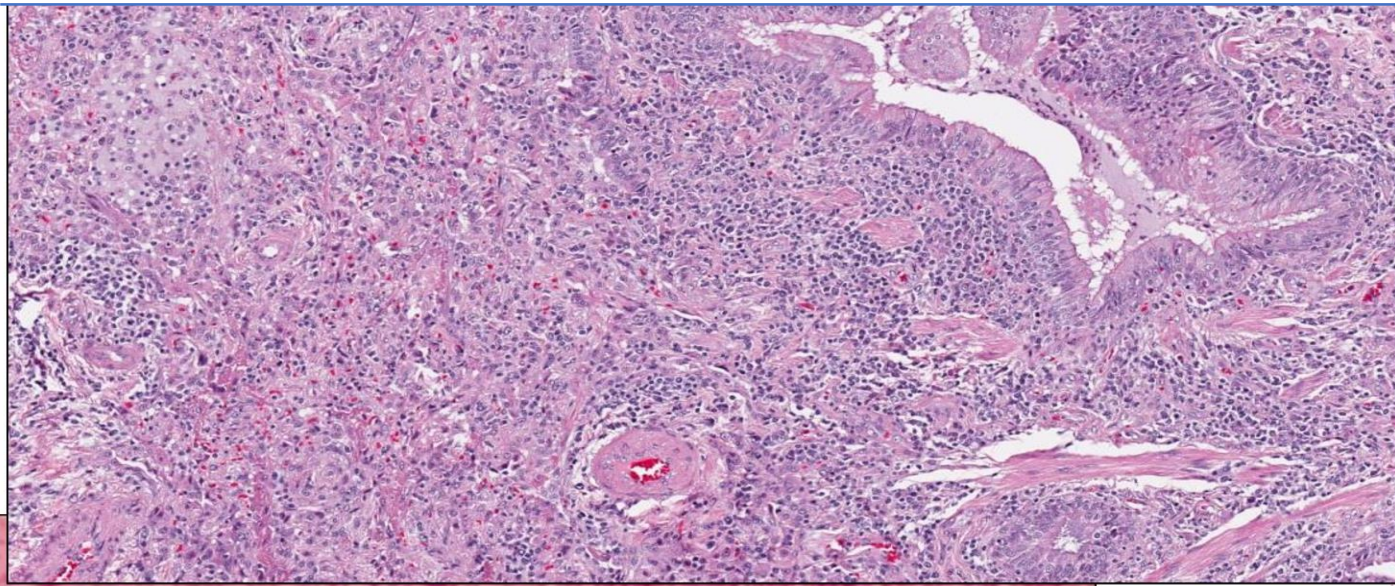

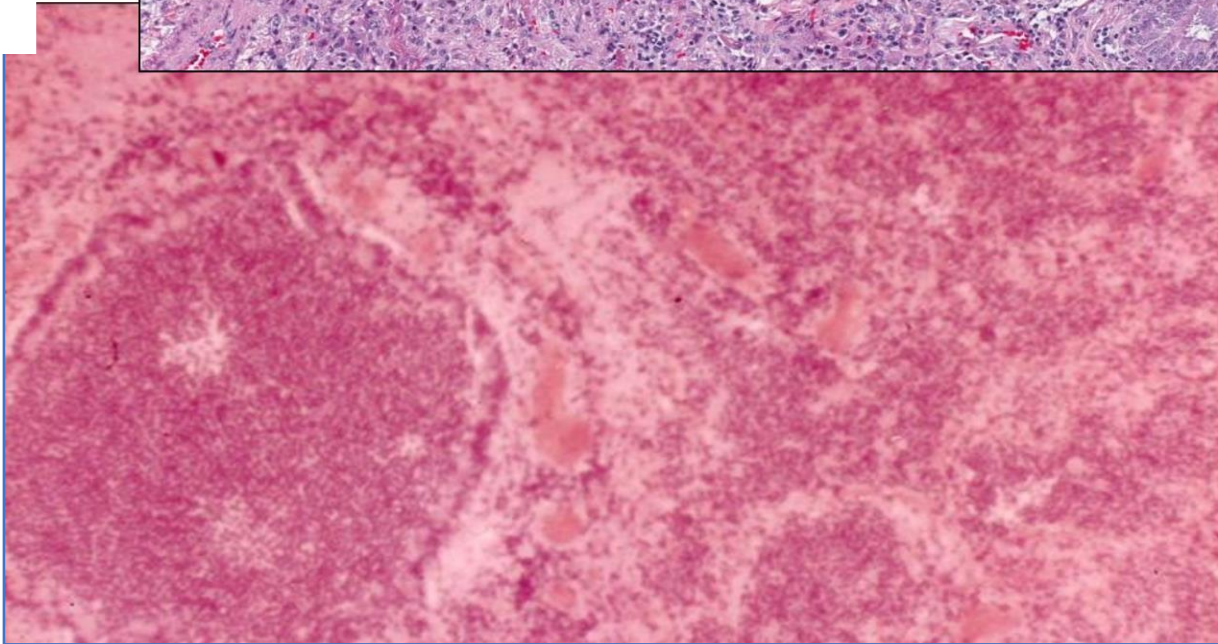

Bronchopneumonia



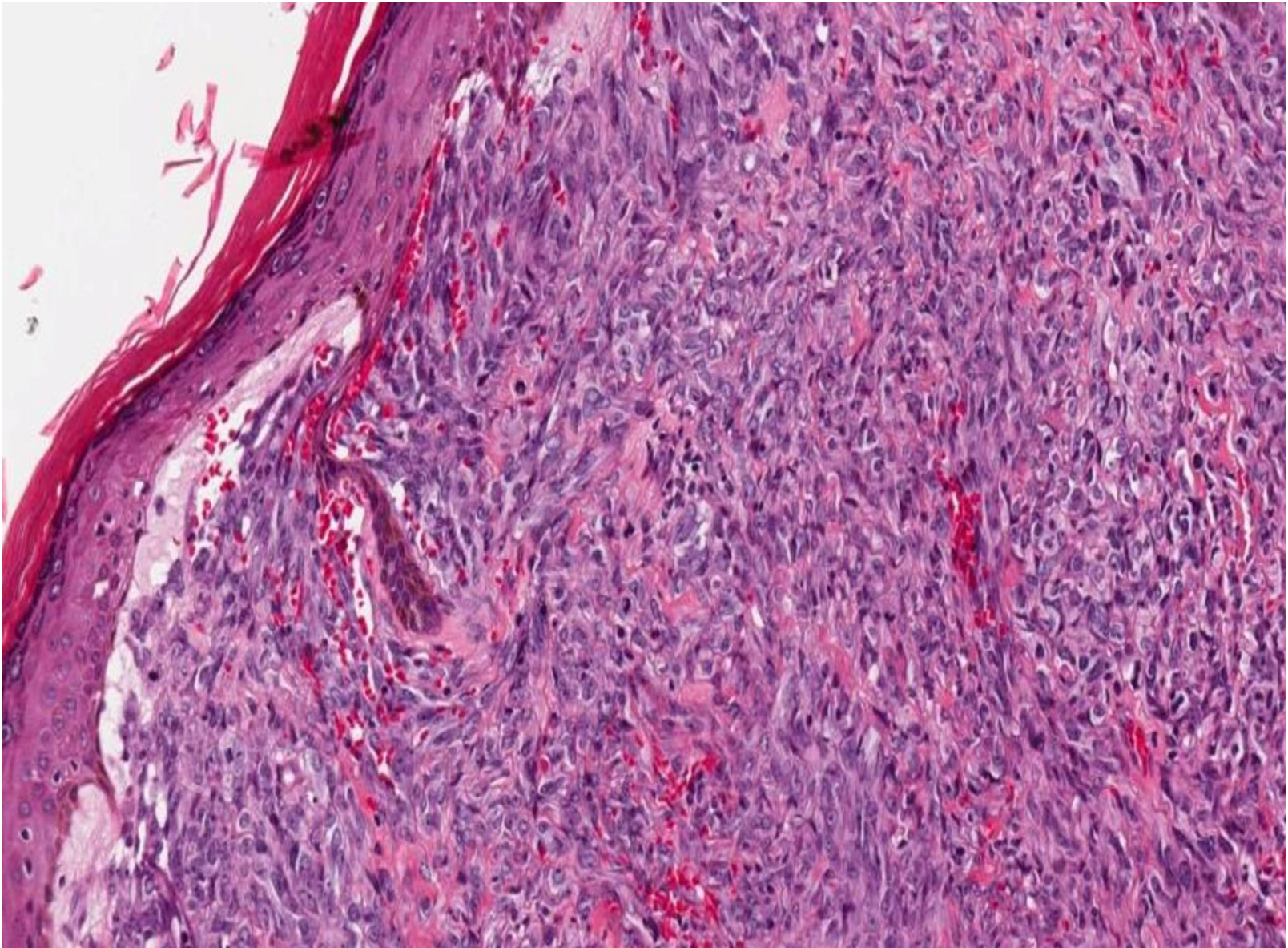

KAPOSI SARCOMA



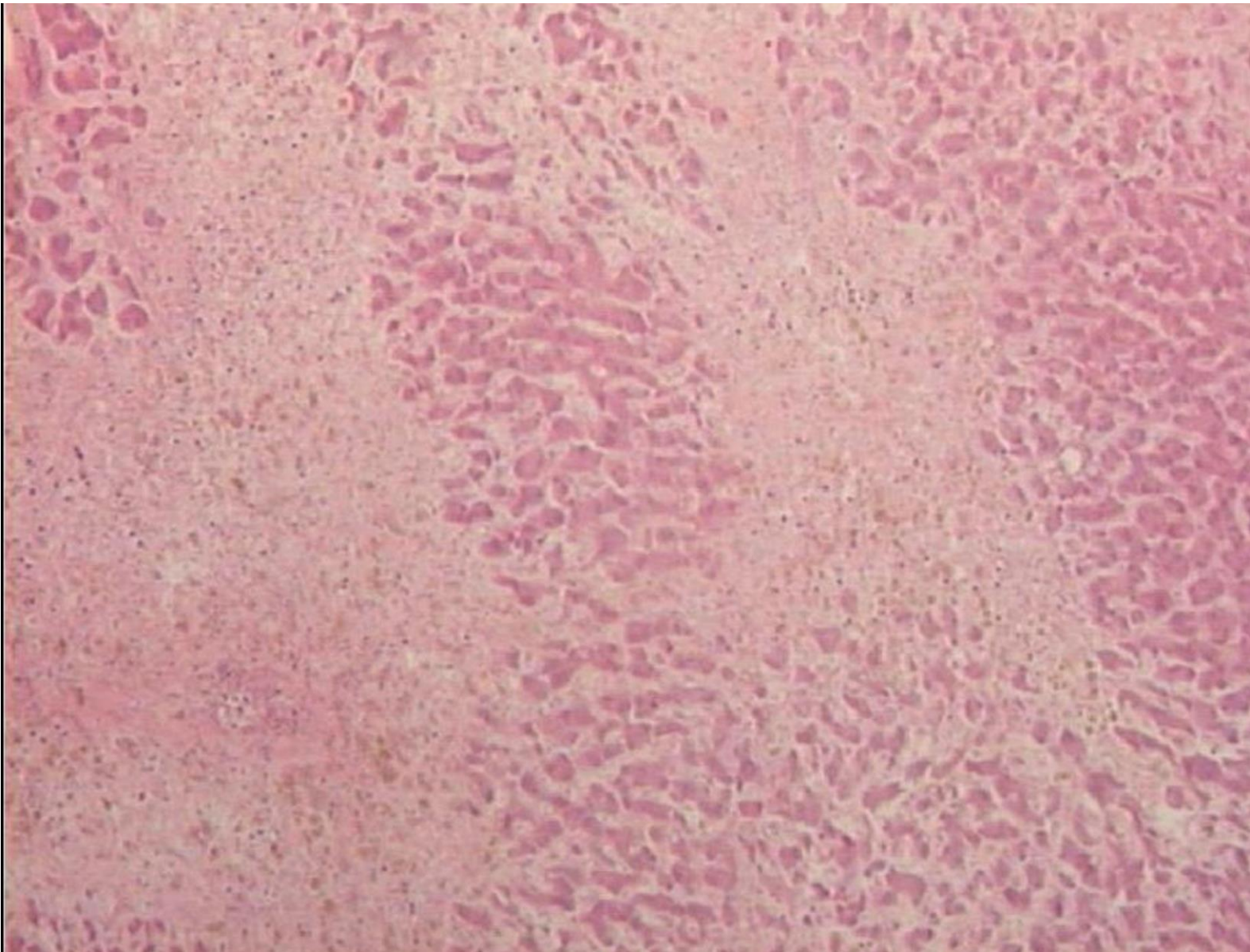

Massive necrosis of the liver



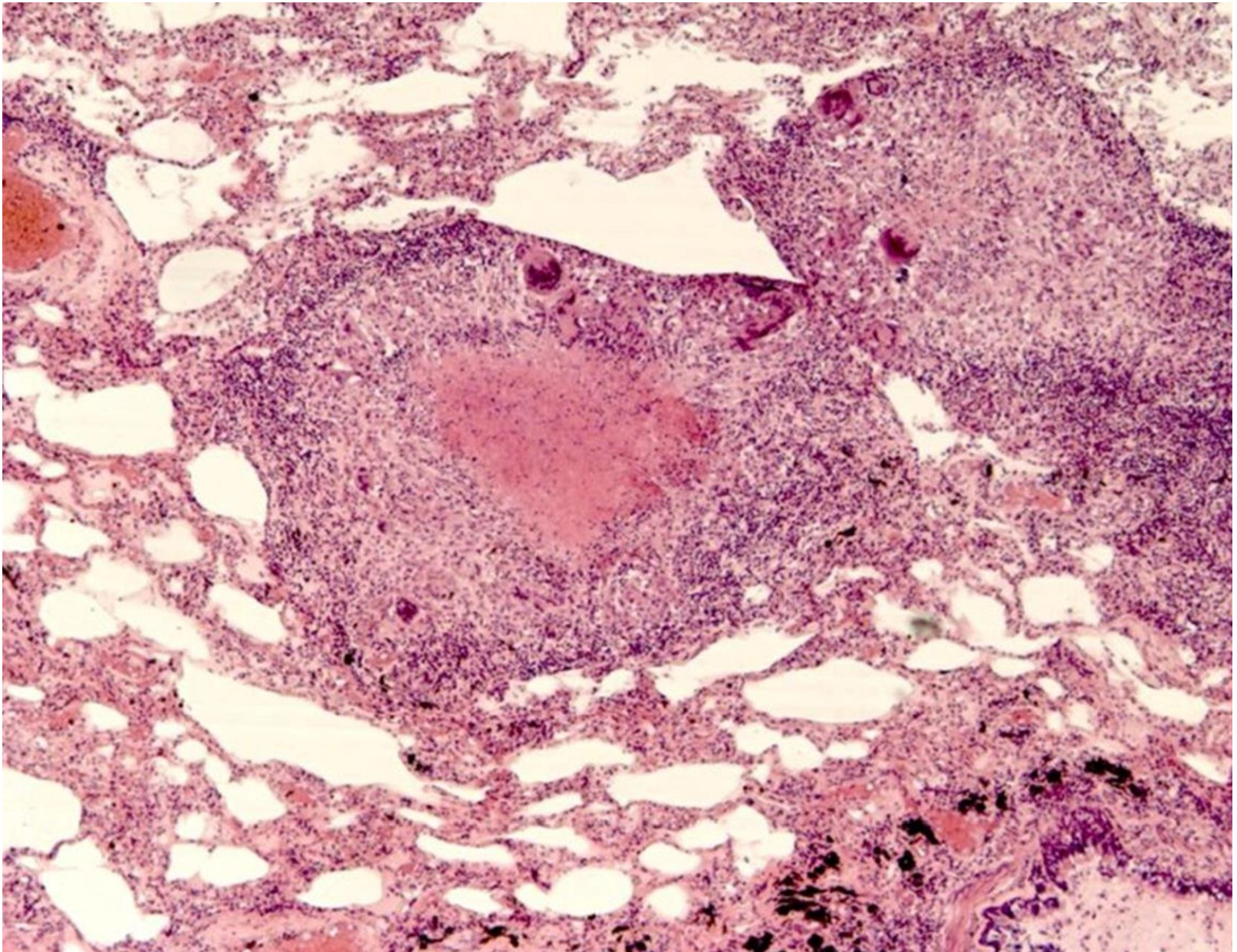

Miliary tuberculosis of the lung



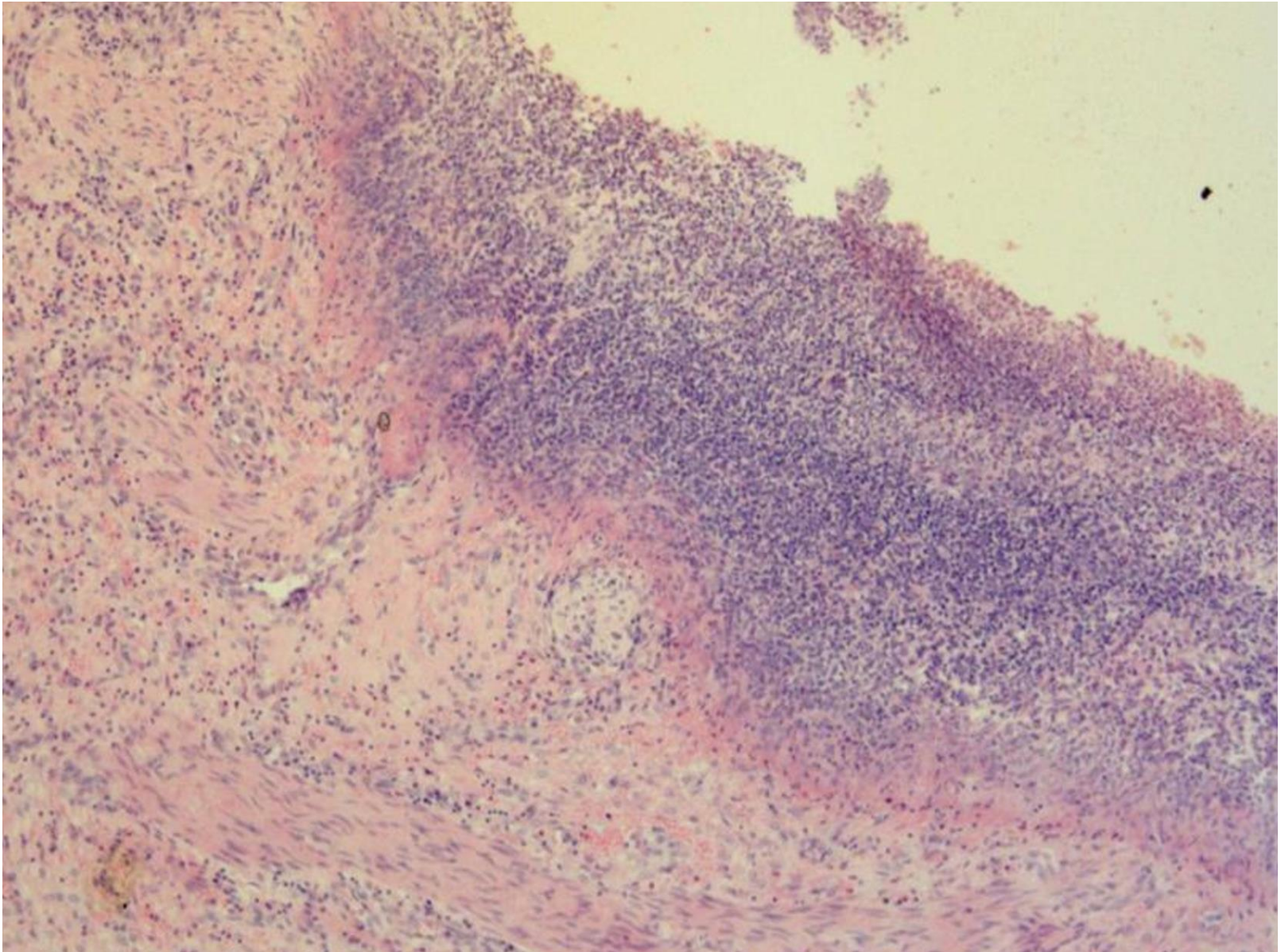

Chronic gastric ulcer (bottom)



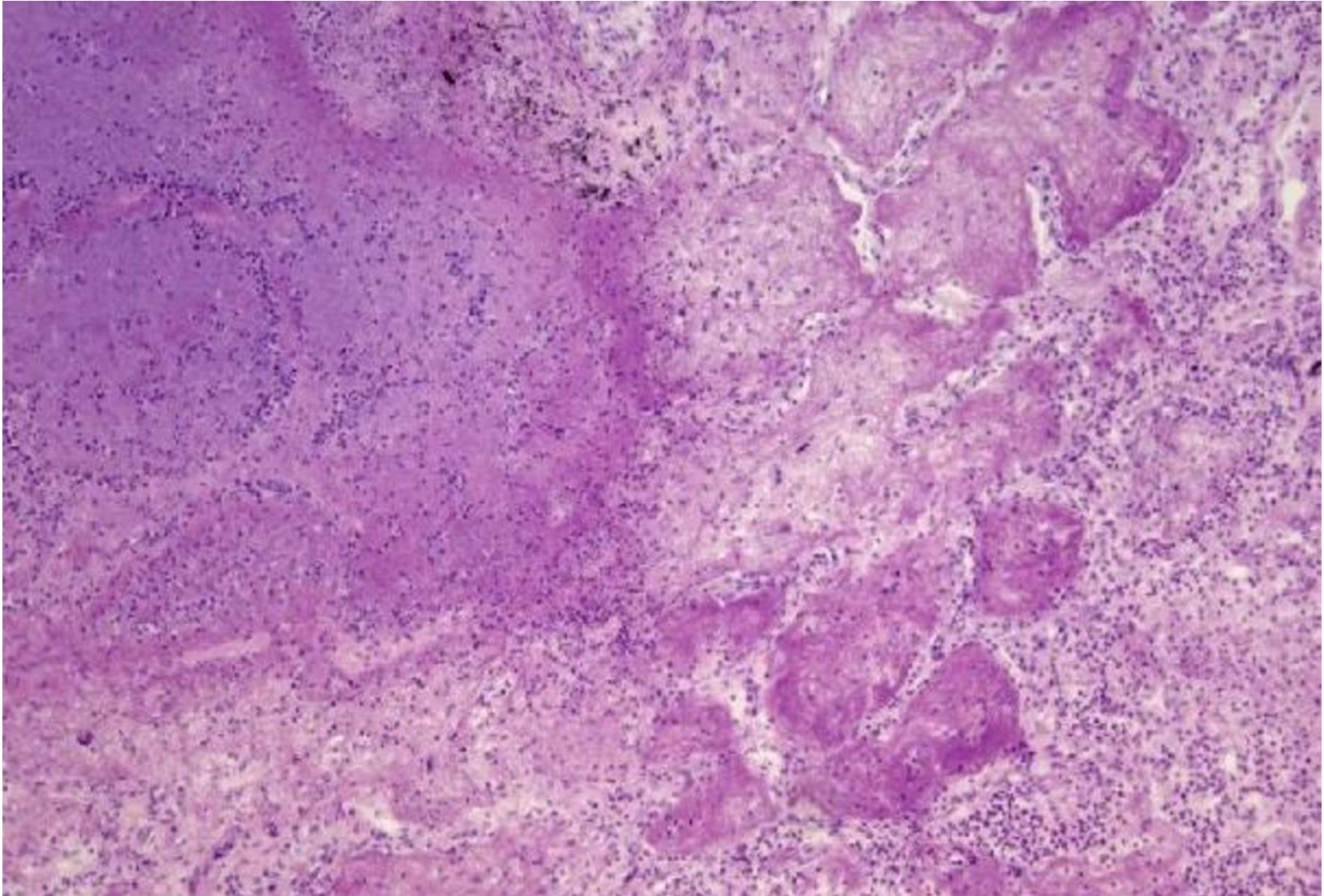

Caseous pneumonia