Macroscopic
preparations for midterm
control in section 2



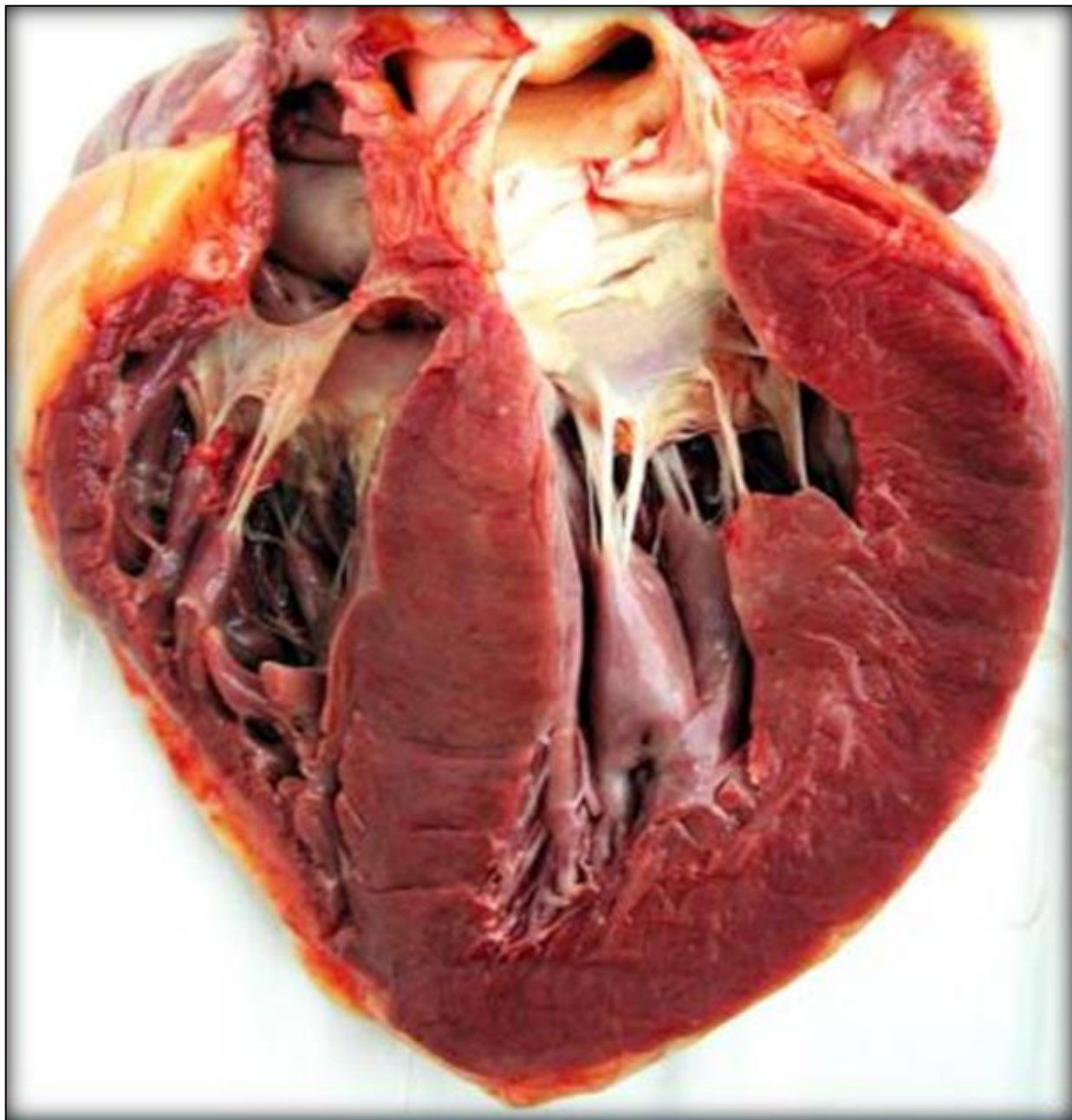

Myocardial hypertrophy of the left ventricle

2



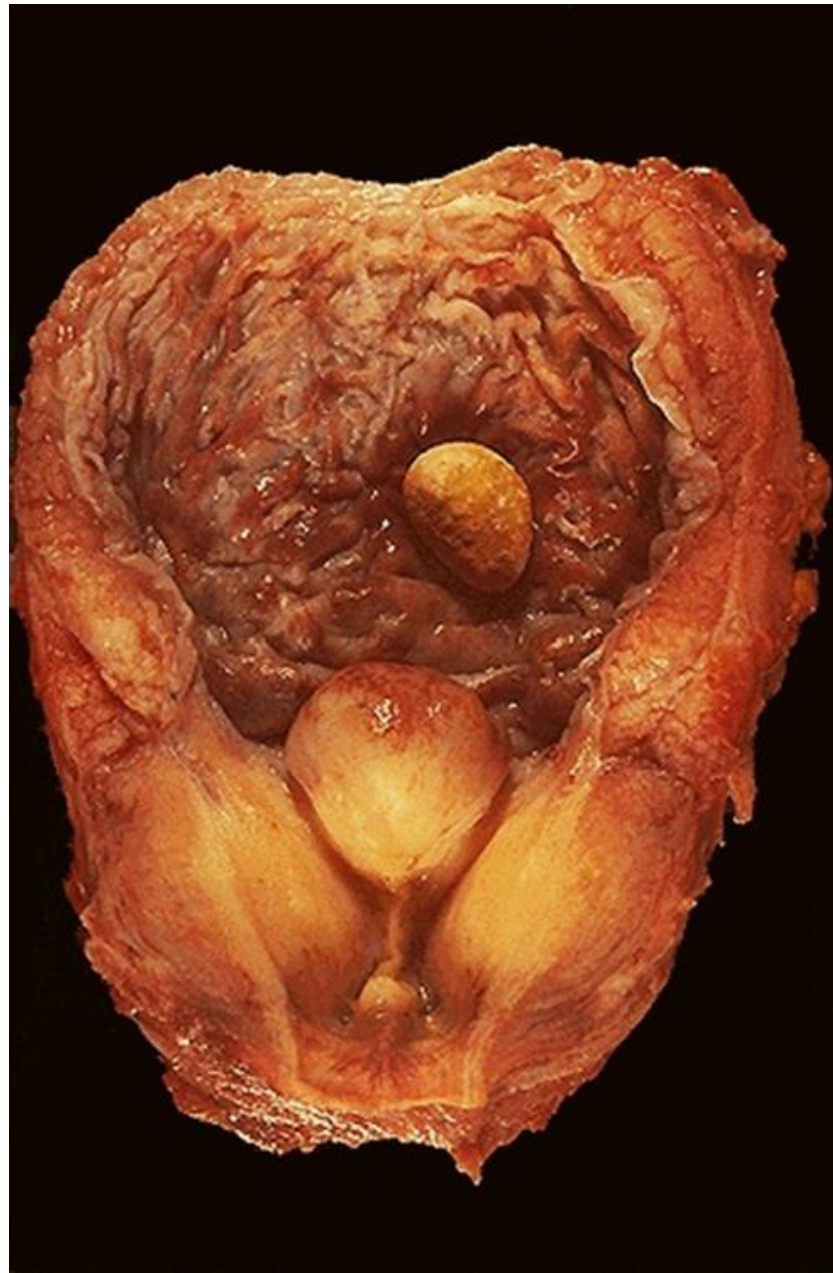

Nodular prostatic hyperplasia with hypertrophy of the bladder wall

3



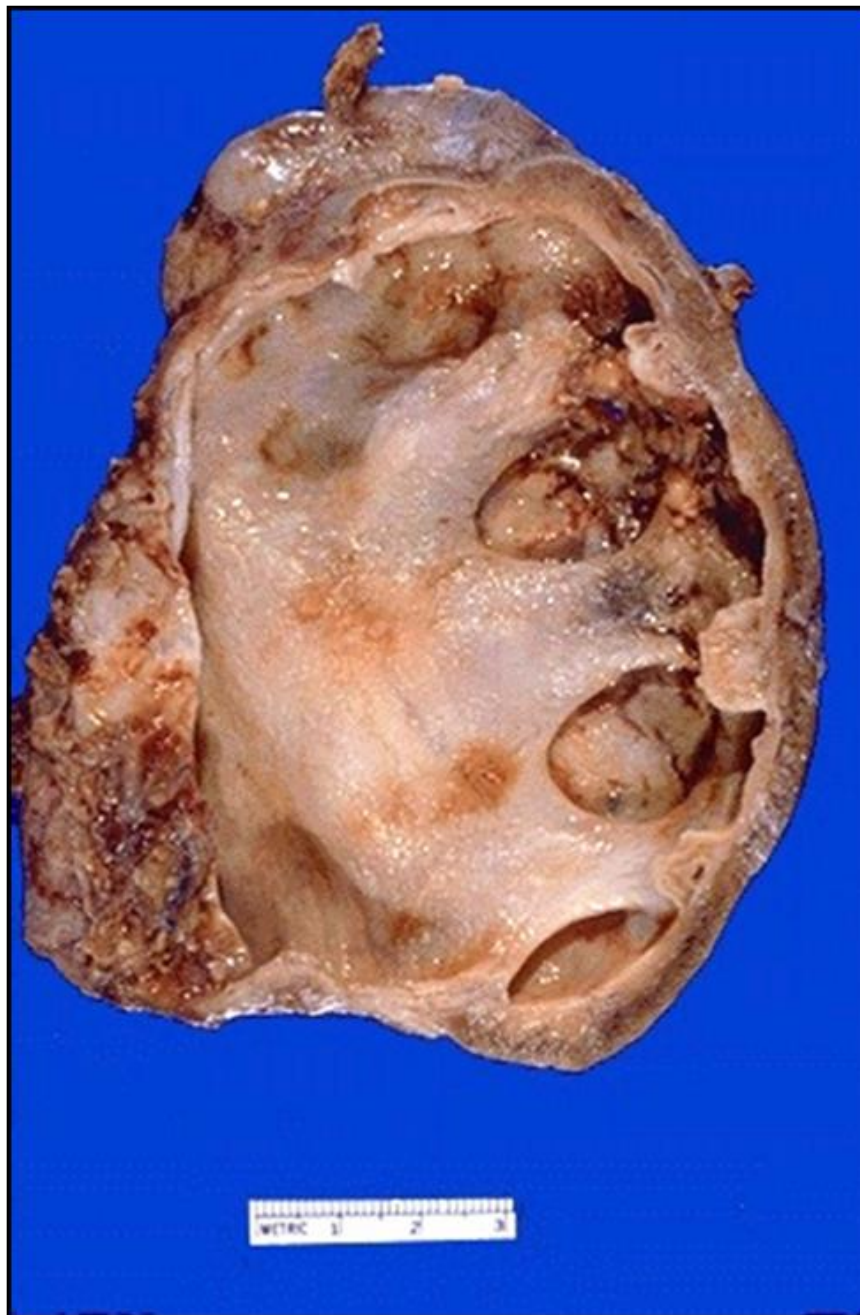

Hydronephrosis



Liver abscess



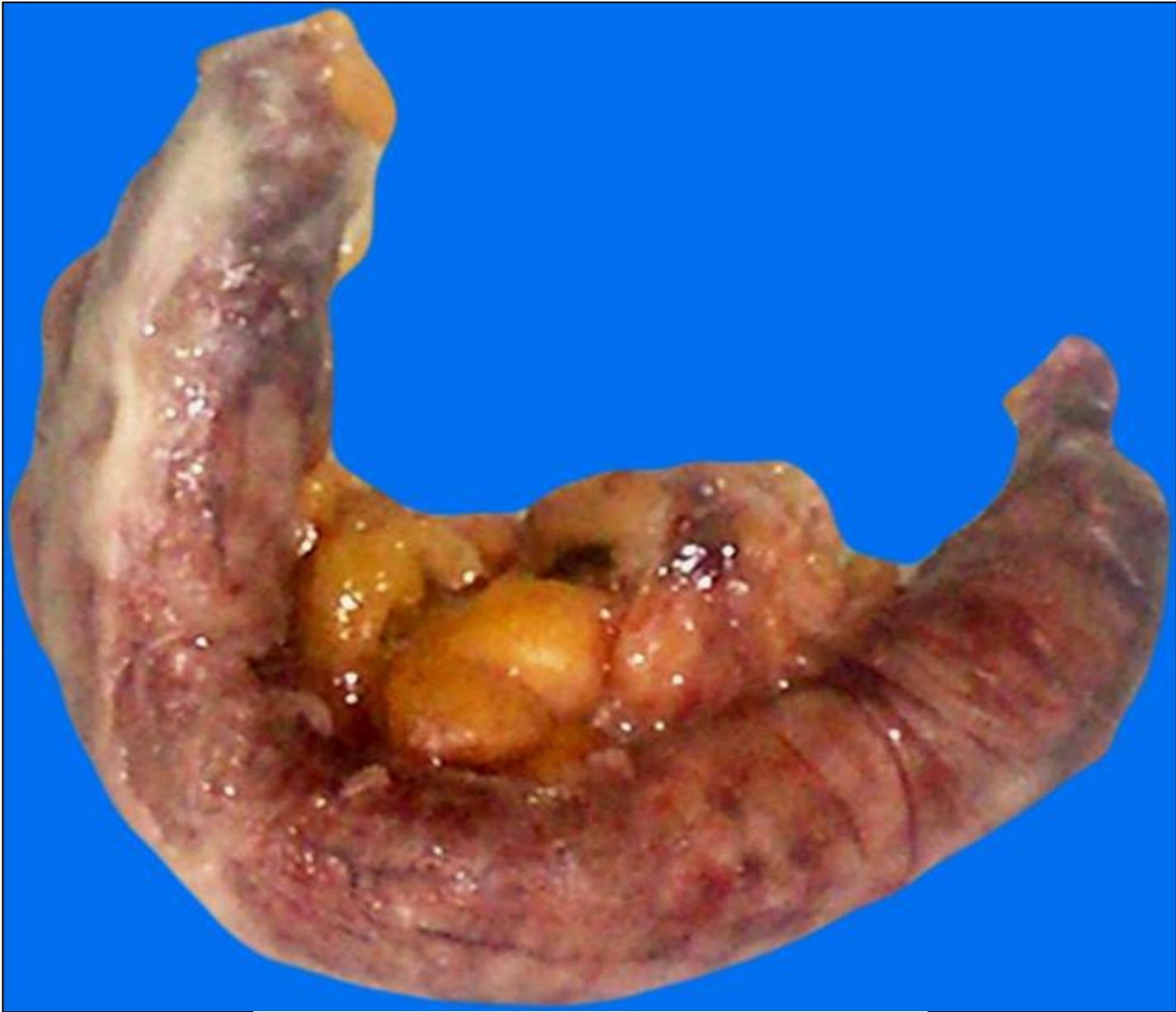

Phlegmonous appendicitis



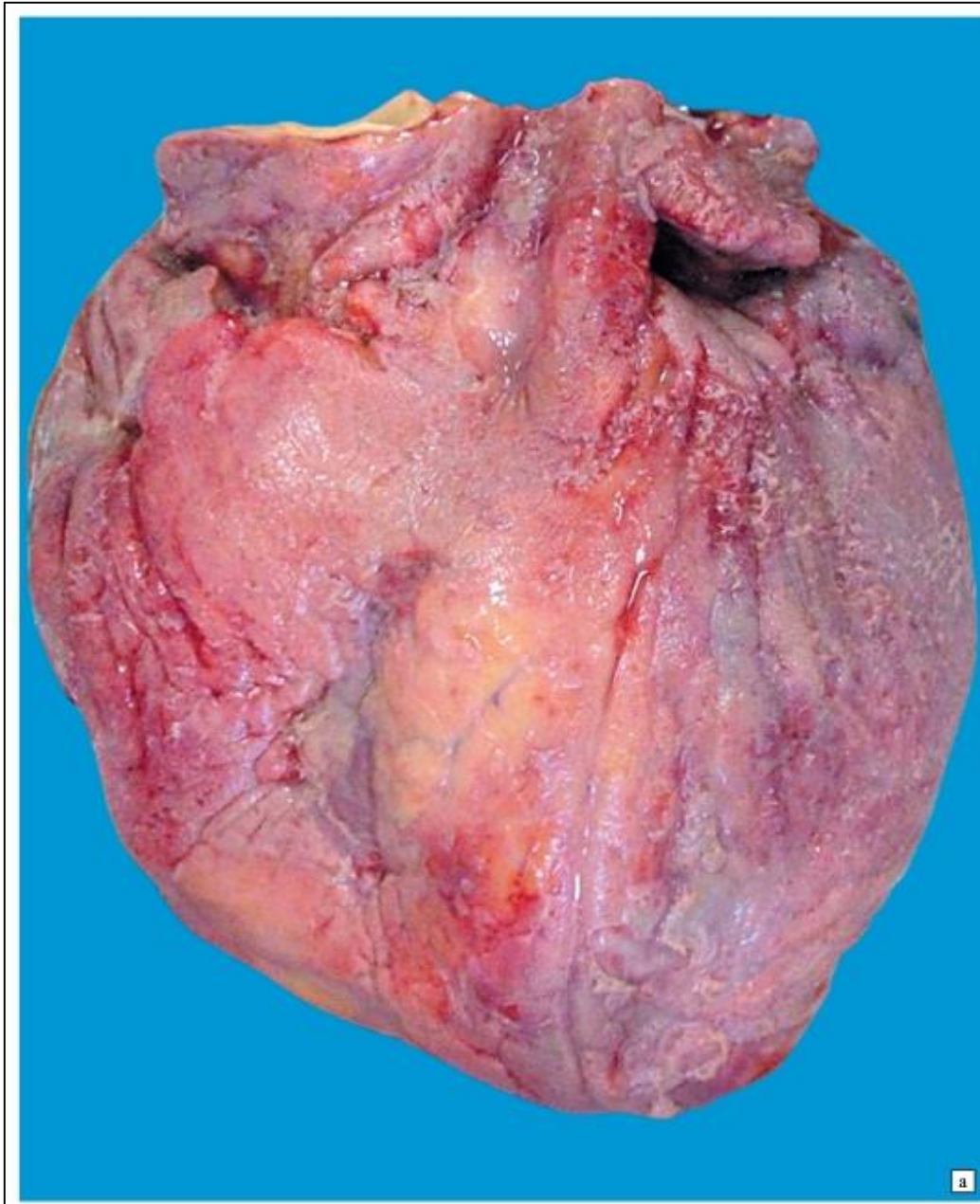

Fibrinous pericarditis



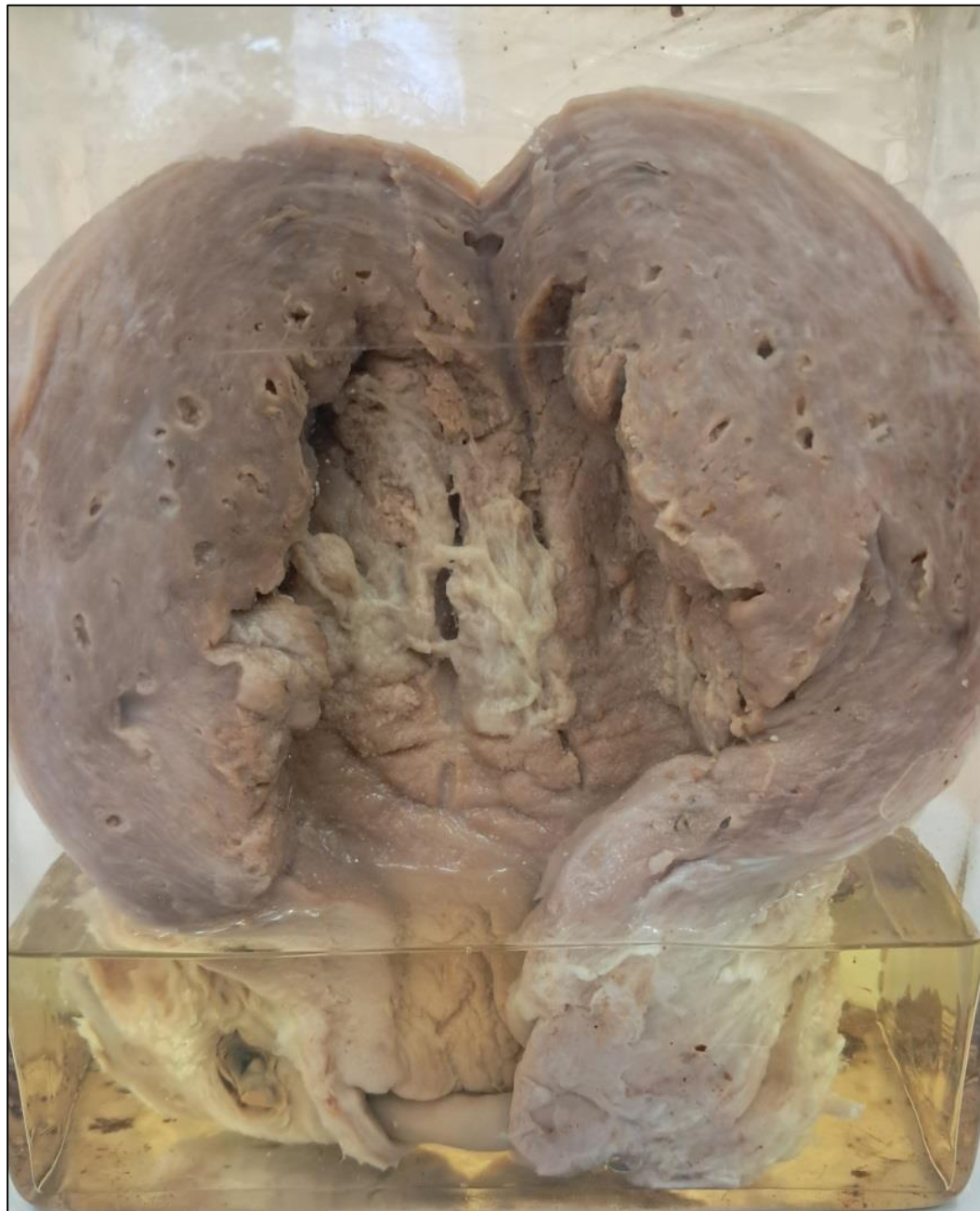

Purulent endometritis



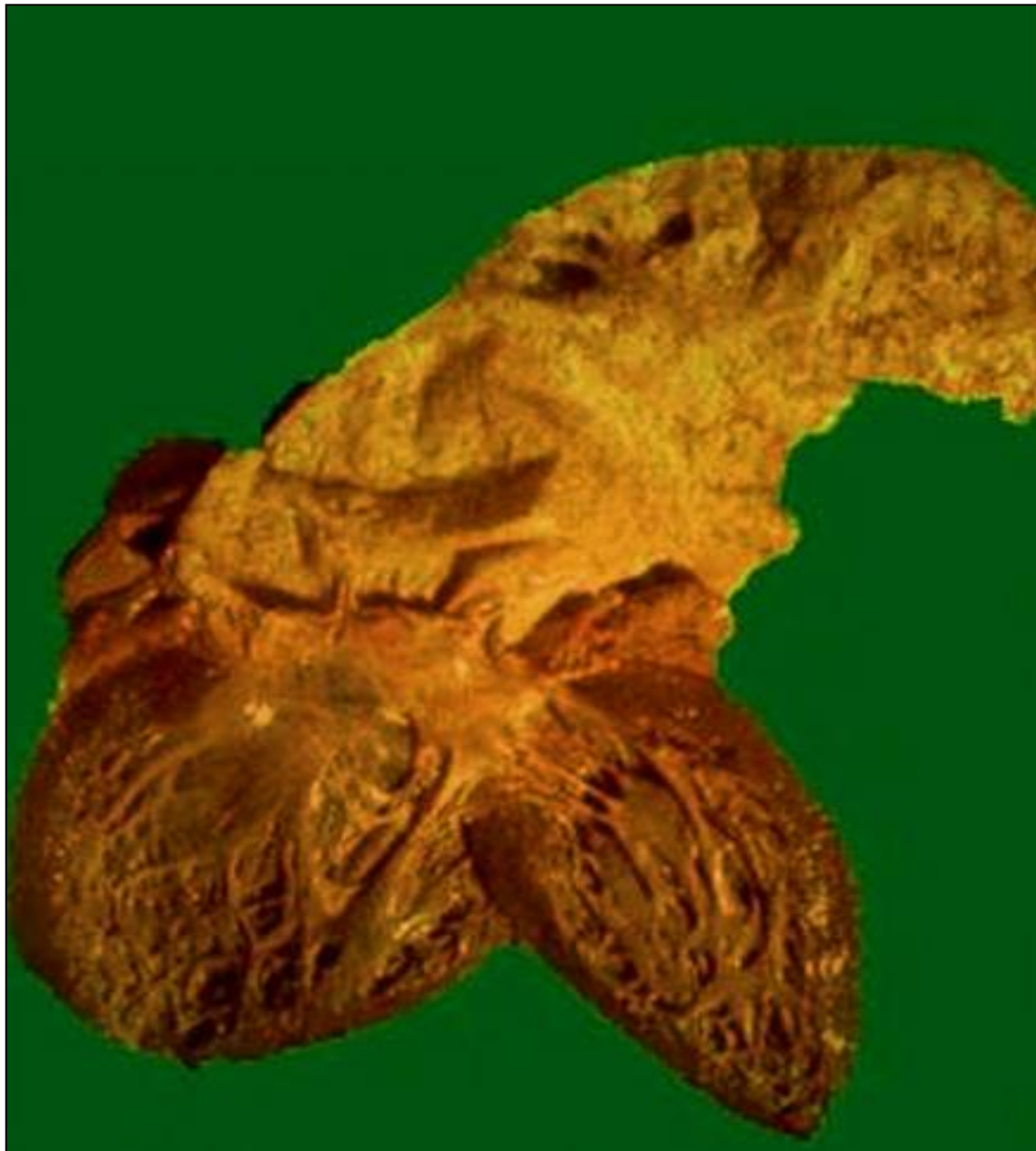

Syphilitic mesaortitis



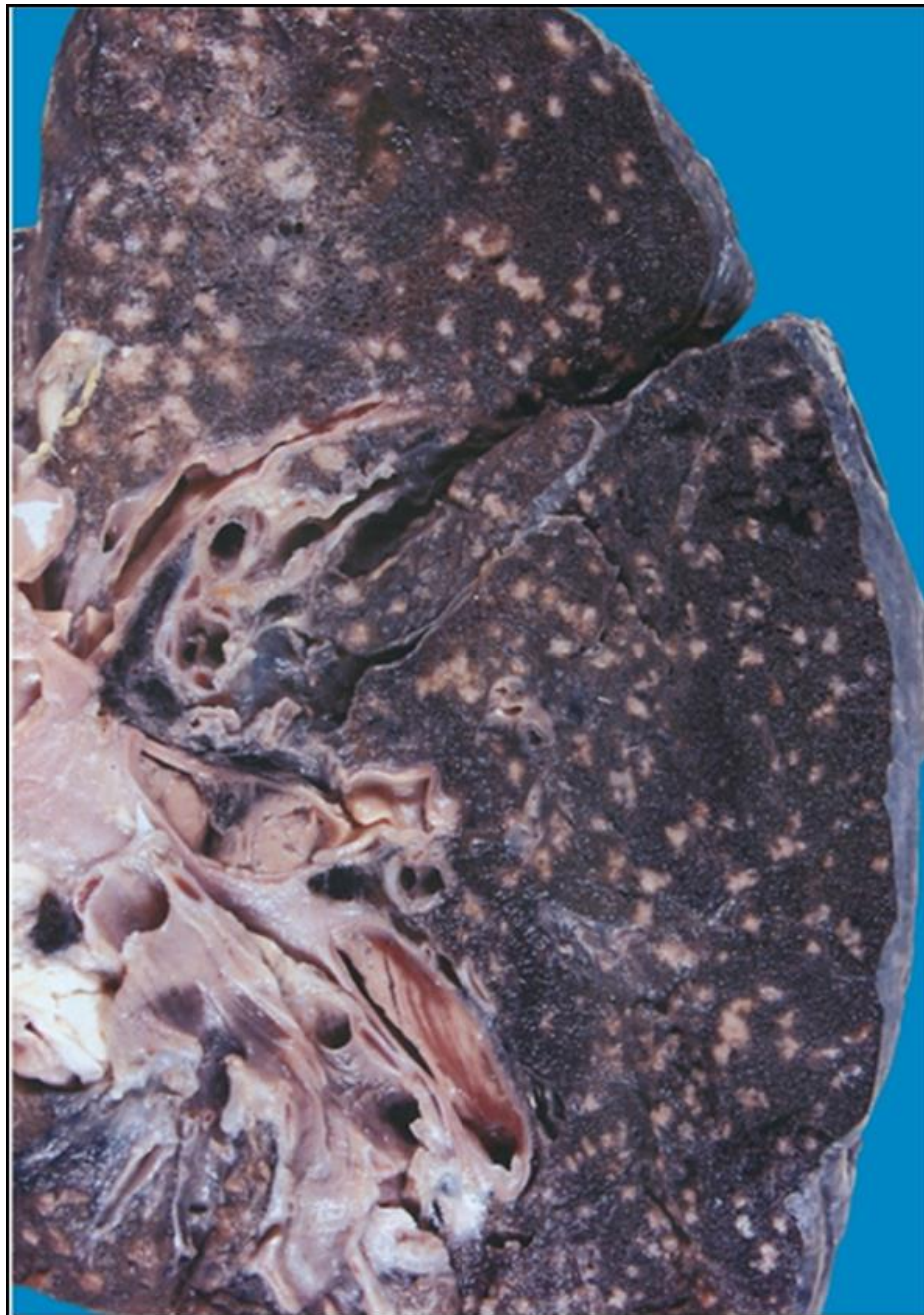

Miliary pulmonary tuberculosis



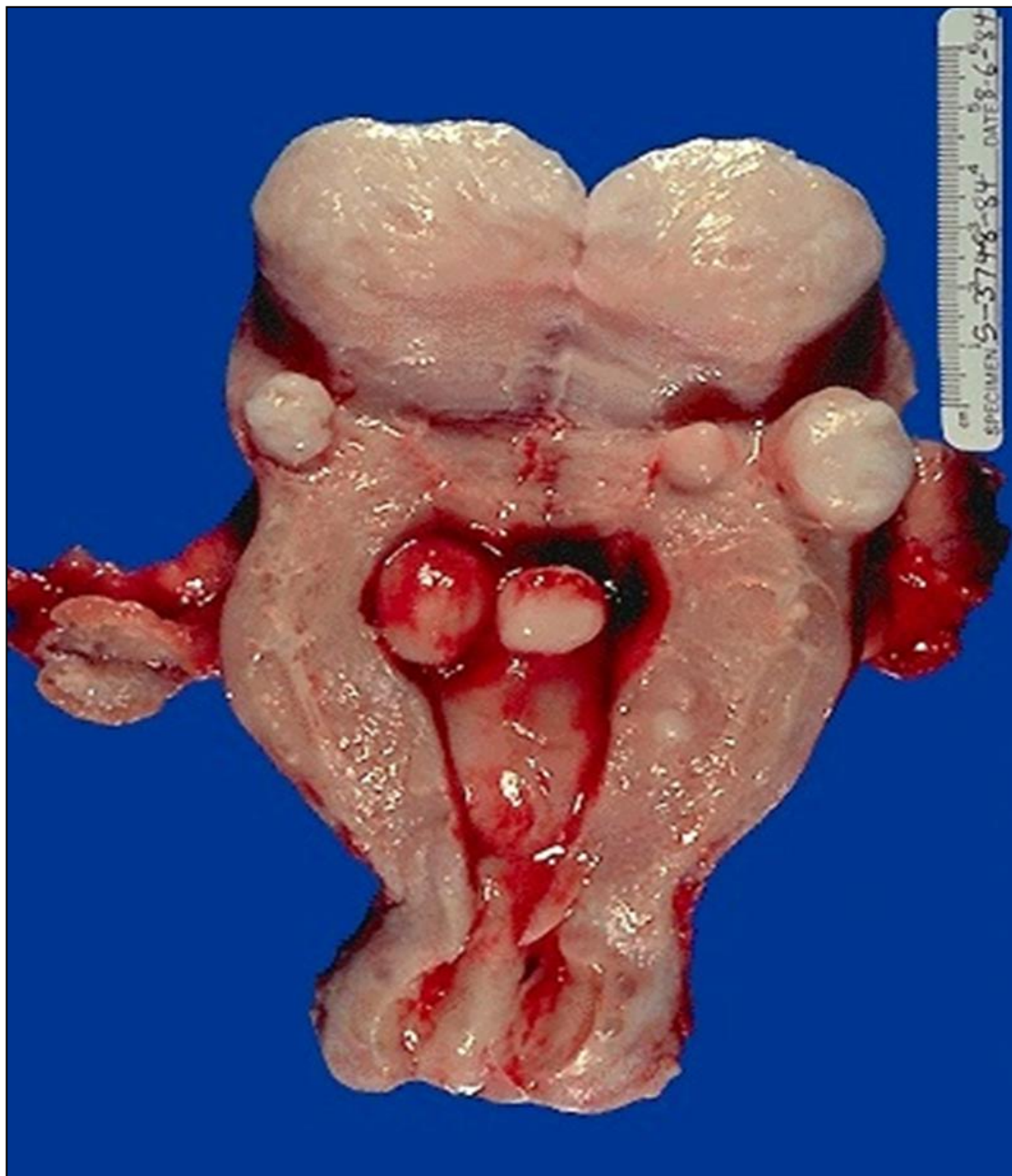

Leiomyoma of the uterine body



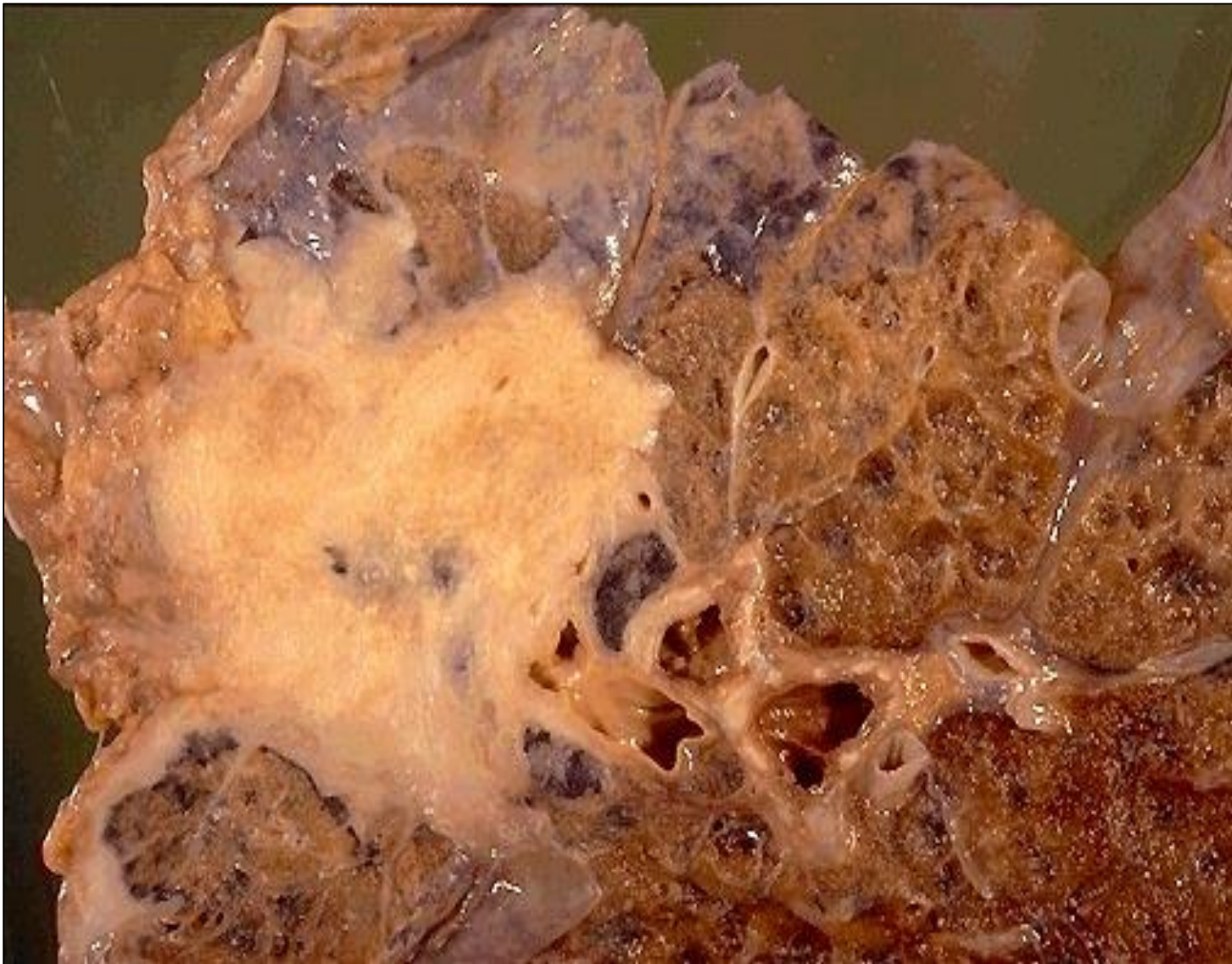

Lung carcinoma



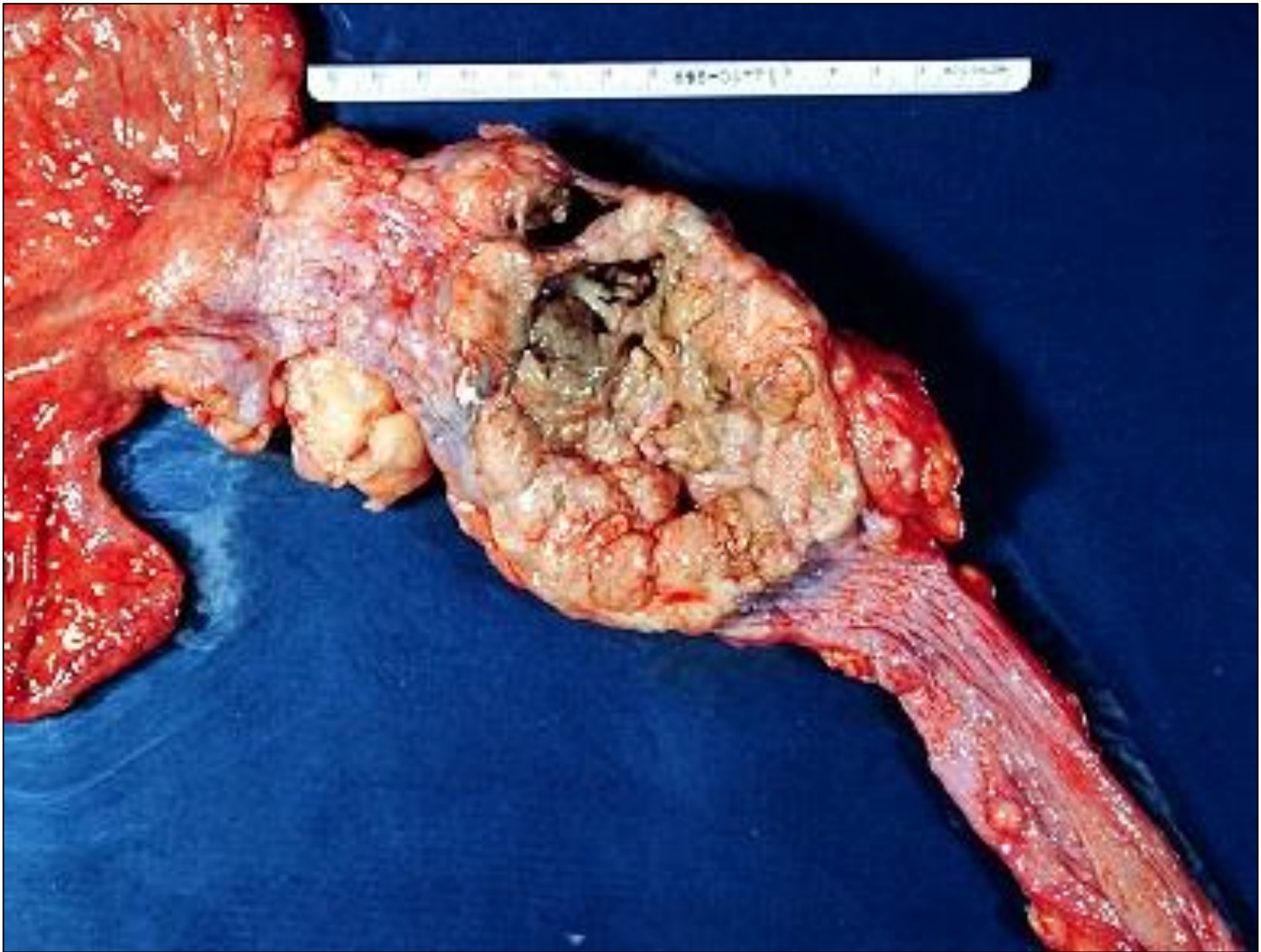

Esophageal carcinoma



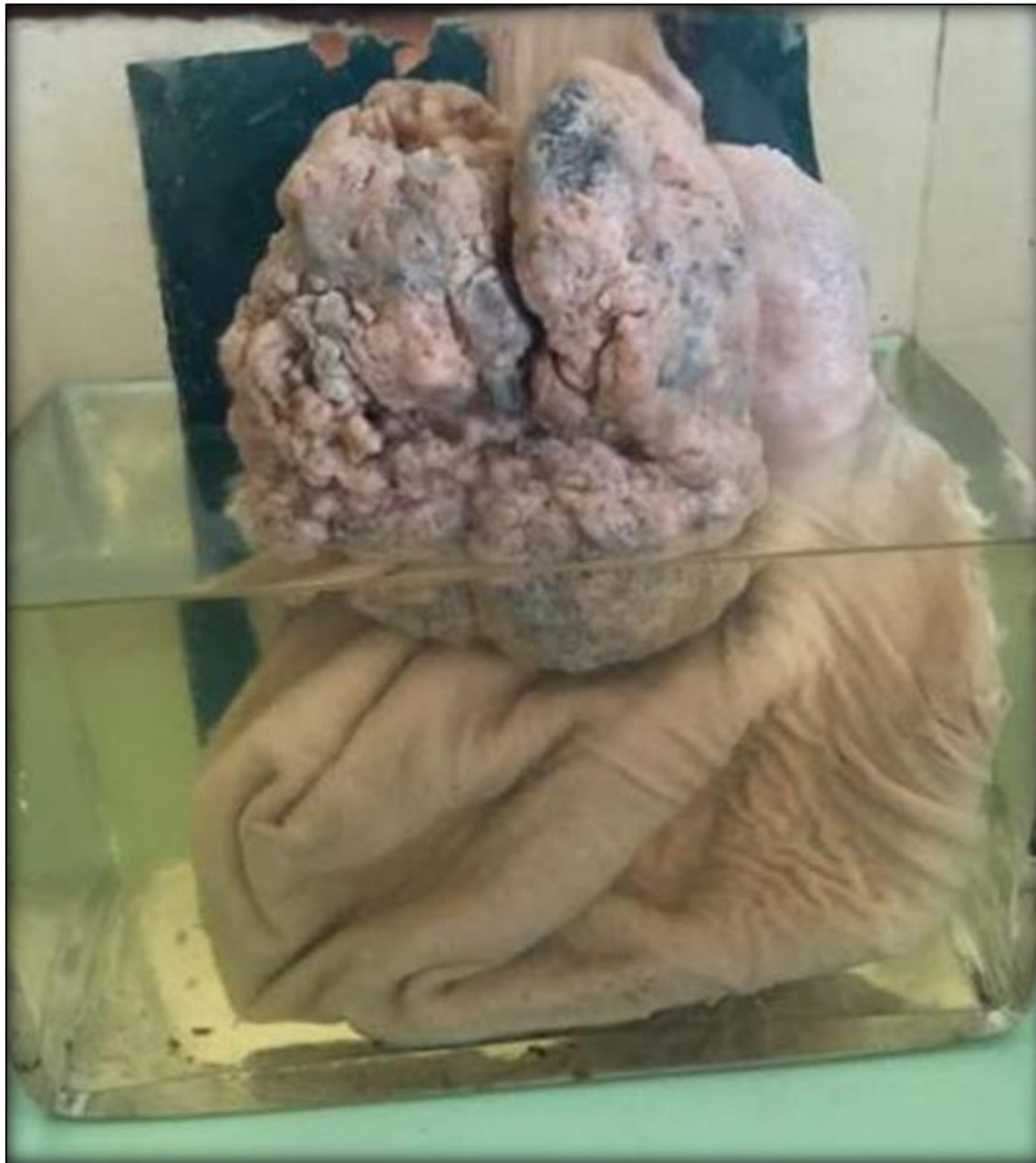

Fungal gastric carcinoma



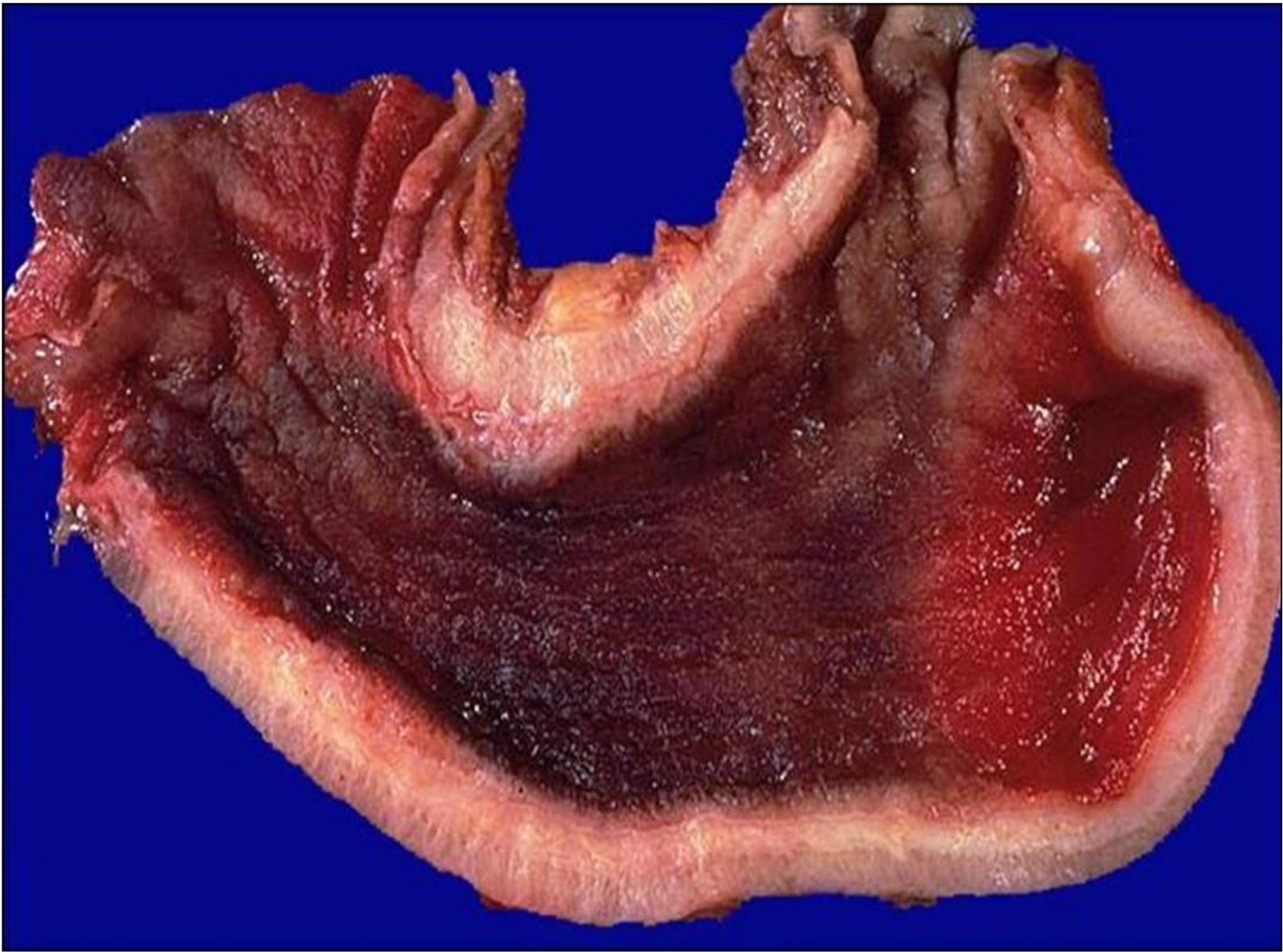

Diffuse gastric carcinoma (linitis plastica)



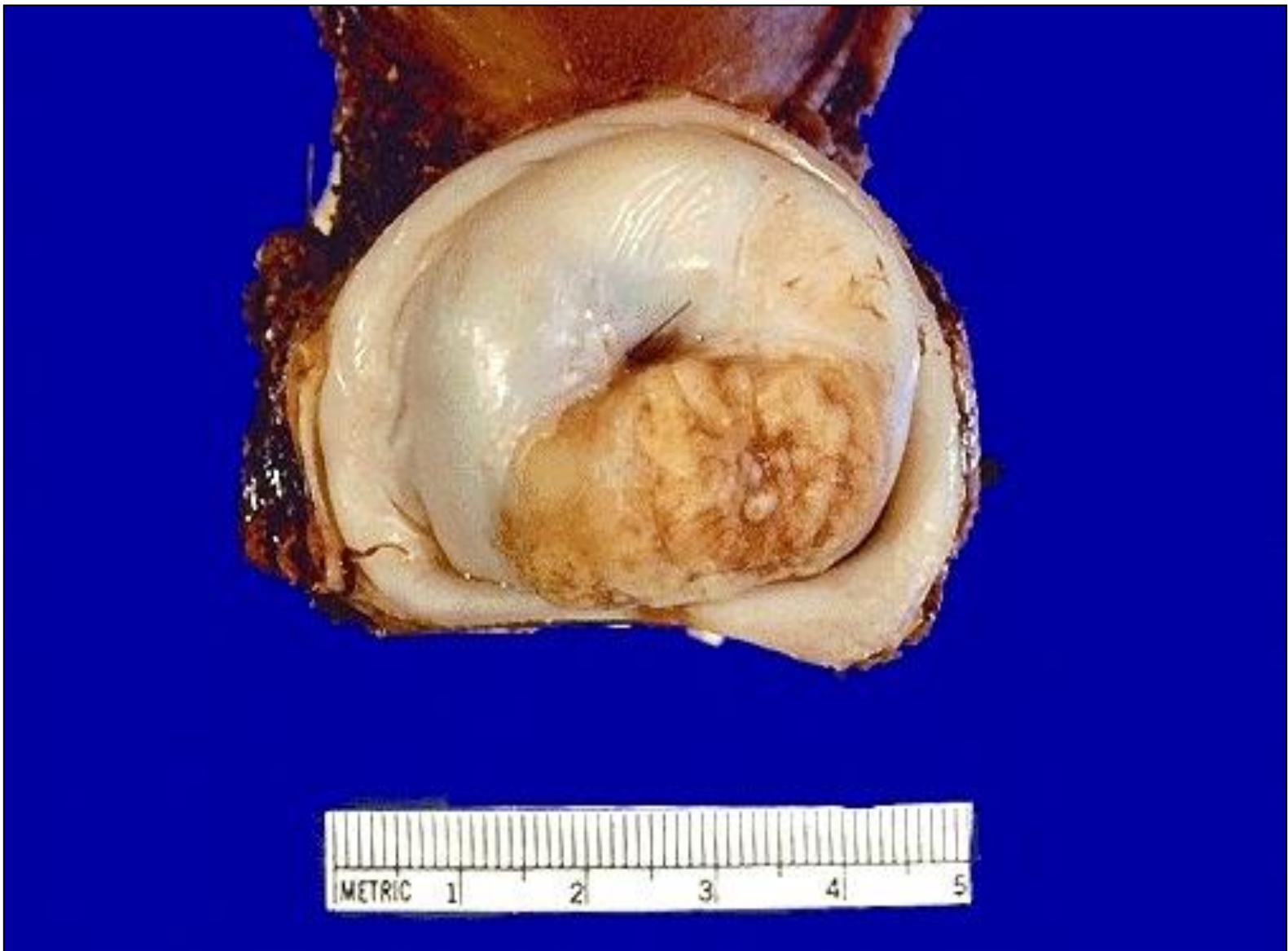

Cervical carcinoma



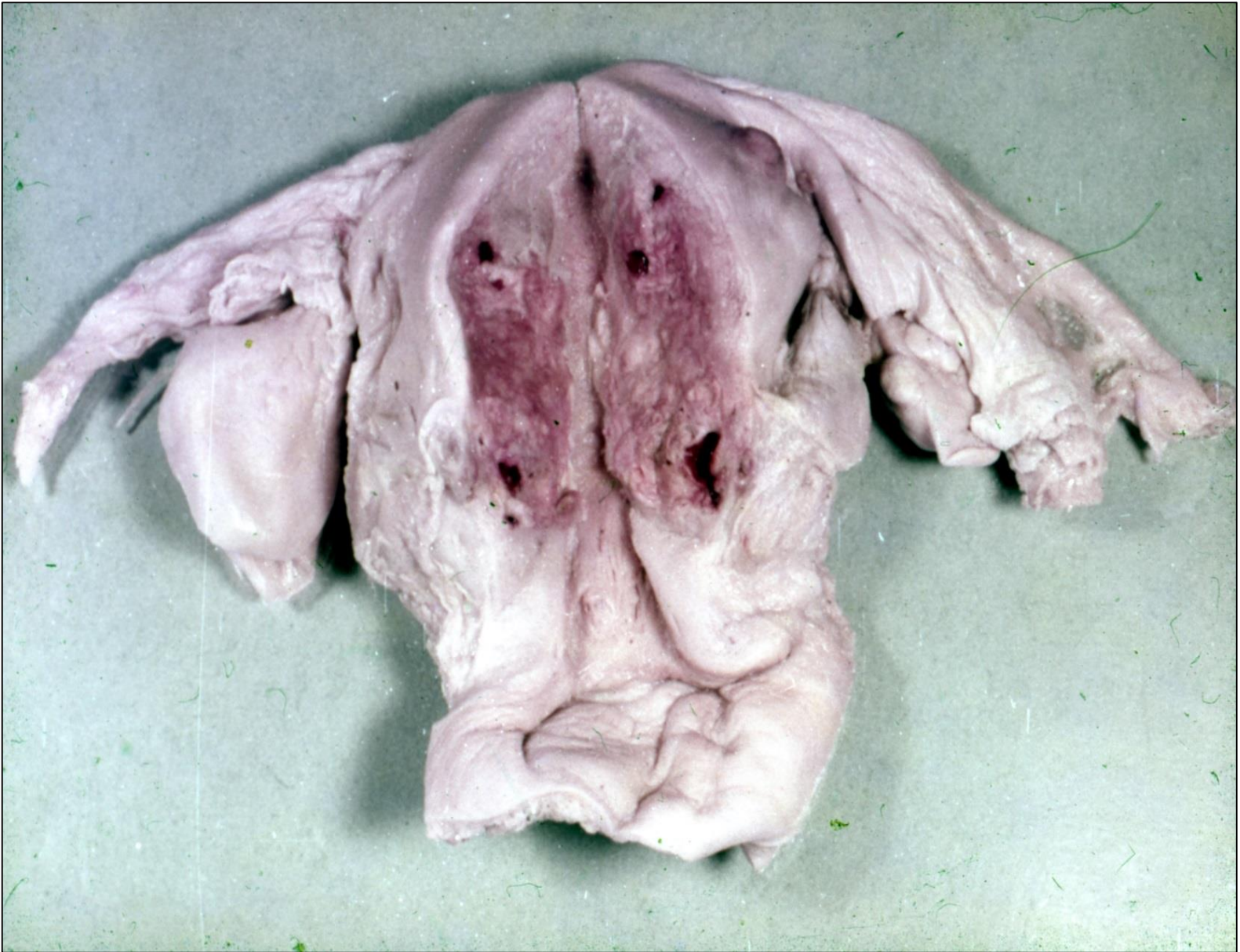

Uterine carcinoma



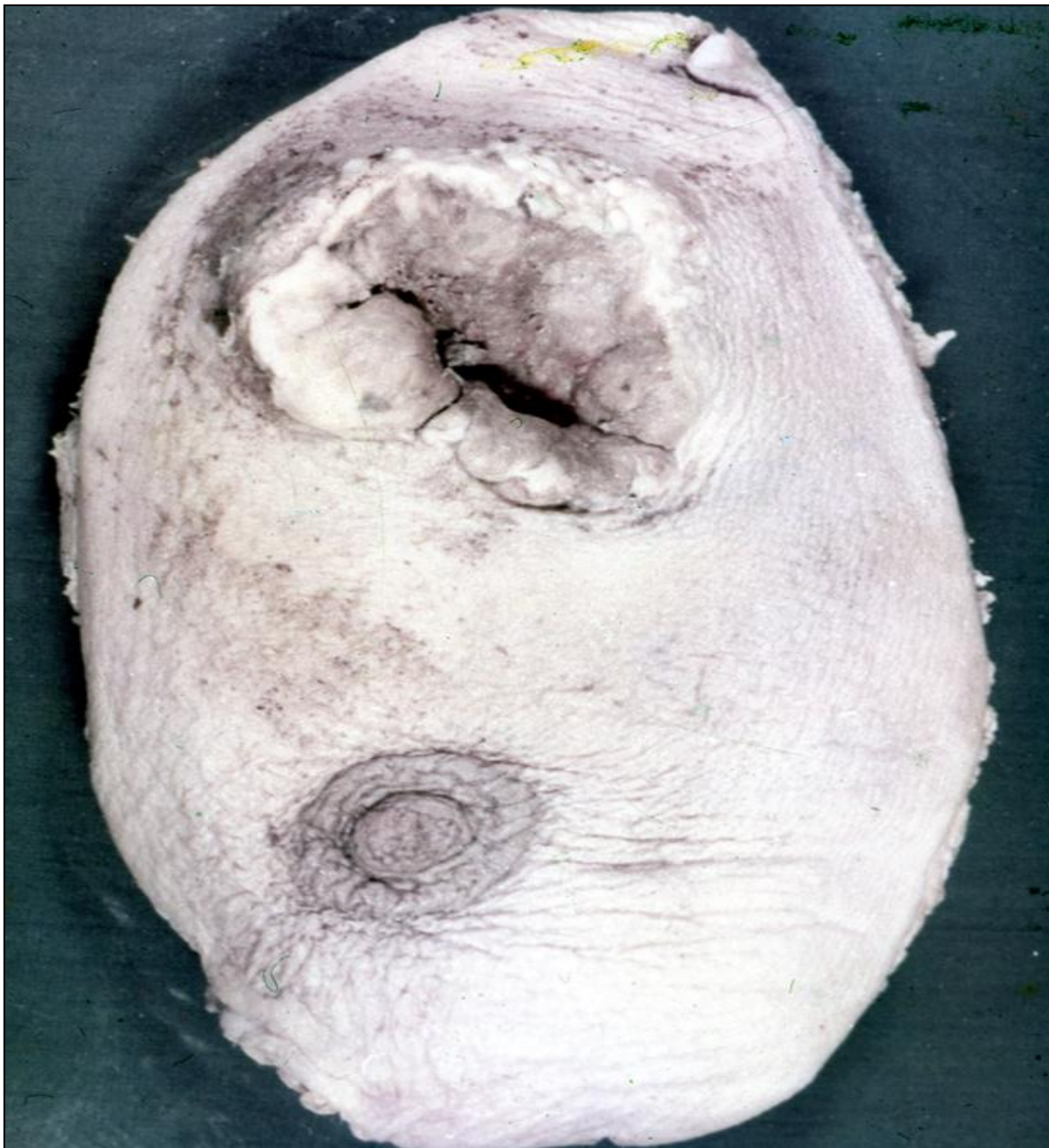

Breast carcinoma



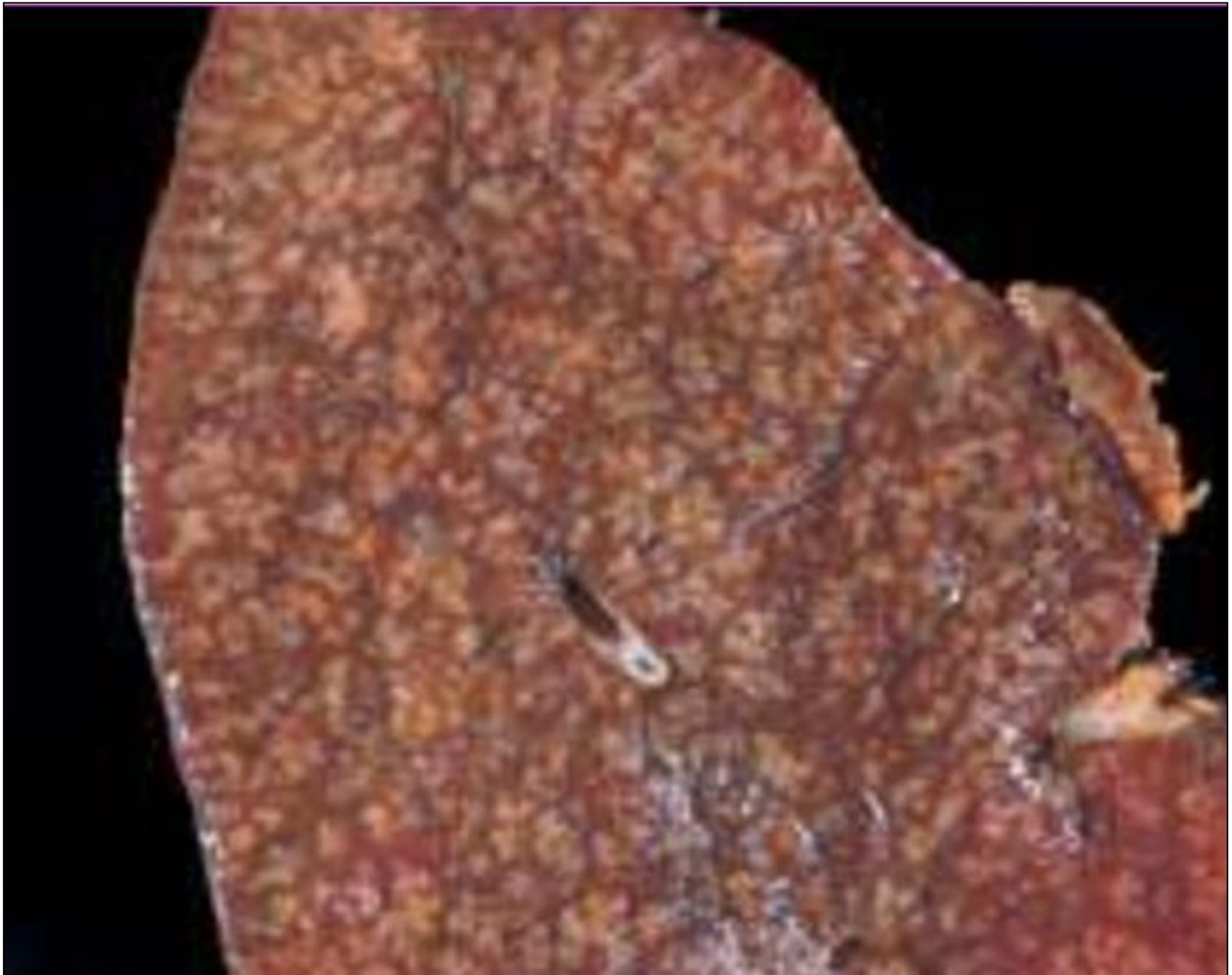

"Porphyry" spleen



Carcinoma metastases to the liver



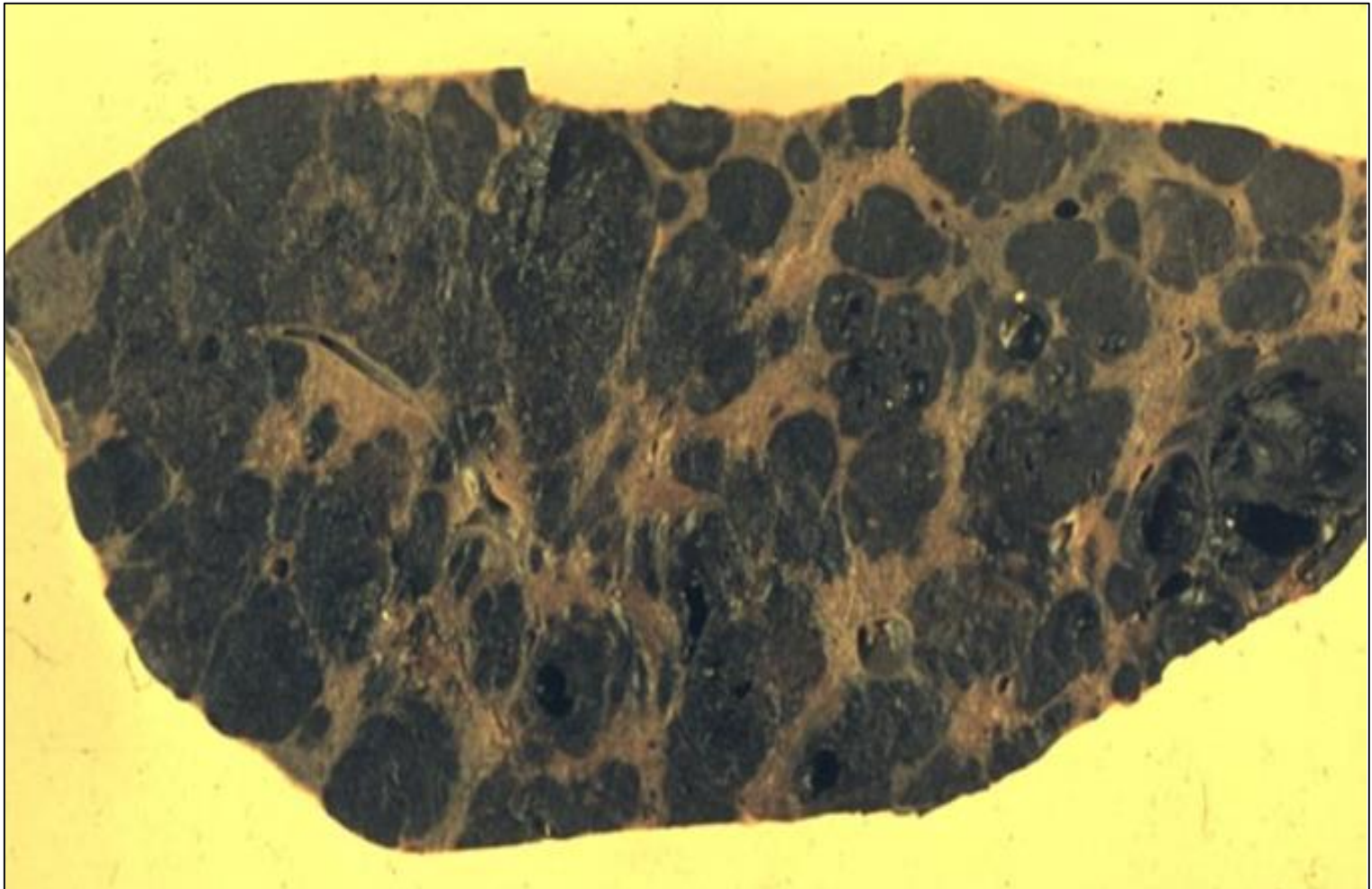

Melanoma metastases to the liver